



Title	Hilar cholangiocarcinoma with intratumoral calcification : A case report
Author(s)	Inoko, Kazuho; Tsuchikawa, Takahiro; Noji, Takehiro; Kurashima, Yo; Ebihara, Yuma; Tamoto, Eiji; Nakamura, Toru; Murakami, Soichi; Okamura, Keisuke; Shichinohe, Toshiaki; Hirano, Satoshi
Citation	World journal of gastroenterology, 21(38), 10926-10930 https://doi.org/10.3748/wjg.v21.i38.10926
Issue Date	2015-10-15
Doc URL	http://hdl.handle.net/2115/60292
Rights(URL)	http://creativecommons.org/licenses/by-nc/4.0/
Type	article
File Information	WJG-21-10926.pdf



[Instructions for use](#)

Hilar cholangiocarcinoma with intratumoral calcification: A case report

Kazuho Inoko, Takahiro Tsuchikawa, Takehiro Noji, Yo Kurashima, Yuma Ebihara, Eiji Tamoto, Toru Nakamura, Soichi Murakami, Keisuke Okamura, Toshiaki Shichinohe, Satoshi Hirano

Kazuho Inoko, Takahiro Tsuchikawa, Takehiro Noji, Yo Kurashima, Yuma Ebihara, Eiji Tamoto, Toru Nakamura, Soichi Murakami, Keisuke Okamura, Toshiaki Shichinohe, Satoshi Hirano, Department of Gastroenterological Surgery II, Hokkaido University Graduate School of Medicine, Sapporo, Hokkaido 060-8648, Japan

Author contributions: Inoko K and Tsuchikawa T wrote the manuscript; Shichinohe T and Hirano S revised the manuscript; Okamura K, Nakamura T and Tamoto E performed the surgery; Murakami S, Ebihara Y, Kurashima Y and Noji T acquired the data.

Informed consent statement: The patient gave written informed consent before treatment.

Conflict-of-interest statement: The authors have no conflicts of interest relevant to this article.

Open-Access: This article is an open-access article which was selected by an in-house editor and fully peer-reviewed by external reviewers. It is distributed in accordance with the Creative Commons Attribution Non Commercial (CC BY-NC 4.0) license, which permits others to distribute, remix, adapt, build upon this work non-commercially, and license their derivative works on different terms, provided the original work is properly cited and the use is non-commercial. See: <http://creativecommons.org/licenses/by-nc/4.0/>

Correspondence to: Kazuho Inoko, MD, Department of Gastroenterological Surgery II, Hokkaido University Graduate School of Medicine, North-15, West-7, Kita-ku, Sapporo, Hokkaido 060-8648, Japan. k.inoko@icloud.com
Telephone: +81-11-7067714
Fax: +81-11-7067158

Received: March 26, 2015
Peer-review started: March 27, 2015
First decision: April 24, 2015
Revised: May 27, 2015
Accepted: August 31, 2015
Article in press: August 31, 2015
Published online: October 14, 2015

Abstract

This report describes a rare case of hilar cholangiocarcinoma with intratumoral calcification that mimicked hepatolithiasis. A 73-year-old man presented to a local hospital with a calcified lesion in the hepatic hilum. At first, hepatolithiasis was diagnosed, and he underwent endoscopic stone extraction *via* the trans-papillary route. This treatment strategy failed due to biliary stricture. He was referred to our hospital, and further examination suggested the existence of cholangiocarcinoma. He underwent left hepatectomy with caudate lobectomy and extrahepatic bile duct resection. Pathological examination revealed hilar cholangiocarcinoma with intratumoral calcification, while no stones were found. To the best of our knowledge, only one case of calcified hilar cholangiocarcinoma has been previously reported in the literature. Here, we report a rare case of calcified hilar cholangiocarcinoma and reveal its clinicopathologic features.

Key words: Cholangiocarcinoma; Klatskin tumor; Calcification; Lithiasis; Differentiation

© **The Author(s) 2015.** Published by Baishideng Publishing Group Inc. All rights reserved.

Core tip: Our report describes an extremely rare case of hilar cholangiocarcinoma with intratumoral calcification. Imaging findings of this case were confusingly similar to those of hepatolithiasis, and it was extremely difficult to make an accurate diagnosis using available radiological findings. We performed pathological examination and observed hilar cholangiocarcinoma with intratumoral calcification. We herein report a rare case of calcified hilar cholangiocarcinoma and reveal its clinicopathologic features.

Inoko K, Tsuchikawa T, Noji T, Kurashima Y, Ebihara Y, Tamoto

E, Nakamura T, Murakami S, Okamura K, Shichinohe T, Hirano S. Hilar cholangiocarcinoma with intratumoral calcification: A case report. *World J Gastroenterol* 2015; 21(38): 10926-10930 Available from: URL: <http://www.wjgnet.com/1007-9327/full/v21/i38/10926.htm> DOI: <http://dx.doi.org/10.3748/wjg.v21.i38.10926>

INTRODUCTION

Calcification in the hepatic hilum is commonly caused by hepatolithiasis, which is defined as the presence of bile stones in the bile ducts proximal to the confluence of the right and left hepatic ducts^[1]. The incidence of hepatolithiasis is as high as 18%-45% of patients with gallstone disease in East Asia^[1], and the disease has become more prevalent in Western countries due to an increase in migrants from endemic regions^[2,3]. By contrast, hilar cholangiocarcinoma with intratumoral calcification is an extremely rare cause of calcification in the hepatic hilum, with only one previously reported case in the English literature^[4].

Although imaging findings are quite similar, the differential diagnosis between hepatolithiasis and calcified Klatskin tumor is crucial because of their different prognoses. We present a rare case of calcified hilar cholangiocarcinoma mimicking hepatolithiasis.

CASE REPORT

A 73-year-old man was admitted to a local hospital for investigation of a calcified lesion in the hepatic hilum associated with a dilated left intrahepatic bile duct. He initially received a diagnosis of hepatolithiasis. Endoscopic stone extraction *via* the trans-papillary route was attempted but was unsuccessful due to stricture of the left hepatic duct. He was referred to our hospital for further examination.

On admission, a blood test revealed mild elevation of carbohydrate antigen 19-9 (46.3 U/mL), though no elevation of carcinoembryonic antigen. All other laboratory findings, including serum concentrations of total bilirubin, aspartate aminotransferase, alanine aminotransferase, alkaline phosphatase and γ -glutamyl transpeptidase, were within normal ranges. Hepatic ultrasonography showed a 33.5 mm \times 26.5 mm intraductal mass at the confluence of the right and left hepatic duct. In addition, a highly echogenic mass with posterior acoustic shadowing was observed, suggesting a calcified lesion (Figure 1). Enhanced multi-detector-row computed tomography (CT) revealed marked dilatation of the left intrahepatic bile ducts upstream from the calcification and enhancement of the bile duct wall distal to the calcification (Figure 2). Endoscopic retrograde cholangiography (ERC) showed significant biliary stricture and disruption at the left hepatic duct, but no defect area (Figure 3). Furthermore, biopsy of the left hepatic duct was suggestive of adenocarcinoma.

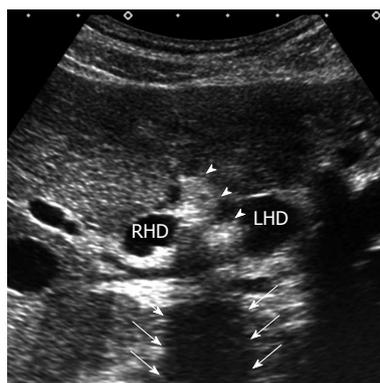

Figure 1 Finding of ultrasonography. Transverse ultrasonography shows a highly echogenic mass (arrow head) with posterior acoustic shadowing (arrow) at the confluence of the right and left hepatic duct. RHD: Right hepatic duct; LHD: Left hepatic duct.

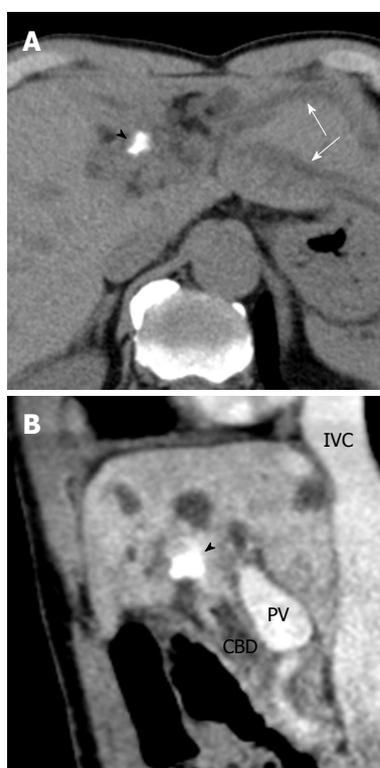

Figure 2 Findings of computed tomography. A: Plain transverse computed tomography (CT) reveals a high-density area at the liver hilum (arrow head) with dilated left intrahepatic bile ducts (arrows); B: Sagittal plane of enhanced CT shows the perihilar high-density area (arrow head). PV: Portal vein; IVC: Inferior vena cava; CBD: Common bile duct.

Based on these findings, we diagnosed hilar cholangiocarcinoma complicated by the hepatolithiasis and decided to perform left hepatectomy with caudate lobectomy and extrahepatic bile duct resection. The patient underwent the scheduled operation. The operative time was 625 min, and the total blood loss was 1165 mL. No blood transfusion was required.

On histopathological examination, the tumor was found to have spread from the hepatic hilum to the left hepatic duct. The tumor was mucus-secreting

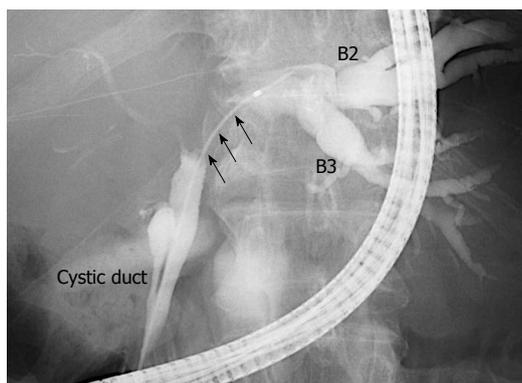

Figure 3 Finding of endoscopic retrograde cholangiography. Cholangiography via the trans-papillary route shows marked biliary stricture and disruption at the left hepatic duct (arrows), but no defect area.

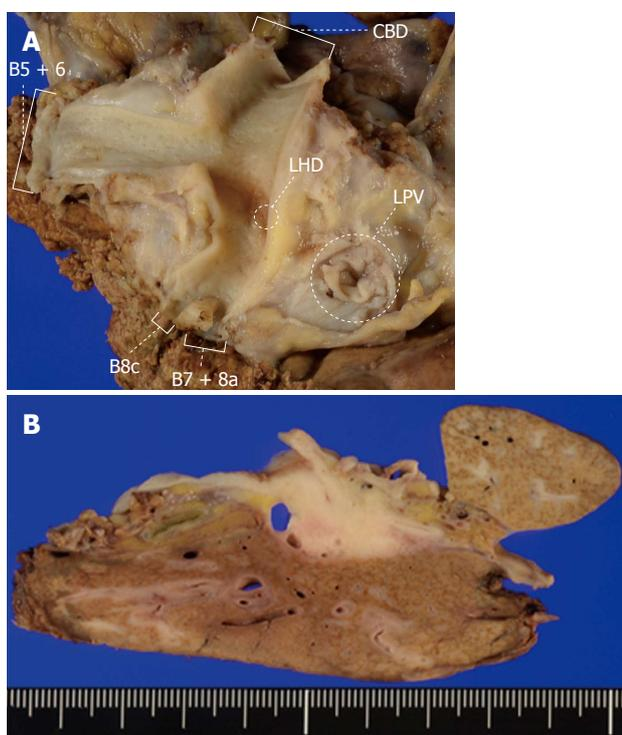

Figure 4 Macroscopic findings. A: Opened bile duct of the resected specimen. The left hepatic duct is highly obstructed; B: Gross appearance of the cut surface of the resected liver shows a gray-white tumor measuring 28 mm × 21 mm in the hepatic hilum to the left hepatic duct, while no stones are found in the hepatic hilum. CBD: Common bile duct; LHD: Left hepatic duct; LPV: Left portal vein.

and very hard, measuring 28 mm × 21 mm. It was a nodular-infiltrating type cholangiocarcinoma mainly existing in the perihilar bile duct with an abundance of fine calcification. No stones were found by the gross examination in the hilar lesion (Figure 4).

A regional lymph node in the hepatoduodenal ligament was invaded by tumor cells. Microscopically, this tumor was a gastric foveolar type adenocarcinoma and was rich in mucus. On the other hand, the majority of the calcified material was located within or replaced the tumor glands (Figure 5).

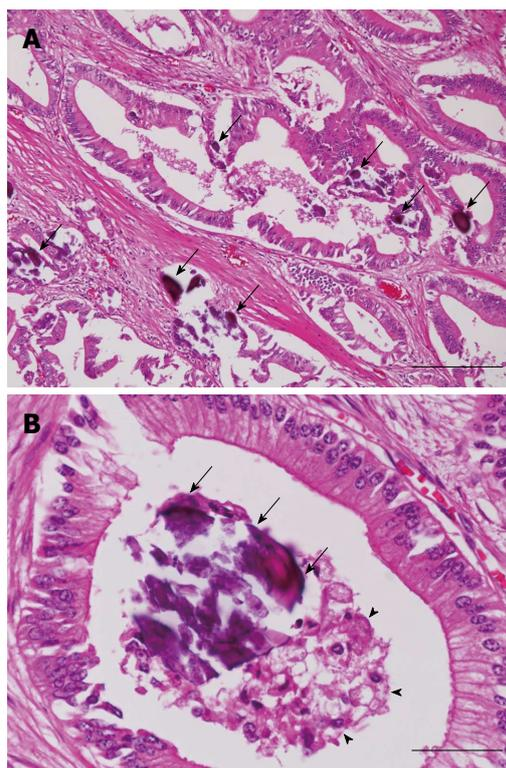

Figure 5 Histopathological findings (hematoxylin and eosin staining). A: Microscopic examination reveals a mucus-secreting, gastric foveolar type adenocarcinoma with numerous fine calcifications (arrows) (bar = 200 μm); B: The calcified material (arrows) is located in the mucus (arrow head) in the tumor glands (bar = 50 μm).

The postoperative course was uneventful, and the patient was discharged 21 d after surgery. At 7 mo after the surgery, the patient was well, without evidence of a recurrence of the disease.

DISCUSSION

This case report represents an unusual calcified hilar cholangiocarcinoma, which mimicked hepatolithiasis in clinical findings. To the best of our knowledge, there is only one article describing calcified Klatskin tumor in the literature^[4].

The typical cause of calcified lesion in the porta hepatis is a calculus; in patients with primary calcium bilirubinate hepatolithiasis, stones are frequently located in the large bile ducts, such as the main hepatic ducts^[5]. Histologically, in patients with hepatolithiasis, fibrotic changes in the bile duct walls and periductal hepatic parenchyma are often seen and lead to stricture formation^[6,7]. Furthermore, hepatolithiasis is closely associated with concomitant cholangiocarcinoma with an incidence of approximately 5%^[8], and this malignant lesion is also associated with biliary stricture^[3]. Thus, among patients with hepatolithiasis, a calcified lesion is often associated with a biliary stenosis lesion caused by periductal fibrosis or cholangiocarcinoma^[3].

In the present case, initial imaging findings showed

a perihilar calcified lesion associated with the dilated proximal bile duct and the stricture lesion distal to the calcification. These findings were confusingly similar to those of hepatolithiasis associated with biliary stricture, and it was extremely difficult to make an accurate diagnosis using available radiological findings. In the previously reported case, the radiologic findings of the calcified Klatskin tumor were also very similar to those of hepatolithiasis, which resulted in biliary obstruction and proximal ductal dilation^[4]. Because of these similarities in imaging findings, even more than the rarity of the disease, it can be difficult to make an accurate preoperative diagnosis of calcified hilar cholangiocarcinoma. ERC in this case, however, did not show a defective area, which is typically found in hepatolithiasis. In retrospect, this point might have suggested that the calcification in this case originated from diseases other than that of hepatolithiasis.

The pathogenesis of intratumoral calcification is mainly dystrophic calcification, which refers to the macroscopic deposition of calcium salts in injured tissues with normal serum levels of calcium^[9]. In the dystrophic process, deranged cells form seed crystals that become encrusted with the mineral deposits, and the acquisition of outer layers gradually creates its lamellated configurations^[10]. This type of calcification is most commonly observed in papillary thyroid carcinoma, meningioma, and papillary serous cyst adenocarcinoma of the ovary at the frequency of 40%-50%, 45%, and 33% of cases respectively^[10]. Additionally, mucus-producing adenocarcinoma contributes to the deposition of calcium by *via* the actions of mucin glycoproteins as an ion-exchange resin^[11]. Mucinous adenocarcinoma, which is a typical and frequently occurring histological type of colorectal cancer, can have fine or punctate calcification due to its mucinous component^[12,13]. In intrahepatic cholangiocarcinoma, it is usually thought that, in addition to necrotic areas of the tumor, calcification occurs as a secondary reaction to mucin secretions^[13,14]. In the present case, the intratumoral calcification was observed in the absence of a dysfunction in calcium metabolism, so it was thought that the calcification had formed in the dystrophic process. In addition, at the time of microscopic examination in this case, the tumor was noted to be a gastric foveolar type adenocarcinoma and was rich in mucus. Calcium deposition was seen in foveolar cells itself and the mucus in the glands. Therefore, the tumoral calcification in this case appears to reflect an accumulation of calcium secondary to dystrophy of tumor tissue and a mucus component produced by the tumor.

In conclusion, we presented an extremely rare case of hilar cholangiocarcinoma with intratumoral calcification. Radiological findings of this case were similar to those of hepatolithiasis. The pathogenic mechanism of this calcification was thought to be a dystrophic process that was associated with mucus.

COMMENTS

Case characteristics

A 73-year-old man presented with an asymptomatic calcified lesion in the hepatic hilum.

Clinical diagnosis

Upon physical examination, the patient had no clinical abnormality.

Differential diagnosis

Hepatolithiasis.

Laboratory diagnosis

A blood test revealed mild elevation of carbohydrate antigen (CA) 19-9 (46.3 U/mL), while metabolic panel and liver function test were within normal limits.

Imaging diagnosis

Ultrasonography/computed tomography revealed a highly echogenic mass or high-density area at the hepatic hilum with dilated left intrahepatic bile ducts.

Pathological diagnosis

Pathological examination revealed a nodular-infiltrating type cholangiocarcinoma mainly in the perihilar bile duct with abundance of fine calcification.

Treatment

The patient underwent left hepatectomy with caudate lobectomy and extrahepatic bile duct resection.

Related reports

Hilar cholangiocarcinoma with intratumoral calcification is an extremely rare cause of calcification in the hepatic hilum, with only one previous case report in the English literature.

Term explanation

Dystrophic calcification refers to the macroscopic deposition of calcium salts in injured tissues.

Experiences and lessons

This case report describes a rare case of calcified hilar cholangiocarcinoma and reveals its clinicopathologic features. Imaging findings of this case were confusingly similar to those of hepatolithiasis, and it was extremely difficult to make an accurate diagnosis based on available radiological findings.

Peer-review

This article highlights the clinical characteristics of calcified hilar cholangiocarcinoma and discusses the pathogenic mechanism of this calcification.

REFERENCES

- 1 **Pausawasdi A**, Watanapa P. Hepatolithiasis: epidemiology and classification. *Hepatogastroenterology* 1997; **44**: 314-316 [PMID: 9164496]
- 2 **Al-Sukhni W**, Gallinger S, Pratzler A, Wei A, Ho CS, Kortan P, Taylor BR, Grant DR, McGilvray I, Catral MS, Langer B, Greig PD. Recurrent pyogenic cholangitis with hepatolithiasis--the role of surgical therapy in North America. *J Gastrointest Surg* 2008; **12**: 496-503 [PMID: 17999121 DOI: 10.1007/s11605-007-0398-2]
- 3 **Park HS**, Lee JM, Kim SH, Jeong JY, Kim YJ, Lee KH, Choi SH, Han JK, Choi BI. CT Differentiation of cholangiocarcinoma from periductal fibrosis in patients with hepatolithiasis. *AJR Am J Roentgenol* 2006; **187**: 445-453 [PMID: 16861550 DOI: 10.2214/ajr.05.0247]
- 4 **Park HS**, Han JK, Lee HS, Lee KH, Kim SH, Kim KW, Kim YJ,

- Kim HC, Choi BI. Calcified Klatskin tumor mimicking intrahepatic stone: case report. *Abdom Imaging* 2005; **30**: 90-92 [PMID: 15647877 DOI: 10.1007/s00261-004-0232-1]
- 5 **Kondo S**, Nimura Y, Hayakawa N, Kamiya J, Nagino M, Miyachi M, Kanai M. A clinicopathologic study of primary cholesterol hepatolithiasis. *Hepatogastroenterology* 1995; **42**: 478-486 [PMID: 8751201]
- 6 **Nakanuma Y**, Terada T, Tanaka Y, Ohta G. Are hepatolithiasis and cholangiocarcinoma aetiologically related? A morphological study of 12 cases of hepatolithiasis associated with cholangiocarcinoma. *Virchows Arch A Pathol Anat Histopathol* 1985; **406**: 45-58 [PMID: 2986349]
- 7 **Chan FL**, Man SW, Leong LL, Fan ST. Evaluation of recurrent pyogenic cholangitis with CT: analysis of 50 patients. *Radiology* 1989; **170**: 165-169 [PMID: 2909092 DOI: 10.1148/radiology.170.1.2909092]
- 8 **Chen MF**, Jan YY, Wang CS, Hwang TL, Jeng LB, Chen SC, Chen TJ. A reappraisal of cholangiocarcinoma in patient with hepatolithiasis. *Cancer* 1993; **71**: 2461-2465 [PMID: 8384069]
- 9 **Strayer DS**, Rubin E. Cell adaptation, cell injury and cell death. In: Rubin R, Strayer DS, editors. *Rubin's pathology: clinicopathologic foundations of medicine*. 6th ed. Philadelphia: Lippincott Williams & Wilkins, 2011: 13
- 10 **Das DK**. Psammoma body: a product of dystrophic calcification or of a biologically active process that aims at limiting the growth and spread of tumor? *Diagn Cytopathol* 2009; **37**: 534-541 [PMID: 19373908 DOI: 10.1002/dc.21081]
- 11 **Batlan LE**. Calcification within the stomach wall in gastric malignancy; case report and review of literature. *Am J Roentgenol Radium Ther Nucl Med* 1954; **72**: 788-794 [PMID: 13207491]
- 12 **Ko EY**, Ha HK, Kim AY, Yoon KH, Yoo CS, Kim HC, Kim JC. CT differentiation of mucinous and nonmucinous colorectal carcinoma. *AJR Am J Roentgenol* 2007; **188**: 785-791 [PMID: 17312069 DOI: 10.2214/ajr.06.0476]
- 13 **Stoupis C**, Taylor HM, Paley MR, Buetow PC, Marre S, Baer HU, Vock P, Ros PR. The Rocky liver: radiologic-pathologic correlation of calcified hepatic masses. *Radiographics* 1998; **18**: 675-685; quiz 726 [PMID: 9599391 DOI: 10.1148/radiographics.18.3.9599391]
- 14 **Ros PR**, Buck JL, Goodman ZD, Ros AM, Olmsted WW. Intrahepatic cholangiocarcinoma: radiologic-pathologic correlation. *Radiology* 1988; **167**: 689-693 [PMID: 2834769 DOI: 10.1148/radiology.167.3.2834769]

P- Reviewer: Lee HC S- Editor: Yu J L- Editor: A
E- Editor: Ma S





Published by **Baishideng Publishing Group Inc**

8226 Regency Drive, Pleasanton, CA 94588, USA

Telephone: +1-925-223-8242

Fax: +1-925-223-8243

E-mail: bpgoffice@wjgnet.com

Help Desk: <http://www.wjgnet.com/esps/helpdesk.aspx>

<http://www.wjgnet.com>



ISSN 1007-9327



9 771007 932045