



HOKKAIDO UNIVERSITY

Title	Application of contrast-enhanced ultrasonography of the hepatic vein for the differentiation of canine diffuse liver disease
Author(s)	森下, 啓太郎
Degree Grantor	北海道大学
Degree Name	博士(獣医学)
Dissertation Number	乙第7026号
Issue Date	2017-06-30
DOI	https://doi.org/10.14943/doctoral.r7026
Doc URL	https://hdl.handle.net/2115/66528
Type	doctoral thesis
File Information	Keitaro_Morishita.pdf



Application of contrast-enhanced
ultrasonography of the hepatic vein for the
differentiation of canine diffuse liver disease

犬のびまん性肝疾患の鑑別における
肝静脈造影超音波検査の応用

Keitaro Morishita

GENERAL ABBREVIATIONS

ALP	Alkaline phosphatase
ALT	Alanine aminotransferase
AST	Aspartate aminotransferase
AUROC	Area under the receiver operating characteristic curve
CBC	Complete blood count
CEUS	Contrast-enhanced ultrasonography
CT	Computed tomography
cPSS	Congenital portosystemic shunt
CV	Coefficient of variation
CVC	Caudal vena cava
GGT	γ -glutamyltranspeptidase
HV	Hepatic vein
HVAT	Hepatic vein arrival time
IV	Intravenous
MAPSS	Multiple acquired portosystemic shunts

PHPV	Primary hypoplasia of the portal vein
PI	Peak intensity
PV	Portal vein
PVP	Portal vein pressure
ROC	Receiver operating characteristic
ROI	Region of interest
TBA	Total bile acid
TIC	Time-intensity curve
TTP	Time to peak
TTPP	Time to peak phase
WR	Washout ratio

TABLE OF CONTENTS

GENERAL INTRODUCTION.....	1
 CHAPTER 1	
 CONTRAST-ENHANCED ULTRASONOGRAPHY OF THE HEPATIC VEIN IN	
NORMAL DOGS.....	5
1. INTRODUCTION.....	6
2. MATERIALS AND METHODS.....	7
2.1 Animals.....	7
2.2 CEUS.....	7
2.3 Quantitative analysis.....	8
2.4 Statistical analysis.....	9
3. RESULTS.....	10
3.1 CEUS findings.....	10
3.2 Statistical analysis.....	10
4. DISCUSSION.....	15

5. SUMMARY.....	19
-----------------	----

CHAPTER 2

ASSESSMENT OF CONTRAST-ENHANCED ULTRASONOGRAPHY OF THE HEPATIC VEIN FOR DETECTION OF HEMODYNAMIC CHANGES ASSOCIATED WITH EXPERIMENTALLY INDUCED PORTAL HYPERTENSION IN DOGS.....	20
---	-----------

1. INTRODUCTION.....	21
2. MATERIALS AND METHODS.....	22
2.1 Animals.....	22
2.2 Establishment of portal hypertension.....	22
2.3 CEUS.....	24
2.4 Quantitative analysis.....	25
2.5 Statistical analysis.....	25
3. RESULTS.....	26
3.1 Establishment of portal hypertension.....	26
3.2 CEUS findings.....	27
3.3 Correlation between PVP and CEUS parameters.....	27
4. DISCUSSION.....	35

5. SUMMARY.....	39
-----------------	----

CHAPTER 3

WASHOUT RATIO IN THE HEPATIC VEIN MEASURED BY CONTRAST- ENHANCED ULTRASONOGRAPHY TO DISTINGUISH BETWEEN INFLAMMATORY AND NONINFLAMMATORY HEPATIC DISORDERS IN DOGS.....	40
1. INTRODUCTION.....	41
2. MATERIALS AND METHODS.....	42
2.1 Animals.....	42
2.2 CEUS.....	43
2.3 Quantitative analysis.....	43
2.4 Statistical analysis.....	44
3. RESULTS.....	45
3.1 Study dogs.....	45
3.2 Differences in clinical parameters among groups.....	45
3.3 Differences in CEUS parameters among groups.....	47
3.4 ROC analysis.....	47

4. DISCUSSION.....	54
5. SUMMARY.....	59
GENERAL CONCLUSION.....	60
JAPANESE SUMMARY	63
REFFERENCES.....	67
ACKNOWLEDGEMENTS.....	75

GENERAL INTRODUCTION

In dogs, chronic liver disease is more common than acute disease, and chronic parenchymal disease such as chronic hepatitis is much more common than in cats; it almost invariably leads to progressive fibrosis and cirrhosis.¹ The cause of chronic hepatitis in dogs is usually unknown, with a few notable exceptions, and treatment focuses on attempting to slow progression of the disease.¹ Dogs with chronic hepatitis usually have no clinical signs until late in the disease process, when more than 75% of liver function has been lost.¹ By this stage, there is already extensive destruction of liver mass and treatment will be less effective than it would have been earlier in the disease. Therefore, early detection of canine chronic hepatitis is essential to improve the long-term prognosis.

Most dogs with chronic hepatitis show consistently high blood hepatic enzyme levels, but this can also be found in other primary and secondary hepatopathies. For example, 79.3% of dogs with pancreatitis show elevated liver enzyme levels.² Since the liver disease cannot be fully assessed from blood tests alone, diagnostic imaging, especially ultrasonography, plays a major role in the differential diagnosis.

Conventional B-mode ultrasonography is useful for assessing the hepatic architecture and detecting focal hepatic abnormalities, such as hepatic tumors. Moreover, contrast-enhanced ultrasonography (CEUS) can visualize the microcirculation of tissue but not conventional color Doppler imaging. Sonazoid[®], a second-generation contrast agent that consists of perflubutane microbubbles encapsulated by a lipid shell, is highly stable *in vivo*.³ In addition to the facilitation of vascular imaging, this agent is phagocytized by Kupffer cells,^{4,5} allowing for long-lasting

parenchymal contrast enhancement of the liver.⁶ Parenchymal imaging has facilitated detection of certain liver tumors as hypoechoic defects because hepatic malignancies generally do not involve Kupffer cells,⁷ and CEUS using Sonazoid[®] has been applied in dogs for the differentiation of hepatic malignant tumors and benign nodules.^{8,9} Together with the applications of CEUS in the diagnosis of focal liver lesions, diagnostic accuracy has been greatly developed in recent years. However, ultrasonography is less valuable for recognizing and differentiating diffuse liver disease.¹⁰ Therefore, a liver biopsy is almost always required for an accurate diagnosis and to evaluate the severity of hepatic fibrosis.

In human medicine, assessing the severity of hepatic fibrosis provides important information that predicts patient prognosis and supports clinical management.^{11,12} Although a liver biopsy remains the gold standard for evaluating the grade of hepatic fibrosis,¹³ its application is sometimes controversial because of the invasiveness in patients with impaired coagulation and the possibility of sampling error in a liver with heterogeneously distributed fibrosis.^{14,15} The long term clinical course of the patient may require a repeatedly available noninvasive method that can be used in clinical practice.

One of potential candidates is ultrasonic elasticity imaging, which measures the propagation velocity of shear waves.¹⁶ Since the velocity of tissue correlates with its elasticity, hepatic stiffness measurements have been widely investigated in human medicine. The other method is CEUS. It has been reported that microbubbles injected peripherally arrived in the hepatic vein (HV) much earlier in cirrhotic patients,¹⁷ and this transit time negatively correlated with the severity of liver fibrosis and the degree of portal hypertension.^{18–20} The liver receives a dual blood supply; approximately 70–80% from the portal vein (PV) and 20–30% from the hepatic artery.²¹ Hepatic histological changes such as fibrosis and cirrhosis, or increased portal pressure,

decrease the portal blood supply. Because this reduction in the total hepatic blood supply is compensated with increased arterial blood flow,^{21–24} these hemodynamic changes contribute to the early hepatic vein arrival time (HVAT). Some studies have measured additional parameters to improve the diagnostic accuracy, including the transit time between the hepatic artery and vein and the slope gradient of each hepatic artery, PV, and HV.^{17,25,26}

In veterinary medicine, CEUS is used mainly to characterize the vascularity of focal liver lesions,^{9,10} but CEUS also has been used on other organs such as the spleen,²⁷ pancreas,²⁸ and kidneys.²⁹ However, with regard to the assessment of hemodynamic changes associated with chronic hepatitis, the author is aware of only 2 reports in which CEUS using SonoVue[®] (the most widely used second-generation contrast agent in the world) was performed to evaluate the intensity of the hepatic parenchyma³⁰ and HV³¹ in dogs with experimentally induced liver fibrosis. The assessment of canine hepatic perfusion using Sonazoid[®] has never been reported in dogs. Therefore, fundamental data are lacking before CEUS can be used clinically.

With the above background, this study was performed in 3 stages to determine the feasibility of CEUS in the diagnosis of chronic hepatitis in dogs. In the first stage, we have characterized image enhancement of the normal canine HV using Sonazoid[®] and established quantitative parameters from a time-intensity curve (TIC) both in conscious and sedated dogs. The results from this stage established the reference for evaluating intrahepatic hemodynamic changes associated with canine chronic hepatic disease. In the second stage, we have investigated the feasibility for the use of CEUS to detect hemodynamic changes associated with portal hypertension in dogs with experimentally induced portal hypertension and to evaluate the correlation between CEUS parameters derived for the HV and portal pressure. The results from this stage revealed the change in CEUS parameters associated with the portal hypertension. In

the third stage, we have performed CEUS in dogs with various hepatic disorders, and investigated whether CEUS is a useful diagnostic aid to detect chronic hepatitis and cirrhosis in clinical settings.

CHAPTER 1

CONTRAST-ENHANCED ULTRASONOGRAPHY OF THE HEPATIC VEIN IN NORMAL DOGS

1. INTRODUCTION

CEUS using microbubbles as a contrast agent, which enables real-time noninvasive assessment of intrahepatic perfusion. Albrecht *et al.* first reported that microbubbles injected peripherally arrived at the HV much earlier in cirrhotic patients than in normal volunteers.¹⁷ Sugimoto *et al.* reported that the earlier arrival time in patients with cirrhosis was due to intrahepatic hemodynamic changes, such as arterialization of the liver and the development of intrahepatic shunts. The arrival time of the microbubbles to the PV and hepatic artery was not significantly different among control subjects, non-cirrhotic patients and cirrhotic patients.²⁵ Thus far, several studies have suggested that the severity of hepatic fibrosis in patients with chronic liver disease is strongly correlated with early HVAT assessed by CEUS.^{18,19}

In veterinary medicine, CEUS has been used mainly to characterize the vascularity of focal liver lesions, which can lead to another set of differential diagnoses. Sonazoid[®], a second-generation contrast agent, is suitable for parenchymal imaging, because it is phagocytized by Kupffer cells.^{5,6,32} However, the assessment of canine hepatic perfusion using Sonazoid[®] has never been reported in dogs.

Thus, the aim of chapter 1 was to characterize image enhancement of the normal canine HV using Sonazoid[®] and to establish quantitative parameters from a TIC both in conscious and sedated dogs. Additionally, the repeatability of this examination was also evaluated.

2. MATERIALS AND METHODS

2.1 Animals

Twelve adult beagle dogs, 1–10 years old and weighing 9.5–15.8 kg, were used in this study. Dogs were divided into a conscious group (n=6) and a sedated group (n=6). All dogs were healthy based on physical examination and normal Complete blood count (CBC) and serum biochemistry including alanine aminotransferase (ALT), aspartate aminotransferase (AST), alkaline phosphatase (ALP), γ -glutamyltranspeptidase (GGT), ammonia, and fasting and post-prandial total bile acid (TBA) levels. Prior to the CEUS study, B-mode ultrasonography was performed on all dogs, and no focal or diffuse hepatic abnormalities were noted. All procedures were approved by Hokkaido University Animal Care and Use Committee (No. 15-0090).

2.2 CEUS

2.2.1 Settings

An ultrasound scanner (Aplio XG, Toshiba Medical Systems, Tochigi, Japan) with a 5–11 MHz broadband linear probe (PLT-704 AT, Toshiba Medical Systems, Tochigi, Japan) suitable for pulse subtracting imaging was used for CEUS. Imaging was performed with a low mechanical index of 0.21 and a frame rate of 23 frames per second. The contrast imaging gain was set at 80 dB, and the focus was set at a depth of 4 cm.

2.2.2 Scanning

Scanning in the conscious group was performed with only manual restraint. Scanning in the sedated group was performed under anesthesia with intravenous (IV) administration of propofol (Propofol Mylan, Mylan Inc., Canonsburg, Pa, U.S.A.) at an induction dosage of 6 mg/kg and a maintenance rate of 0.4–0.6 mg/kg/min.³³ The dogs were positioned in left lateral recumbency, and the right HV was identified using an intercostal approach (Figure 1A). The right HV was imaged to maintain clear visualization of the confluence with the caudal vena cava as much as possible. Perfusion of the HV was evaluated after IV bolus injection of microbubble contrast agent (Sonazoid[®], Daiichi Sankyo, Tokyo, Japan). According to our previous report,³⁴ 0.01 ml/kg Sonazoid[®] was administered through a 21-gauge butterfly catheter attached to a 22-gauge IV catheter placed in the cephalic vein, flushed by 2 ml of heparinized saline. Immediately after bolus injection, continuous scanning of the right HV was performed for 2 minutes. The images were recorded in 40-seconds cine-loops to a hard disk for further off-line analysis. CEUS examinations were performed three times in each dog by using the same scanning plan, with a period of more than 48 hours between examinations.

2.3 Quantitative analysis

The quantitative analysis of the CEUS images was performed by using an off-line image analysis system (ImageJ, US National Institutes of Health, Bethesda, MD, U.S.A.). This system measures intensity using a gray-scale level ranging from 0 to 255 mean pixel value. One image per second for the first 60 seconds followed by 1 image at an interval of every 5 seconds until 120 seconds from the start of microbubble contrast agent infusion was analyzed. The region of interest (ROI) was drawn in the right HV within a 1.5-cm distance from the confluence with the caudal vena cava as large as possible without including adjacent structures (Figure 1B), and a TIC was generated for each injection. Four perfusion parameters were measured from each TIC

(Figure 2). The HVAT was the time from contrast agent injection to 20% of peak intensity (PI). Time to peak (TTP) was the time taken from 20% of PI to PI. Time to peak phase (TTPP) was the time taken from 20% to 90% of PI, which reflects the initial upslope of TIC better than TTP. Washout ratio (WR) was defined as the attenuation rate from PI to the intensity at the end of a CEUS study.

2.4 Statistical analysis

All data were expressed as the median and range. Statistical comparisons and calculations of coefficient of variation (CV) of each parameter were performed using computer software (JMP Pro, version 11, SAS Institute Inc, Cary, NC, U.S.A.). Normal distribution of the data was assessed using the Shapiro-Wilk test. When distribution approached normality, measured parameters from the conscious and sedated groups were compared using Student's t-test. Non-normally distributed data were compared using the Wilcoxon rank sum test. Values of $P < 0.05$ were accepted as significant.

3. RESULTS

3.1 CEUS findings

The examinations were successfully performed, and the TIC of the HV could be measured clearly in both groups. No adverse events were noted during or after injection of the microbubble contrast agent. After contrast agent administration, the microbubbles first reached the hepatic artery and then the PV. The HV was not enhanced during this period (Figure 1B). The microbubbles reached the HV after a delay of several seconds. The contrast effect of the HV developed more gradually than that of the PV; it took over 10 seconds to reach PI. During the PI phase, the HV was enhanced similar to the liver parenchyma (Figure 1C) and was followed by a gradual washout of the contrast agent with gradual loss of enhancement (Figure 1D). The intensity of the contrast agent in the HV dropped to almost 20% of PI at the end of the examination, while the contrast agent in the PV retained its intensity.

The TICs derived from the median pixel intensity in the HV were similar in the two groups, but PI was higher in the conscious group (Figure 3A and 3B).

3.2 Statistical analysis

The measured parameters and CVs for each parameter were summarized in Table 1. Not all parameters were significantly different between the two groups. CVs were <20% (range, 11.8–14.8%) for all parameters in the sedated group. On the other hand, CVs for HVAT, TTP and TTPP in the conscious group were >20% (range, 25.3–29.7%) and were higher than sedated group with the exception of WR (7.6%).

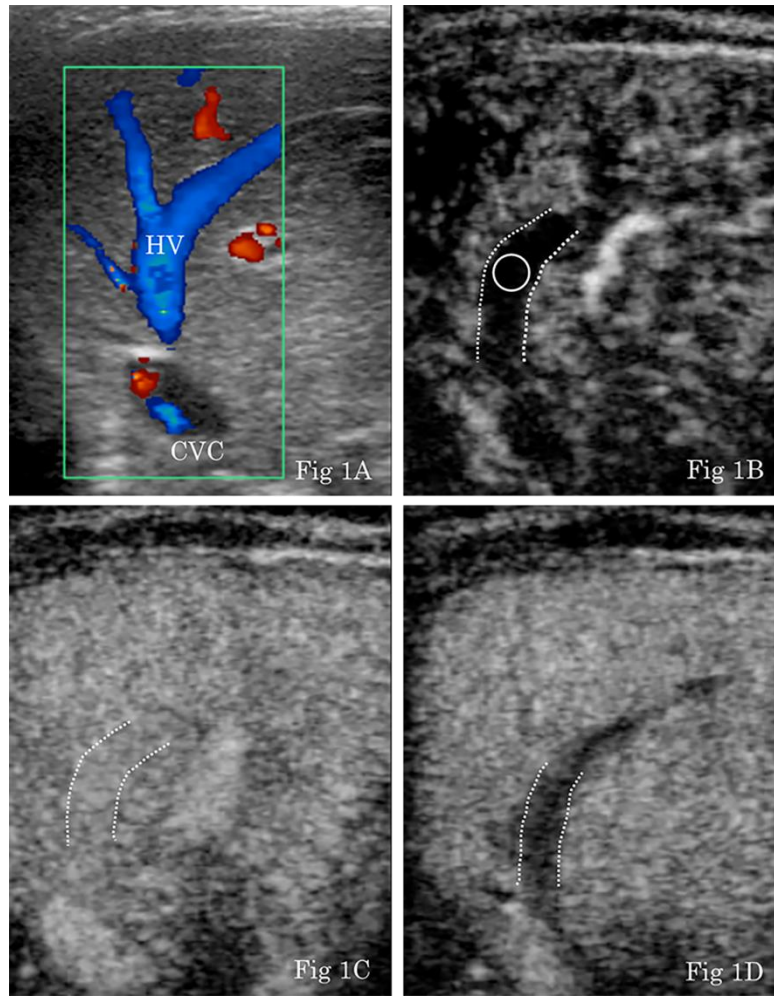

Figure 1. Color Doppler and CEUS images of the right hepatic vein (HV) obtained using a right intercostal approach. (A) The right HV displayed in blue with color Doppler flowed into the caudal vena cava (CVC). The operator visualized this transverse image before the CEUS study. (B) The HV (outlined by a dashed line) was not enhanced at 8 seconds, although surrounding liver parenchyma was slightly enhanced. ROI was manually placed in the HV (circle) to measure the tissue intensity. (C) HV reached its PI, which was similar in intensity to the liver parenchyma (shown here 23 seconds after bolus injection of contrast agent). (D) At the end of the examination (120 seconds), the contrast agent in the HV appeared washedout and hypoechoic compared to the liver parenchyma.

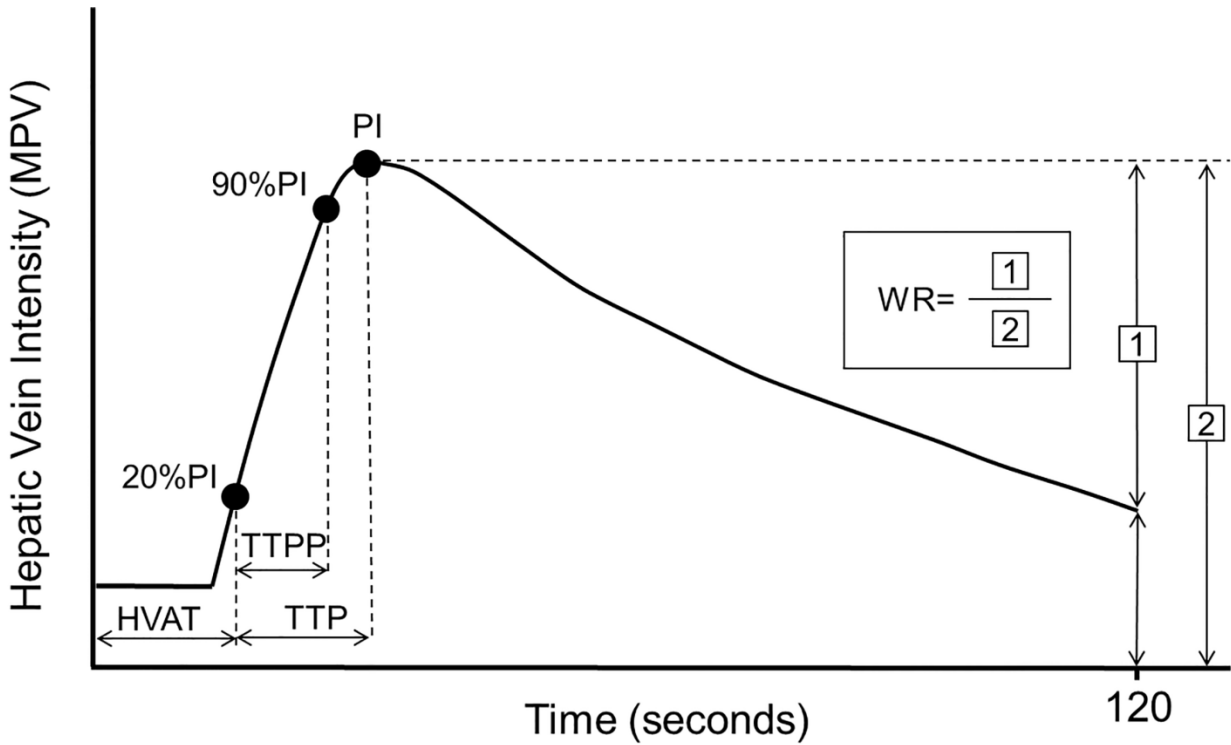

Figure 2. Schematic illustration of the time-intensity curve (TIC) and measured parameters. Hepatic vein arrival time (HVAT) was the time from contrast agent injection to 20% of peak intensity (PI, [2]). Time to peak (TTP) and time to peak phase (TTPP) were defined as the times to reach PI and 90% PI, respectively. Washout ratio (WR) was defined as (PI - the intensity at the end of the study; [1]) / [2]. WR reflects the attenuation rate from the PI to the intensity at the end of the study on the TIC. MPV, mean pixel value.

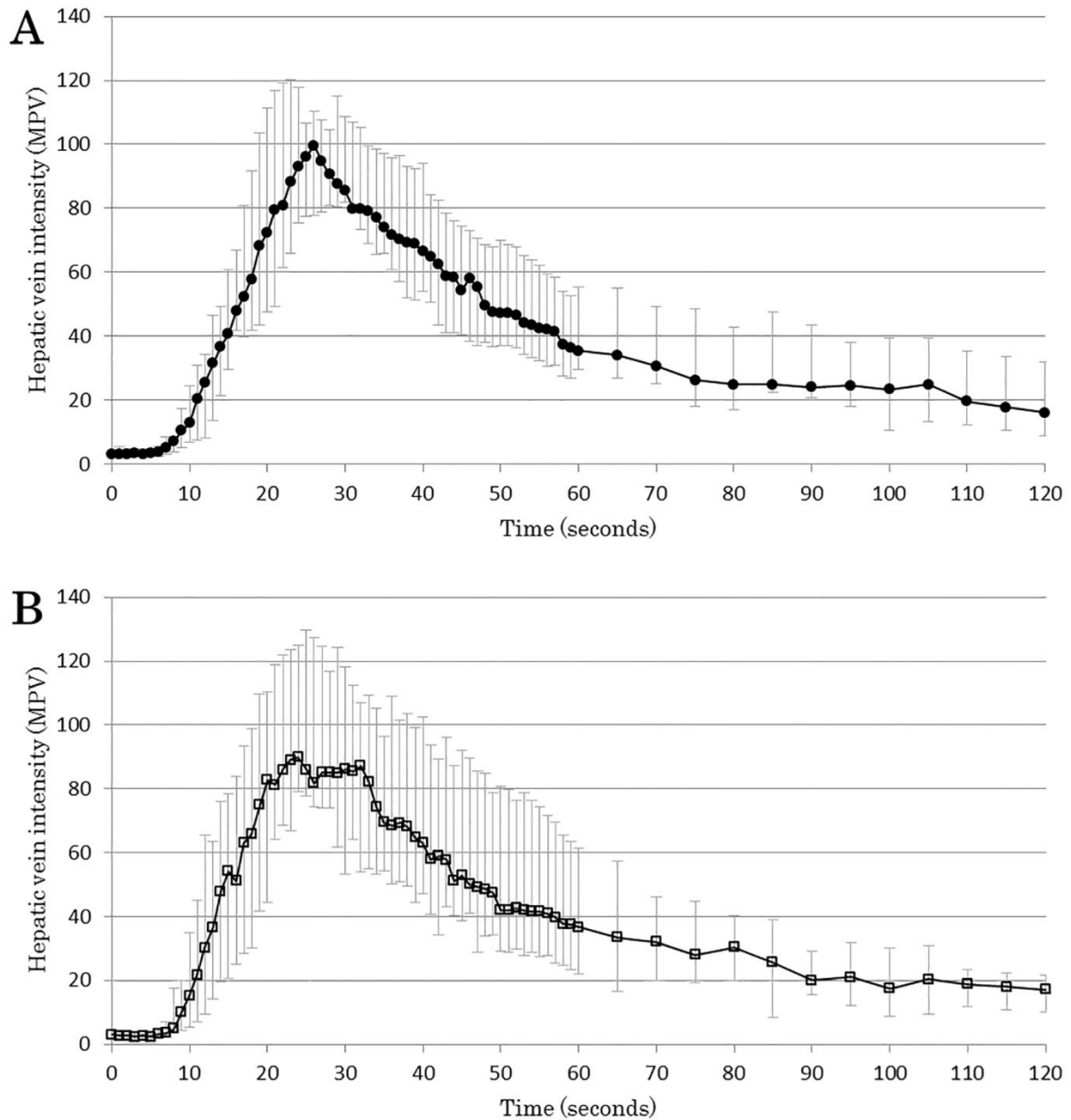

Figure 3. Time-intensity curve of the pixel intensity in the HV. (A) Conscious group (●, n=6). (B) Sedated group (□, n=6). Values reported are median and range. The line graphs in the two groups were nearly identical, but the peak intensity was higher in the conscious group. MPV, mean pixel value.

Table 1. Median values and CVs of the characteristic parameters of the time-intensity curve in six healthy dogs.

Parameters	Conscious group			Sedated group			<i>P</i> -value
	Median	range	CV (%)	Median	range	CV (%)	
HVAT (seconds)	13.5	(9–22)	25.3	12	(8–17)	11.8	0.242
TTP (seconds)	12.5	(6–24)	29.7	12.5	(9–17)	14.8	0.854
TTPP (seconds)	8	(6–13)	27.1	9	(7–13)	12.4	0.377
WR (%)	78.0	(60.7–91.7)	7.6	84.1	(63.0–94.4)	12.3	0.689

HVAT, hepatic vein arrival time; TTP, time to peak; TTPP, time to peak phase; WR, washout ratio; CV, coefficient of variation.

4. DISCUSSION

In this study, the CEUS findings of the HV in normal dogs were characterized, and the repeatability of this examination was evaluated. The right HV was chosen for analysis, because it can be imaged constantly while using an intercostal approach without compressing the upper abdomen which can affect the hepatic hemodynamics.

The contrast agent first arrived at the hepatic artery followed by the PV. There was a delay of several seconds between these two vessels, and the TIC of the HV rose gradually. This delayed and gradual enhancement of the HV was similar to that observed in the previous human study.^{17,20,25} Because the hepatic artery carries a small amount of microbubbles, the HV is enhanced only after the microbubbles reach the sinusoid from the PV (which has more blood flow than the hepatic artery). Since the Sonazoid[®] used in this study is phagocytosed by Kupffer cells when it passes through the sinusoid, it takes longer for the HV to reach the PI, due to the escape of microbubbles via phagocytosis. After the PI, there is a gradual washout of the contrast agent in the HV, while the contrast effect in the PV is still present at the end of the examination. The number of microbubbles that re-enter the sinusoid through the general circulation decreases as time goes on due to phagocytosis by Kupffer cells, which could contribute to the gradual loss of enhancement of the HV.

We established reference values both in conscious and sedated dogs, and also evaluated the repeatability of this examination. Although there was no statistically significant difference in each parameter between the two groups, median value of HVAT was slightly longer in the conscious group. Nyman *et al.* reported that the time to peak enhancement of the hepatic

parenchyma, calculated from the time of injection, was significantly shorter in dogs anesthetized with propofol, as compared to that in non-anesthetized dogs.³⁵ Propofol has been found to increase hepatic arterial blood flow despite having no effect on portal venous flow,³⁶ and the authors speculated that shortened time to peak enhancement was related to the effect of propofol on the vascular system. Although this was observed in the hepatic parenchyma, it is possible that using propofol also affected the HVAT results in the current study. However, statistical differences were not detected between the two groups, possibly because of the relatively low repeatability in the conscious group (CV; 25.3%). Obtaining stable images was slightly difficult in the conscious group compared with the sedated group, and this could have led to the low repeatability. In addition, changes in cardiac output and blood pressure related to the dog's excitement level may have affected the hepatic circulation.

Recent research demonstrated shortening of the HVAT with the development of liver fibrosis in a CCl₄-induced canine liver fibrosis model.³¹ However, the HVAT was much shorter in the current study compared with that of the baseline value (18.22 ± 0.82 sec) reported in the CCl₄-induced canine liver fibrosis model.³¹ The difference between our value and the previously reported value is speculated due to differences in contrast agent, the volume of saline flush and/or how rapidly it was administered, and the method used for quantitative analysis. Therefore, the reference values should be applied cautiously, and the methods used to obtain these values should be considered.

TTP and TTPP, which also showed low repeatability in conscious dogs, were not different between the two groups. Even if propofol increases arterial blood flow, the main blood supply associated with the initial upslope is presumably portal blood flow. In addition, because these parameters reflect only the intrahepatic circulation, they may be less vulnerable than the HVAT

to extra hepatic factors. Although these parameters are not as common as HVAT in human medicine, Sugimoto *et al.* reported that the HV rising rates in cirrhotic patients were significantly higher than those in the control group and in non-cirrhotic patients.²⁵ Therefore, the TTP and TTPP, as a reflection of the HV rising rates, could be useful to assess the arterialization of the HV in dogs.

In contrast to the HVAT, TTP and TTPP, WR showed favorable repeatability in both groups. WR can be measured with only two values (the PI and the intensity at the end of the examination), and this simple calculation could contribute to good repeatability. WR may also be less affected by systemic hemodynamic changes, because it is not a time-dependent parameter, which might have contributed to the lack of difference in this parameter between the two groups.

Quantitative assessment of portal pressure by using CEUS was performed in a CCl₄-induced canine liver fibrosis model.³⁰ In that study, the ROI was set on the hepatic parenchyma, and modified parameters based on the area under the curve of the TIC were generated. Compared with this previous report, the perfusion parameters utilized in the current study can be measured more simply. In addition, the ability of CEUS of the HV to detect intrahepatic shunt flow that directly bypassed the sinusoid may be superior to that of CEUS of the liver parenchyma. On the other hand, because a large ROI cannot be drawn on the HV, the repeatability of CEUS of the HV might be inferior to that of parenchyma-targeted CEUS analysis. This could be a major limitation of the current method, especially if adequate imaging of the HV cannot be maintained.

This study had several additional limitations. First, the number of animals used in this study was small. Second, the dogs enrolled in this research were all beagles, and therefore, the influence of body size on hepatic hemodynamics was not evaluated. The differences in body size

may affect the repeatability of each measured parameter, because ROI depends on the diameter of the HV, which is associated with the size of dogs. Finally, Sonazoid[®] was used in this study, because it is the only second-generation contrast agent available in Japan. However, other vascular-specific contrast agent might be better for assessing time-dependent parameters, because they would purely reflect hemodynamic changes related to liver disease.

In conclusion, this study characterized image enhancement of the normal canine HV using Sonazoid[®]. Established quantitative parameters will be used as a reference in chapter 3.

5. SUMMARY

In this chapter, we have characterized CEUS findings of the HV in normal dogs and assessed the repeatability of this method both in a conscious group and a sedated group. Four perfusion parameters were measured for quantitative analysis: HVAT, TTP, TTPP and WR. The contrast effect of the HV developed gradually; it took over 10 seconds to reach PI. After PI, it showed a gradual loss of enhancement. The intensity dropped to almost 20% of PI at the end of the examination. In regard to the perfusion parameters, there were no statistically significant differences between the 2 groups, but CVs for HVAT, TTP and TTPP in the conscious group were >20% and were higher than sedated group with the exception of WR.

CHAPTER 2

ASSESSMENT OF CONTRAST-ENHANCED ULTRASONOGRAPHY OF THE HEPATIC VEIN FOR DETECTION OF HEMODYNAMIC CHANGES ASSOCIATED WITH EXPERIMENTALLY INDUCED PORTAL HYPERTENSION IN DOGS

1. INTRODUCTION

Portal hypertension is a severe complication of chronic liver disease. Clinical consequences include development of multiple acquired portosystemic shunts (MAPSS), ascites, hepatic encephalopathy, or a combination of these, which cause substantial morbidity and fatalities.³⁷ Therefore, assessment of portal pressure before the onset of such late-stage clinical conditions provides valuable information to improve the prognosis. However, direct or indirect measurement of portal pressure is seldom performed in veterinary medicine because of its invasiveness. Therefore, an alternative noninvasive method is needed.

CEUS is a potential candidate for the assessment of portal hypertension. There are several intrahepatic and extrahepatic hemodynamic changes in patients with cirrhosis, such as arterialization of the liver, intrahepatic shunts, pulmonary arteriovenous shunts, and a hyperdynamic circulatory state.^{38–41} These hemodynamic changes contribute to the early HVAT measured by use of CEUS, and it was reported that HVAT is negatively correlated with portal pressure.^{17,20} Thus, CEUS has been evaluated as an alternative noninvasive method for assessing the severity of portal hypertension in humans. However, in veterinary medicine, there was only one report in which CEUS was used for the assessment of portal pressure in dogs with experimentally induced liver fibrosis.³⁰

Thus, the objectives of chapter 2 were to determine the feasibility for the use of CEUS to detect hemodynamic changes associated with portal hypertension in dogs with experimentally induced portal hypertension and to evaluate the correlation between CEUS parameters derived for the HV and portal pressure.

2. MATERIALS AND METHODS

2.1 Animals

Six adult Beagles (3 males and 3 females) that were part of a research colony owned by our laboratory were used in this prospective study. Age of dogs ranged from 1–3 years, and body weight ranged from 9.2–12.0 kg. All dogs were considered healthy on the basis of results of a baseline physical examination, CBC, and serum biochemical analysis that included ALT, AST, ALP, and GGT activities and total protein, albumin, total bilirubin, ammonia, and fasting and postprandial TBA concentrations. In addition, B-mode ultrasonography was performed on all dogs, and no focal or diffuse hepatic abnormalities were detected. All procedures were approved by the Hokkaido University Animal Care and Use Committee (No. 15-0090).

2.2 Establishment of portal hypertension

2.2.1 Surgical placement of an implantable port device

Food was withheld from each dog for 12 hours. Dogs then were premedicated by IV administration of midazolam (0.1 mg/kg; Dormicum Injection, Astellas Pharma Inc., Tokyo, Japan) and butorphanol tartrate (0.05 mg/kg; Vetorphale, Meiji Seika Pharma Co. Ltd., Tokyo, Japan). Anesthesia was induced with IV administration of propofol (Propofol Mylan, Mylan Inc., Canonsburg, Pa, U.S.A.) at an induction dosage of 6 mg/kg, and maintained with 1.5% isoflurane (Isoflu; DS Pharma Animal Health Co. Ltd., Osaka, Japan) in oxygen. A midline abdominal incision was made, and the right pancreatic lobe was identified. An implantable port device (MRI port, C. R. Bard, Inc., Murray Hill, NJ, U.S.A.) was surgically inserted in the PV,

and the catheter tip of the device was inserted into the main trunk of the PV via the pancreaticoduodenal vein. The port was affixed to the subcutaneous tissues of the right abdominal wall. After surgery, buprenorphine (0.01 mg/kg, intramuscularly, q 12 hours; Lepetan Injection, Otsuka Pharma Co. Ltd., Tokyo, Japan) was used as needed for analgesia, and cephalexin (20 mg/kg, per os, q 12 hours for 3 days; Sencephalin Capsules, Takeda Pharma Co, Ltd., Osaka, Japan) was administered to prevent secondary bacterial infection. A liver specimen was obtained during the catheterization procedure and used for histologic examination.

2.2.2 Microsphere injection

One week after the catheter was surgically placed, intraportal injections (as described elsewhere⁴²) were initiated. Dogs were anesthetized with IV administration of propofol (induction dose, 6 mg/kg; maintenance rate, 0.4 to 0.6 mg/kg/min³³) for each intraportal injection. Microspheres (Sephadex G-50 medium, GE Healthcare UK Ltd., Buckinghamshire, UK), 10 mg/kg, were administered at 5-day intervals to the first 2 dogs. However, portal hypertension was not adequately induced after 6 injections. Thereafter, the dose was increased to 15 mg/kg, which led to a gradual increase in portal pressure. The remaining 4 dogs were administered all injections of microspheres at a dose of 15 mg/kg. Injections of microspheres were continued until portal hypertension was successfully established. Establishment of portal hypertension was confirmed by formation of MAPSS as observed by use of B-mode ultrasonography and computed tomography (CT).

2.2.3 Measurement of portal pressure

The portal vein pressure (PVP) was determined by measuring intraport pressure with a disposable blood pressure monitoring kit (Disposable blood pressure monitoring kit, Nihon

Kohden Co., Tokyo, Japan) in accordance with the manufacturer's directions. Briefly, anesthetized dogs were placed in dorsal recumbency, and a 20-gauge coreless needle (Coreless needle, Nipro Co., Osaka, Japan) connected to the transducer was inserted into the port. Each PVP measurement was obtained immediately before every microsphere injection. The PVP obtained before the first microsphere injection was defined as a baseline value.

2.2.4 Computed tomography

CT was performed before the first microsphere injection (defined as a baseline value) and was repeated at 30-day intervals or after MAPSS formation was suspected during ultrasonographic evaluation. Anesthetized dogs were positioned in dorsal recumbency as described previously. For CT angiography, iodinated contrast medium (Omnipaque, Daiichi Sankyo, Tokyo, Japan) at a dose of 600 mg of I/kg was injected IV over a 30-second period, and the entire abdominal cavity was scanned with a 16-slice helical CT scanner (Aquilion 16, Toshiba Medical Systems, Tochigi, Japan).

2.2.5 Necropsy

After establishment of MAPSS was confirmed via CT, dogs were euthanized (anesthetized with IV administration of thiopental [20 mg/kg; Rabonal, Mitsubishi Tanabe Pharma Co, Osaka, Japan] and then administered an IV injection of potassium chloride [KCL Corrective Injection, Otsuka Pharma Co. Ltd., Tokyo, Japan]). Necropsy was performed to enable investigators to examine gross changes of intra-abdominal organs and to enable investigators to collect liver and lung specimens. Specimens were fixed in neutral-buffered 10% formalin, embedded in paraffin, stained with Hematoxylin & Eosin stain, and examined by use of light microscopy.

2.3 CEUS

2.3.1 Scanning and anesthetic protocols

CEUS was performed before the first microsphere injection (defined as a baseline value) and after MAPSS was confirmed via CT. Scanning was performed on dogs anesthetized by administration of propofol in the same manner as for microsphere injection. Anesthetized dogs were positioned in left lateral recumbency, and the right HV was identified by use of an intercostal approach. CEUS was performed as described in chapter 1. Perfusion of the HV was evaluated by scanning the HV for 2 minutes.

2.3.2 Settings

CEUS settings are as detailed in chapter 1.

2.4 Quantitative analysis

Quantitative analysis of CEUS images was performed as described in chapter 1.

2.5 Statistical analysis

Statistical analysis was performed with commercially available software (JMP Pro, version 11, SAS Institute Inc., Cary, NC, U.S.A.). Normal distribution of data was confirmed by use of the Shapiro-Wilk test. Body weight, blood biochemical variables, PVP, diameter of the left gonadal vein measured by CT, and 4 CEUS parameters were compared before and after induction of portal hypertension by use of a paired *t* test for parametric data and Wilcoxon rank sum test for nonparametric data. Significance was set at values of $P < 0.05$. For blood biochemical variables and CEUS parameters, simple regression analyses were performed to investigate correlations with PVP.

3. RESULTS

3.1 Establishment of portal hypertension

Dogs remained apparently healthy throughout the experimental period. Portal hypertension was induced successfully in all dogs. Median total dose of microspheres was 170 mg/kg (range, 105–285 mg/kg). Body weight at the time of portal hypertension was not significantly different from baseline values. Two dogs had bacterial infection in the subcutaneous tissues around the port device, which resolved after administration of a course of cephalexin.

Results for blood biochemical analyses were summarized in Table 2. ALT, ALP, and GGT activities and total bilirubin concentration increased significantly, compared with baseline values. Significant increases in both fasting and postprandial TBA concentrations were also detected, whereas there were no significant changes in ammonia concentrations.

The PVP after induction of portal hypertension could not be measured accurately in 2 dogs because of thrombi formation immediately cranial to the catheter tips. These dogs were excluded from the analysis of PVP after portal hypertension. Median baseline PVP was 6.5 mm Hg (range, 2–8 mm Hg [n = 6]), which increased significantly to 12.5 mm Hg (range, 9–15 mm Hg [n = 4]) after MAPSS formation.

Small amounts of ascitic fluid were detected ultrasonographically in all dogs. Imaging with CT revealed multiple small tortuous vessels located caudal to the left kidney. Anastomoses between the left colic vein and left gonadal vein were visible in 4 dogs. In addition to this collateral circulation, a left splenogonadal shunt was present in 2 dogs. Median diameter of the

left gonadal vein after induction of portal hypertension was 3.6 mm (range, 3.0–4.2 mm), which was significantly ($P = 0.01$) larger than the baseline value (1.9 mm; range, 1.5–2.0 mm).

Necropsy revealed multiple small tortuous collateral vessels in the left perirenal area in all dogs (Figure 4). These vessels were consistent with CT findings. Portal veins were markedly enlarged and tortuous. The liver had no apparent abnormalities with a smooth serosal surface. Small amounts of ascitic fluid were classified as transudates in all dogs. Histologic examination of the liver specimens revealed only slight atrophy and vacuolar degeneration of hepatocytes. The interlobular veins were dilated with microspheres. Proliferations of abundant epithelioid cells, macrophages, and multinucleated giant cells surrounding the microspheres were evident. Aggregation of macrophages was detected in the interlobular connective tissue, especially around the interlobular veins. Moreover, microspheres were also present in the pulmonary arteries; these microspheres were surrounded by a foreign body granuloma.

3.2 CEUS findings

The enhancement pattern of the HV changed after the induction of portal hypertension. Subjectively, the HV had a rapid increase in echogenicity, which was represented as a rapid increase in the TIC (Figure 5). Results for each parameter were summarized in Table 3. Among the 4 CEUS parameters, TTP and TTPP were significantly shorter after induction of portal hypertension, which corresponded with the visual observations.

3.3 Correlation between PVP and CEUS parameters

Results for 2 dogs were excluded from the analysis. Therefore, correlation between PVP and CEUS parameters were tested by use of 6 baseline values and 4 post-induction values. Simple regression analysis revealed a significant negative correlation between TTPP and PVP ($R^2 =$

0.548; $P = 0.014$; Figure 6). This correlation was weaker than that for both fasting and postprandial TBA concentrations and PVP (Table 4).

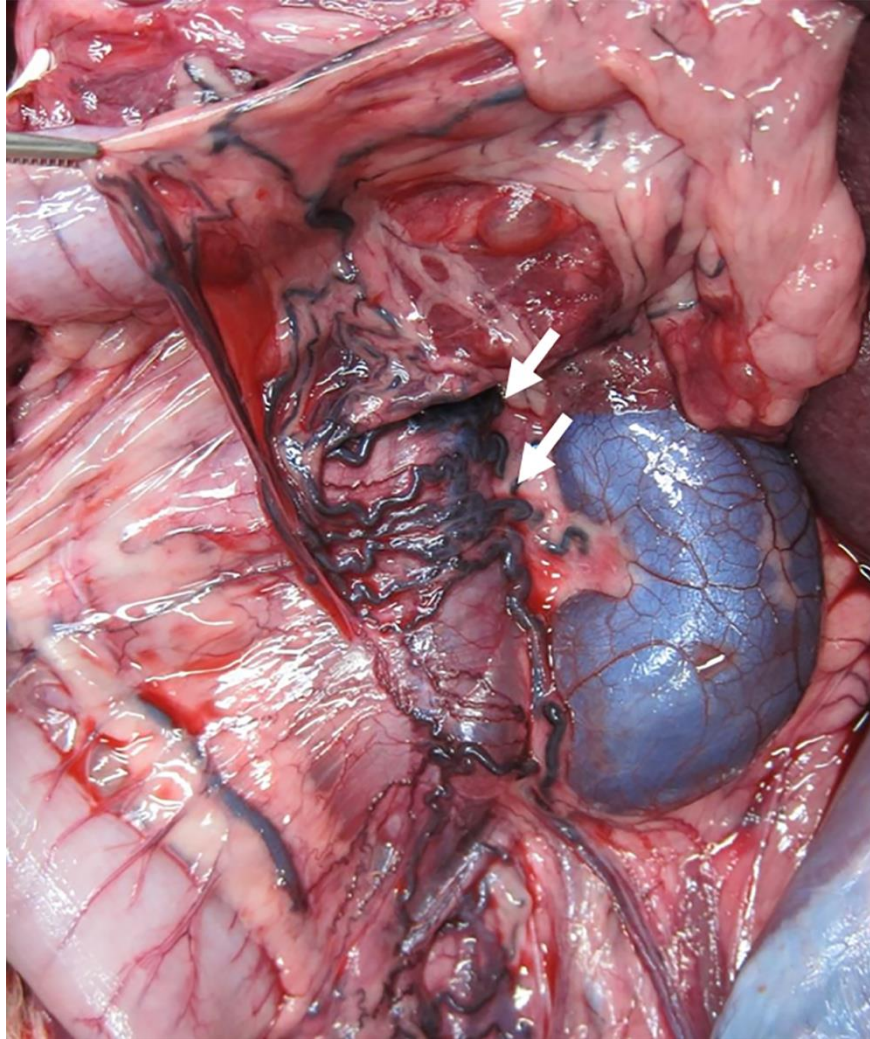

Figure 4. Photograph of the left perirenal area of a dog with experimentally induced portal hypertension. Notice the multiple small tortuous collateral vessels (arrows).

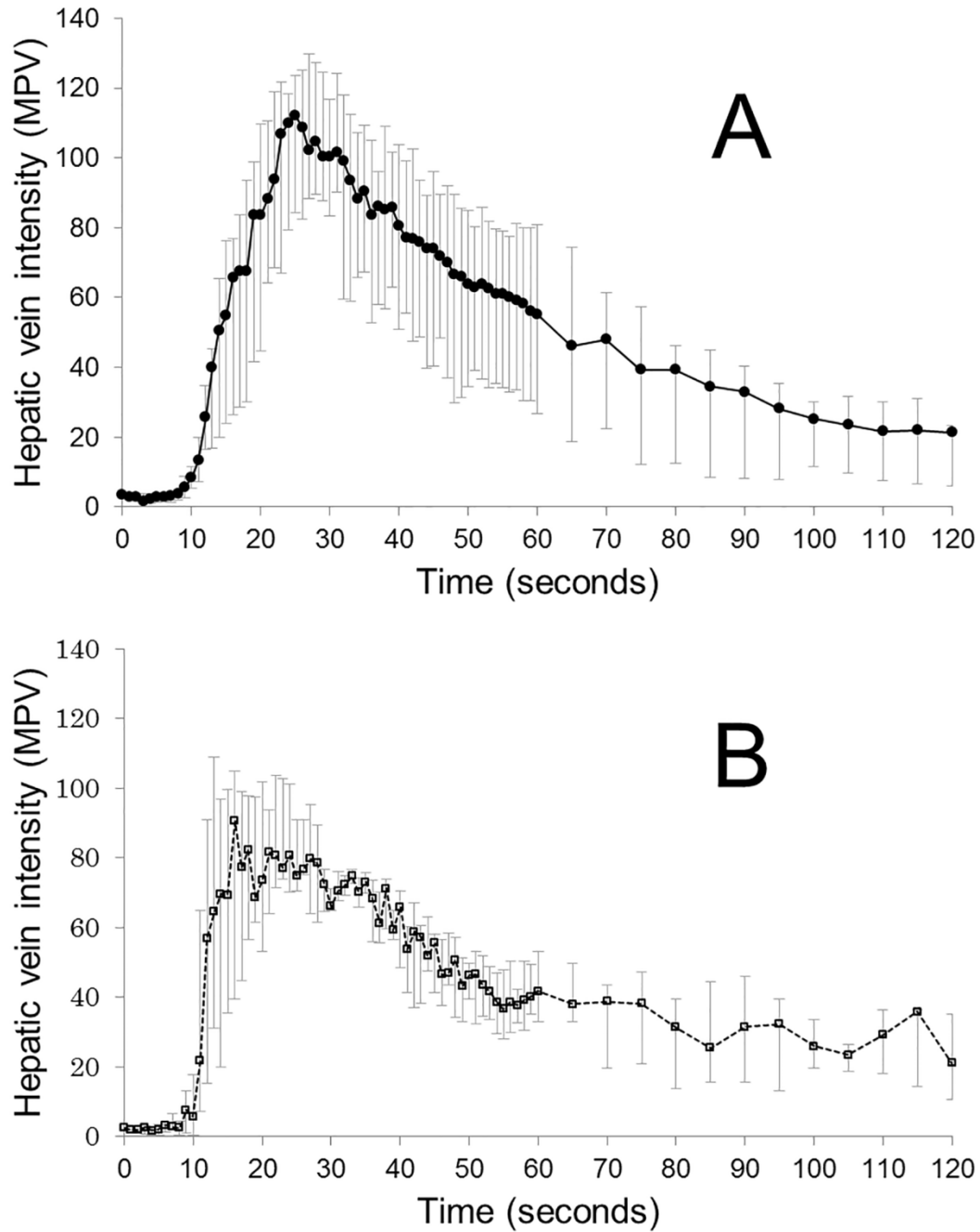

Figure 5. Time-intensity curve of the pixel intensity in the HV before (A) and after (B) induction of portal hypertension in 6 dogs. Values reported are median and range. Notice that the initial increase in the TIC was steeper after induction of portal hypertension than before induction. MPV, Mean pixel value.

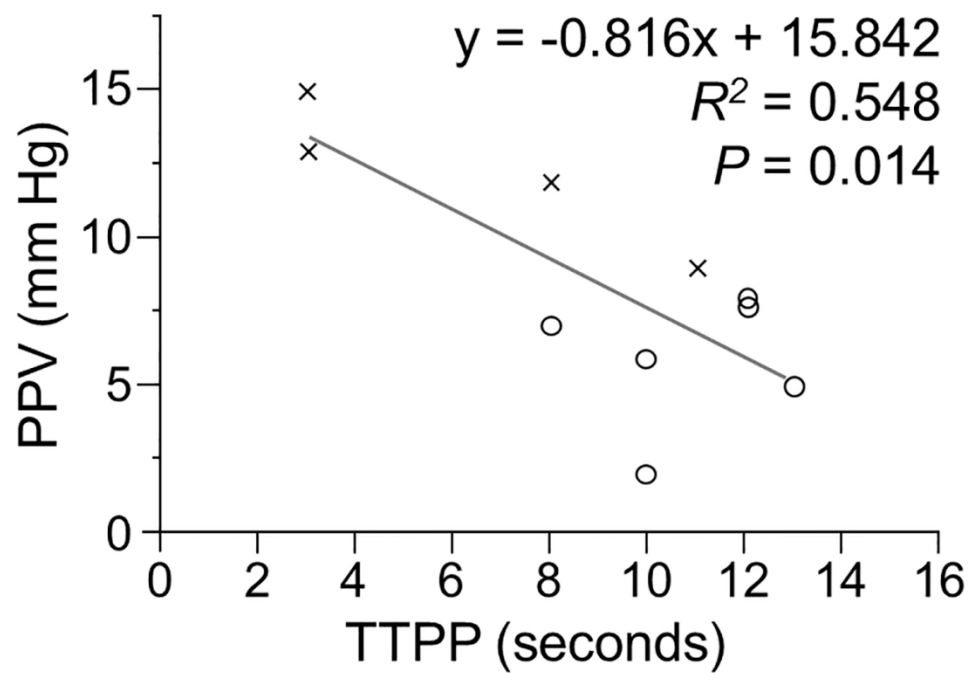

Figure 6. Graph of the relationship between TTPP and PVP obtained for dogs before (circles; n = 6) and after induction of portal hypertension (crosses; 4). The PVP could not be measured accurately in 2 dogs after induction of portal hypertension. Notice that there was a significant negative correlation between TTPP and PVP.

Table 2. Median (range) values for blood biochemical variables before and after induction of portal hypertension in 6 dogs.

Variable	Before induction	After induction	<i>P</i> - value*
Total protein (g/dl)	5.7 (5.2–6.2)	6.0 (5.7–7.2)	0.094
Albumin (g/dl)	3.1 (2.6–3.2)	2.8 (2.5–3.1)	0.210
ALT (IU/l)	34 (19–68)	223 (54–488)	0.014
AST (IU/l)	36 (24–44)	40 (23–86)	0.147
ALP (IU/l)	149 (78–381)	602 (435–838)	0.004
GGT (IU/l)	5.5 (1.3–8.0)	8.0 (4.0–10.0)	0.045
Total bilirubin (mg/dl)	0.1 (0.1–0.2)	0.3 (0.1–0.3)	0.020
Ammonia (μmol/dl)	39 (38–45)	59.5 (18–93)	0.199
Fasting TBA (μmol/dl)	2.3 (1.0–11.8)	17.4 (12.5–98.8)	0.008
Postprandial TBA (μmol/dl)	8.4 (2.9–16.0)	107.7 (73.5–186.2)	<0.001

*Values were considered significant at $P < 0.05$.

ALT, Alanine aminotransferase; AST, Aspartate aminotransferase; ALP, Alkaline phosphatase;

GGT, γ -glutamyltranspeptidase; TBA, Total bile acid.

Table 3. Mean $\pm$ SD values for CEUS perfusion parameters before and after induction of portal hypertension in 6 dogs.

Parameter	Before induction	After induction	<i>P</i> - value*
HVAT (seconds)	11.2 $\pm$ 1.9	11.7 $\pm$ 2.8	0.386
TTP (seconds)	15.0 $\pm$ 1.8	9.3 $\pm$ 4.9	0.008
TTPP (seconds)	10.8 $\pm$ 1.8	5.5 $\pm$ 3.8	0.003
WR (%)	79.5 $\pm$ 6.8	71.7 $\pm$ 13.7	0.082

*Values were considered significant at $P < 0.05$.

HVAT, hepatic vein arrival time; TTP, time to peak; TTPP, time to peak phase; WR, washout ratio.

Table 4. Results of simple regression analyses to determine the correlation between PVP and CEUS parameters or blood biochemical variables determined for 6 dogs before and after induction of portal hypertension.

Variable	R^2	AIC _c	<i>P</i> - value*
Postprandial TBA	0.675	53.4	0.004
Fasting TBA	0.584	55.9	0.010
TTPP	0.548	56.7	0.014
ALP	0.468	58.3	0.029
TTP	0.375	60.0	0.060
ALT	0.269	61.5	0.125
Total bilirubin	0.216	62.2	0.176
GGT	0.070	63.9	0.461

Six values before and 4 values after induction of portal hypertension were used for analyses because PVP could not be measured accurately in 2 dogs after induction of portal hypertension.

AIC_c, Akaike information criterion correction; ALT, Alanine aminotransferase; ALP, Alkaline phosphatase; GGT, γ -glutamyltranspeptidase; TBA, Total bile acid; TTP, time to peak; TTPP, time to peak phase.

4. DISCUSSION

In this study, changes in hepatic hemodynamics of dogs with experimentally induced portal hypertension were evaluated by use of CEUS. The enhancement pattern of the HV changed dynamically and was represented by shorter TTP and TTPP values.

Shorter time-dependent parameters indicated that the initial increase in the TIC became steeper, compared with the increase for the baseline TIC, which probably was related to the development of intrahepatic shunts between branches of the PV or hepatic artery (or both) and HV. Intrahepatic shunts have been detected in rats with portal hypertension induced by intraportal injection of microspheres,^{43,44} which is a method similar to the one used in the present study. The development of intrahepatic shunts can contribute to the shorter TTP and TTPP because the microbubbles passing through them can reach the HV directly without passing into the sinusoids. A similar rapid increase in the TIC was also reported for cirrhotic patients in clinical studies.^{17,25,45}

The TTPP had a significant negative correlation with PVP. However, this correlation was weaker than that for both fasting and postprandial TBA concentrations and PVP. Although TBA is helpful for determining the presence of clinically relevant hepatobiliary disease in dogs, many other pathological states can also increase its value.^{1,46} Because MAPSS formation induced by portal hypertension is one of the factors that can contribute to an increase in TBA concentration,⁴⁶ monitoring of TBA concentrations would not be suitable for assessing the severity of portal hypertension in clinical cases. On the other hand, hemodynamic analysis by use of CEUS has been evaluated mainly for use in assessing the severity of portal hypertension or

degree of hepatic fibrosis.^{17,18,20,25,47,48} However, many patients with metastases to the liver also have a left shift of the TIC similar to that seen for patients with cirrhosis.⁴⁹ Consequently, TTPP should be evaluated with caution and considering the underlying disorders. Further studies are warranted to evaluate the clinical use of TTPP for dogs with portal hypertension.

In addition, HVAT, another time-dependent parameter, did not change significantly from before to after the establishment of portal hypertension. This was an unexpected finding because it has been reported in several studies^{17,20,25} that HVAT is shorter in cirrhotic patients than in clinically normal volunteers and is negatively correlated with portal pressure. Furthermore, it has recently been reported³¹ that there is a similar shorter HVAT with the development of liver fibrosis in dogs with experimentally induced liver fibrosis. The difference between the experimentally induced portal hypertension in this study and patients with hepatic cirrhosis or experimentally induced liver fibrosis might be related to differences in the pathological condition. Hepatic cirrhosis and experimentally induced liver fibrosis mainly induce sinusoidal portal hypertension, which involves intrahepatic and extrahepatic hemodynamic changes that contribute to a shorter HVAT. In contrast, the study reported here represented presinusoidal portal hypertension that involved only slight periportal inflammation with no fibrosis. The characterization of ascites also substantiated the presinusoidal portal hypertension. In idiopathic portal hypertension, which is the most common cause of presinusoidal portal hypertension in humans, increased and dilated hepatic arterial branches that compensate for the reduced portal blood supply (such as that observed in patients with a cirrhotic liver) are not seen.⁵⁰ In the same manner as for idiopathic portal hypertension, it is possible that the method described for the study reported here might not induce the same hemodynamic changes as those seen in patients with cirrhosis.

This study is only the second that has described portal hypertension experimentally induced in dogs by intraportal administration of microspheres. As with the previous study,⁴² abundant MAPSS that resulted from increased portal venous resistance could be induced in all dogs. Formation of MAPSS was obvious during diagnostic imaging and necropsy. Microspheres in the pulmonary beds, which presumably reached the lungs through MAPSS, were also confirmed histologically. In view of these results, this could be a useful method to induce presinusoidal portal hypertension in dogs without clinically serious adverse events. However, several factors in the present study differed from those in previous studies. First, an adequate increase in portal pressure could not be induced by administration of microspheres at 10 mg/kg. Second, the increase in portal pressure was relatively milder in the present study (median PVP after induction of portal hypertension was 12.5 mm Hg). Investigators in previous study⁴² reported that administration of microspheres at 10 mg/kg at 5-day intervals (total of 6 injections) could induce portal hypertension, and the PVP increased to 24.3 mm Hg after 1 month. Although the reason for these differences is not clear, individual variability might be the most likely explanation because the total dose of microspheres injected into each dog was also widely variable in the present study.

In the study reported here, there was a significant increase in the fasting TBA concentration, but not in the ammonia concentration. We speculated that ammonia concentrations did not increase because other tissues, including the kidneys, muscles, brain, and intestines, could detoxify ammonia that escaped hepatic metabolism via MAPSS.⁵¹ In addition, because normal hepatocytes have a remarkable functional reserve for detoxifying ammonia,⁵² even ammonia that passed through the intrahepatic shunts might have been cleared effectively.

The present study had some limitations. First, the number of dogs used was small. In addition, it would be more appropriate to compare CEUS parameters between preinfusion and postinfusion values as well as values for a control group infused with saline solution (rather than microspheres). However, the method used required a surgical procedure to catheterize the PV; therefore, such a control group was not included on the basis of guidelines for use of laboratory animals.⁵³ Second, PVP after portal hypertension could not be measured in 2 dogs, which lowered the statistical power of the study.

The study reported here revealed that CEUS can be used for detecting hemodynamic changes induced by presinusoidal portal hypertension in dogs. The TTPP, a quantitative parameter measured from the TIC, was negatively correlated with PVP and can provide useful complementary information with regard to the presence of portal hypertension. These fundamental data derived by use of an experimentally induced condition may be valuable for conducting clinical trials.

5. SUMMARY

In this chapter, we have assessed the use of CEUS of the HV for the detection of hemodynamic changes associated with experimentally induced portal hypertension in dogs. Portal hypertension was induced by intraportal injection of microspheres (10 to 15 mg/kg) at 5-day intervals via the catheter which was surgically placed in the PV. Microsphere injections were continued until MAPSS were created. CEUS was performed before and after establishment of hypertension. TICs were generated from the ROI in the HV. Perfusion parameters measured for statistical analysis were HVAT, TTP, TTPP, and WR. The correlation between CEUS parameters and PVP was assessed by use of simple regression analysis. Portal hypertension was induced successfully in all dogs. Median total dose of microspheres was 170 mg/kg (range, 105–285 mg/kg). TTP and TTPP were significantly shorter after induction of portal hypertension. Simple regression analysis revealed a significant negative correlation between TTPP and PVP ($R^2 = 0.548$; $P = 0.014$).

CHAPTER 3

WASHOUT RATIO IN THE HEPATIC VEIN MEASURED BY CONTRAST-ENHANCED ULTRASONOGRAPHY TO DISTINGUISH BETWEEN INFLAMMATORY AND NONINFLAMMATORY HEPATIC DISORDERS IN DOGS

1. INTRODUCTION

In the previous chapter, we have evaluated the clinical feasibility of CEUS of the HV using normal dogs and dogs with experimentally-induced portal hypertension.^{54,55} Concurrently with these fundamental research, we have performed CEUS in dogs with various hepatic disorders in clinical settings. Through the accumulation of clinical data, we found that dogs with hepatitis tended to maintain the contrast effect of the HV when compared to the dogs with noninflammatory hepatic disorders. This finding was represented as lower WR values in the dogs with hepatitis.

In this chapter, we performed CEUS of the HV in dogs with various hepatic disorders, and prospectively evaluated whether the WR is a useful diagnostic aid for the differentiation of inflammatory and noninflammatory hepatic diseases in clinical settings. Concurrently, other time-dependent parameters including HVAT, TTP, and TTPP were also evaluated.

2. MATERIALS AND METHODS

2.1 Animals

2.1.1 Patients

Client-owned dogs presented to Hokkaido University Veterinary Teaching Hospital, with persistently high hepatic enzyme activity in blood samples between November 2012 and May 2016 were prospectively enrolled. Informed owner consent was obtained in all cases. Dogs presenting with acute signs (i.e., those characteristic of conditions such as acute hepatitis, common bile duct obstruction, or rupture of the gallbladder) or having apparent hepatic tumors detected using B-mode ultrasonography were excluded.

On the basis of the clinical findings including laboratory test results, diagnostic imaging findings, and histopathological results, dogs were divided into 4 groups: hepatitis, primary hypoplasia of the portal vein (PHPV), congenital portosystemic shunt (cPSS), and other hepatopathy. The diagnostic criterion for the hepatitis group was the presence of chronic inflammatory changes in a liver sample obtained using a Tru-cut biopsy, laparoscopy, or laparotomy procedure. PHPV was diagnosed according to the following criteria: (1) increased serum TBA or blood ammonia level and (2) histopathological findings consistent with PHPV without the presence of cPSS. cPSS was diagnosed if a single shunt vessel was identified on CT with morphological characteristics consistent with an extrahepatic cPSS⁵⁶ and not an acquired shunt.⁵⁷ Dogs with glycogen accumulation or other noninflammatory changes observed on histopathological examination of the liver were included in the other hepatopathy group. In

addition, dogs with hyperadrenocorticism with characteristic clinical signs and confirmed by adrenocorticotrophic hormone stimulation test or low-dose dexamethasone suppression test were included in the other hepatopathy group, regardless of the presence or absence of histopathological examination.

2.1.2 Control dogs

Six dogs were evaluated as healthy controls. The data from these dogs were established in chapter 1.⁵⁴

2.2 CEUS

2.2.1 Scanning

Preliminary B-mode ultrasonography was used to determine the CEUS imaging site in which the size of the HV was largest. If the HV on the right, draining from the right lateral lobe or caudate lobe, was suitable for CEUS, then the dog was positioned in left lateral recumbency with manual restraint, and the HV was identified using an intercostal approach. If the HV on the left, composed of the middle HV and left HV, was suitable, then the dog was positioned in dorsal recumbency, and the transducer placed in the subcostal area on the left upper abdomen. CEUS was performed as described in chapter 1. Perfusion of the HV was evaluated by scanning the HV for 2 minutes.

2.2.2 Settings

CEUS settings are as detailed in chapter 1.

2.3 Quantitative analysis

Quantitative analysis of CEUS images was performed as described in chapter 1.

2.4 Statistical analysis

Data were expressed as median values with ranges. Statistical analysis was performed with commercially available computer software (JMP Pro, version 11, SAS Institute Inc, Cary, NC, U.S.A.). The overall difference among groups was determined using the Kruskal–Wallis test, and then post-hoc multiple comparisons were made using the Steel-Dwass test. A receiver operating characteristic (ROC) curve was generated and the area under the ROC curve (AUROC) calculated to assess the performance of WR in predicting hepatitis. Sensitivity and specificity were calculated at various cutoff values. The optimal cutoff value was determined by the value with the highest Youden's index. For all analyses, *P* values of <0.05 were considered statistically significant.

3. RESULTS

3.1 Study dogs

CEUS was performed in 54 dogs. No adverse effects were noted in any of the dogs. Five dogs were excluded because histopathological examination disclosed no apparent abnormalities (4 dogs with Tru-cut biopsy samples and 1 dog with laparotomy samples). Two dogs were excluded because they could not be classified adequately into any group (1 dog suspected of ductal plate malformation and the other with concomitant cholangiohepatitis and glycogen accumulation). Six dogs were excluded because quantitative analyses could not be performed because of poor image quality. Finally, a total of 41 dogs, including 14 in the hepatitis group, 7 in the PHPV group, 9 in the cPSS group, and 11 in the other hepatopathy group, were enrolled in this study.

3.2 Differences in clinical parameters among groups

Diagnostic samples were obtained by Tru-cut biopsy, laparotomy, and laparoscopy procedures in 6, 4, and, 4 dogs, respectively, in the hepatitis group, and in 3, 2, and 2 dogs, respectively, in the PHPV group. In the other hepatopathy group, the 3 dogs without hyperadrenocorticism were diagnosed using samples obtained during laparoscopy.

The signalments of the dogs in each group were summarized in Table 5. The dogs in the other hepatopathy group were significantly older than those in the cPSS (Steel-Dwass; $P = 0.027$), PHPV ($P = 0.028$), and normal ($P = 0.011$) groups. The dogs in the hepatitis group were significantly older than those in the normal group ($P = 0.028$). The normal dogs were significantly heavier than those with hepatitis (Steel-Dwass; $P = 0.028$) or cPSS ($P = 0.015$). In

the hepatitis group, 8 dogs were considered to have portal hypertension because of the presence of multiple tortuous vessels consistent with the morphology of acquired shunts⁵⁷ or ascites. Seven dogs in the hepatitis group had histological evidence of fibrosis in their liver samples, evaluated as mild fibrosis in 1 dog, moderate fibrosis in 2 dogs, and marked fibrosis in 4 dogs. In the PHPV group, 3 dogs were considered to have portal hypertension. The dogs in the other groups had no clinical findings consistent with portal hypertension.

Blood biochemistry results obtained from the medical records were summarized in Table 6. ALT levels in the hepatitis, PHPV, and other hepatopathy groups were significantly higher than that in the normal group (Steel-Dwass; $P = 0.021$, 0.028 , and 0.010 , respectively), and ALT level in the hepatitis group was higher than that in the cPSS group ($P = 0.047$). AST levels in the hepatitis and PHPV groups were significantly higher than that in the normal group (Steel-Dwass; $P = 0.014$ and 0.043 , respectively). ALP levels in the hepatitis, PHPV, and the other hepatopathy groups were significantly higher than that in the normal group (Steel-Dwass; $P = 0.005$, 0.043 , and 0.011 , respectively), and ALP levels in the hepatitis and the other hepatopathy groups were higher than that in the cPSS group ($P = 0.008$ and 0.025 , respectively). GGT level in the hepatitis group was significantly higher than the levels in the PHPV, cPSS, and the normal groups (Steel-Dwass; $P = 0.042$, 0.007 , and 0.07 , respectively), and GGT in the other hepatopathy group was significantly higher than that in the normal group ($P = 0.025$). The fasting TBA concentration in the cPSS group was significantly higher than the concentrations in the hepatitis and normal groups (Steel-Dwass; $P = 0.037$ and 0.020 , respectively).

3.3 Differences in CEUS parameters among groups

The TICs for each group including the normal group were shown in Figure 7. The pixel intensity at the end of the CEUS study was highest in the hepatitis group, followed by the PHPV, cPSS, other hepatopathy, and normal groups. In particular, the hepatitis group showed little attenuation from PI.

Results of CEUS parameters in each group were summarized in Table 7. WR in the hepatitis group was significantly lower than that in the other groups (Steel-Dwass; vs. PHPV, $P = 0.027$; vs. cPSS, $P = 0.002$; vs. other hepatopathy, $P < 0.001$; vs. normal dogs, $P = 0.006$). The data distribution of WR in each group is shown in Figure 8. Most hepatitis patients showed a WR value of $<30\%$. The PHPV and cPSS groups showed a similar broad distribution, whereas the distribution in the other hepatopathy group was similar to that in the normal group.

The HVAT in the hepatitis, cPSS, and other hepatopathy groups was significantly shorter than that in the normal group (Steel-Dwass; $P = 0.043$, 0.049 , and 0.024 , respectively). On the other hand, no significant difference was detected between the PHPV and the normal dogs. TTP and TTPP were not different among the groups.

3.4 ROC analysis

When the ROC curve was constructed to assess the diagnostic accuracy of WR for hepatitis, the AUROC was 0.960 , with a 95% confidence interval of 0.853 – 0.990 . Table 8 shows the results of ROC analysis with various cutoff values, which were determined using ROC curves. A WR of $\leq 37.1\%$ showed the highest Youden's index, and resulted in a sensitivity of 100% (95% confidence intervals, 78.5 – 100%) and specificity of 85.2% (95% confidence intervals, 67.5 – 94.1%) for the prediction of hepatitis.

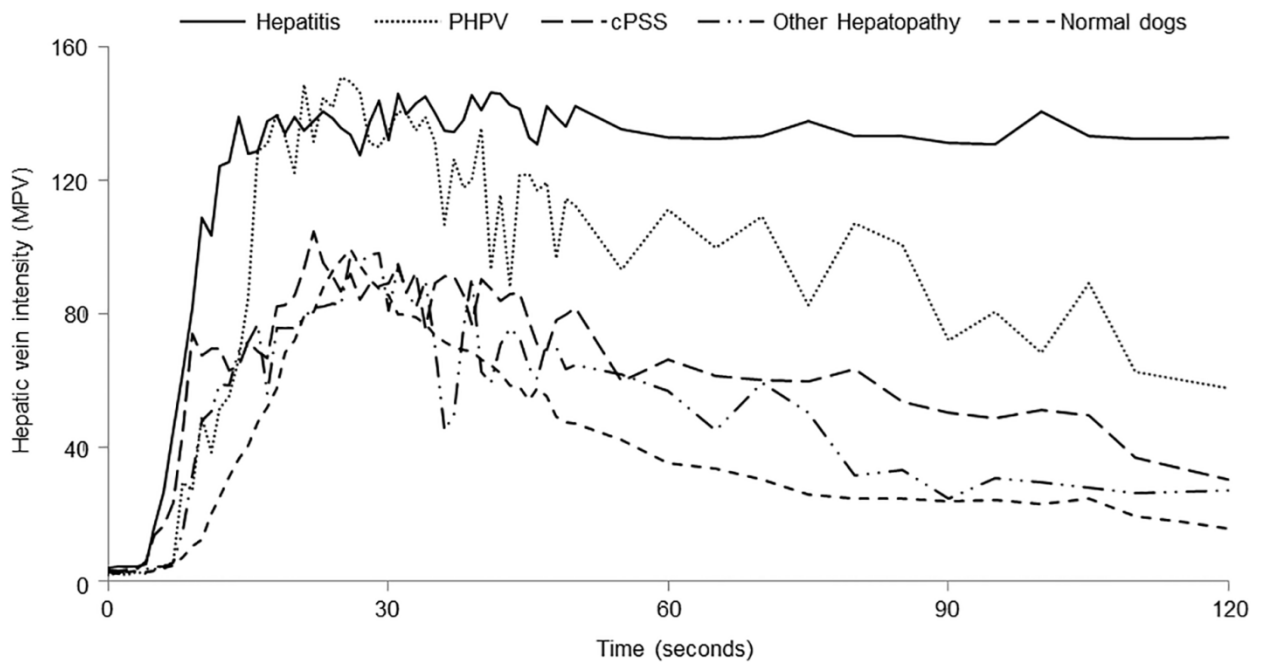

Figure 7. Time-intensity curves showing the mean pixel intensity values for each group. The pixel intensity at 120 seconds was the greatest in the hepatitis group (solid line), followed by the primary hypoplasia of the portal vein (PHPV, dotted line), congenital portosystemic shunt (cPSS, long dash line), other hepatopathy (long dash double-dotted line), and normal (dash line) groups. MPV, mean pixel value.

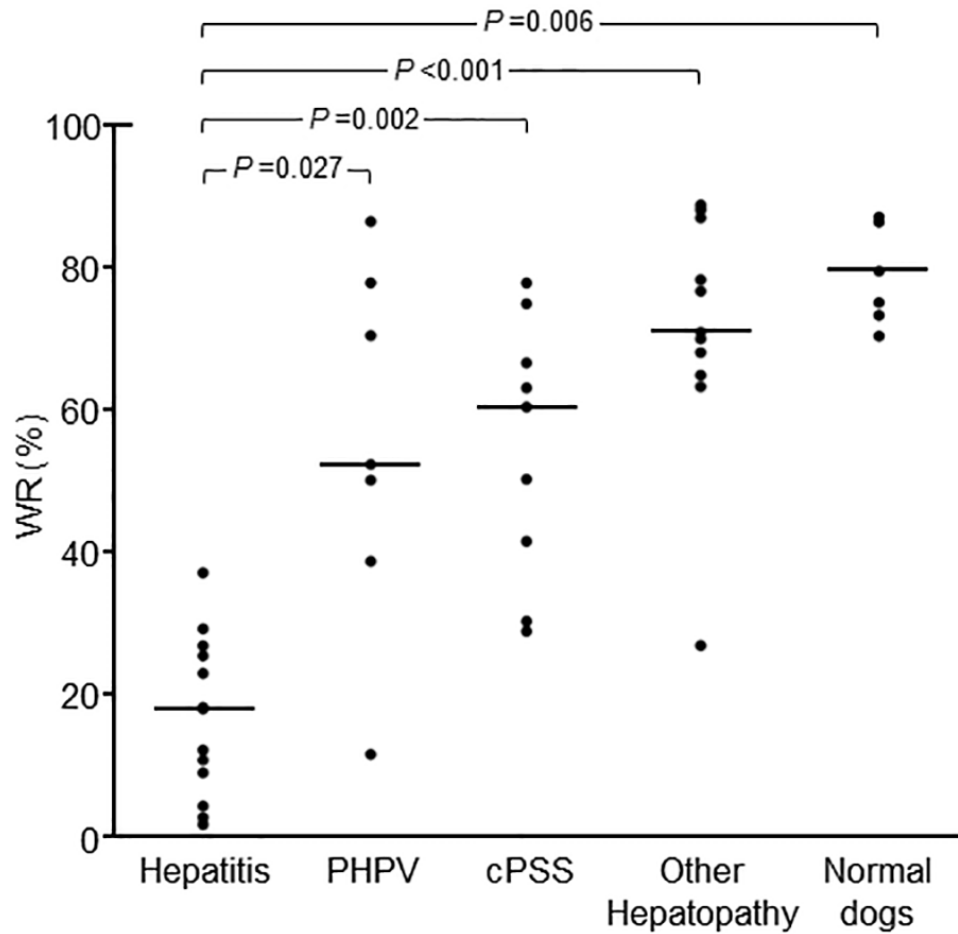

Figure 8. Plots of washout ratio (WR) in each group. Medians are indicated with horizontal lines.

Horizontal bars indicate statistically significant comparisons and their P values. WR in the hepatitis group was significantly lower than that of the other groups. PHPV, primary hypoplasia of the portal vein; cPSS, congenital portosystemic shunt.

Table 5. Signalments of dogs in the hepatitis, PHPV, cPSS, and other hepatopathy groups.

	Hepatitis (n=14)	PHPV (n=7)	cPSS (n=9)	other hepatopathy (n=11)	Normal dogs (n=6)
Age (years) *	10 (0–12) ^{a,b}	2 (1–10) ^{b,c}	5 (0–11) ^{b,c}	11 (3–17) ^a	2 (2–5) ^c
Weight (kg) *	6.8 (3.3–11.1) ^a	3.2 (1.7–11.4) ^{a,b}	4.4 (2.2–8.4) ^a	6.4 (2.2–27) ^{a,b}	11.1 (9.7–12.5) ^b
Sex	male (n=2), female (3), castrated male (4), spayed female (5)	male (n=5), spayed female (2)	male (n=3), female (1), castrated male (3), spayed female (2)	female (n=4), castrated male (3), spayed female (4)	male (n=3), female (3)
Breed	Miniature dachshund (n=3), Border collie (2), American cocker spaniel (1), Cavalier king charles spaniel (1), Chihuahua (1), English cocker spaniel (1), Miniature pinscher (1), Papillon (1), Shiba (1), Toy poodle (1), West Highland white terrier (1)	Miniature schnauzer (n=2), Belgian Griffon (1), Chihuahua (1), Toy poodle (1), Yorkshire terrier (1), Mix (1)	Miniature schnauzer (n=2), Yorkshire terrier (2), Mix (2), Chihuahua (1), Miniature dachshund (1), Pekinese (1)	Miniature dachshund (n=5), Beagle (1), Chihuahua (1), Doberman (1), Papillon (1), Toy poodle (1), Yorkshire terrier (1)	Beagle (n=6)
Classification	chronic hepatitis (n=6), chronic cholangiohepatitis (6), lobular dissecting hepatitis (1), copper- associated chronic hepatitis (1)		splenophrenic (n=6), splenoazygous (2), right gastric-caval (1)	PDH (n=6), AT (2), glycogen accumulation (2), copper accumulation (1)	

*Values are expressed as median (range).

PHPV, primary hypoplasia of the portal vein; cPSS, congenital portosystemic shunt; PDH, pituitary-dependent hyperadrenocorticism; AT, adrenal tumor.

Values with different superscripts are significantly different from other values, values with the same superscripts are not different.

Table 6. Blood biochemical parameters of dogs in the hepatitis, PHPV, cPSS, and other hepatopathy groups.

	Hepatitis	n	PHPV	n	cPSS	n	other hepatopathy	n	Normal dogs	n
TP	6.2	14	5.5	7	6	9	6.8	6	5.7	6
(RI: 5.0–7.2 g/dl)	(4.7–7.7)		(4.3–6.8)		(4.7–7.8)		(5.6–7.9)		(5.1–6.2)	
ALB	2.9	14	3.2	7	2.7	9	3.9	6	3.0	6
(RI: 2.6–4.0 g/dl)	(1.9–3.6)		(1.7–3.7)		(2.1–3.6)		(2.8–4.4)		(2.7–3.3)	
ALT	463	14	412	7	77	9	261	11	46	6
(RI: 17–78 IU/l)	(29–>1000) ^a		(95–>1000) ^{a,b}		(13–282) ^{b,c}		(92–>1000) ^{a,b}		(28–65) ^c	
AST	100	13	87	7	39	8	46	11	32	6
(RI: 17–44 IU/l)	(33–344) ^a		(36–267) ^{a,b}		(27–96) ^{a,b}		(21–122) ^a		(23–37) ^b	
ALP	1439	14	496	7	235	9	2530	11	159	6
(RI: 47–254 IU/l)	(335–>3500) ^a		(173–1525) ^{a,b}		(51–483) ^{b,c}		(233–>3500) ^a		(50–233) ^c	
GGT	50	12	9	7	7	7	19	7	4	6
(RI: 5–14 IU/l)	(9–238) ^a		(6–49) ^{b,c}		(3–10) ^{b,c}		(9–523) ^{a,b}		(4–7) ^c	
T-Bil	0.7	14	0.1	7	0.2	9	0.2	9	0.3	6
(RI: 0.1–0.5 mg/dl)	(0.2–17.9)		(0.1–2.2)		(0.1–0.3)		(0.1–0.5)		(0.2–0.3)	
T-CHO	285	14	141	5	163	7	266	5	167	6
(RI: 111–312 mg/dl)	(93–450)		(35–494)		(40–334)		(200–432)		(147–172)	
Ammonia	38	13	89	3	102	9	13	3	19	6
(RI: 19–120 µmol/dl)	(10–301)		(35–124)		(10–379)		(0–15)		(12–34)	
TBA	54.1	7	50.4	5	207.5	9	2.5	2	1.4	6
(RI: 0–15 µmol/dl)	(5.4–139) ^a		(5.9–299) ^{a,b}		(63.6–374.2) ^b		(2–2.9) ^{a,b}		(0.1–7.7) ^a	

Values are expressed as median (range).

PHPV, primary hypoplasia of the portal vein; cPSS, congenital portosystemic shunt; TP, total protein; ALB, albumin; ALT, alanine aminotransferase; AST, aspartate aminotransferase; ALP, alkaline phosphatase; GGT, γ -glutamyltranspeptidase; T-Bil, total bilirubin; T-CHO, total cholesterol; TBA, total bile acid; RI, reference interval.

Values with different superscripts are significantly different from other values; values with no or the same superscripts are not different.

Table 7. CEUS perfusion parameters of dogs in the hepatitis, PHPV, cPSS, other hepatopathy group, and normal groups.

	Hepatitis (n=14)	PHPV (n=7)	cPSS (n=9)	other hepatopathy (n=11)	Normal dogs (n=6)
HVAT (seconds)	7 (5–16) ^a	10 (7–15) ^{a,b}	7 (4–15) ^a	9 (5–14) ^a	13.5 (9–22) ^b
TTP (seconds)	12 (6–19)	9 (5–13)	11 (3–26)	12 (3–23)	12.5 (6–24)
TTPP (seconds)	6 (3–18)	4 (3–11)	5 (2–20)	10 (3–17)	8 (6–13)
WR (%)	18.0 (2.0–37.0) ^a	52.2 (11.5–86.3) ^b	60.0 (28.6–77.4) ^b	70.5 (26.6–88.4) ^b	78.0 (60.7–91.7) ^b

Values are expressed as median (range).

PHPV, primary hypoplasia of the portal vein; cPSS, congenital portosystemic shunt; HVAT, hepatic vein arrival time; TTP, time to peak; TTPP, time to peak phase; WR, washout ratio.

Values with different superscripts are significantly different from other values; values with no or the same superscripts are not different.

Table 8. Diagnostic accuracy of the WR with various cutoff values for the diagnosis of hepatitis.

Cutoff Value (%)	% Sensitivity (95% confidence intervals)	% Specificity (95% confidence intervals)	Youden's index
≤ 37.1	100 (78.5–100)	85.2 (67.5–94.1)	0.852
≤ 29.2	92.9 (68.5–98.7)	88.9 (71.9–96.1)	0.818
≤ 26.8	85.7 (60.1–96.0)	92.6 (76.6–97.9)	0.783
≤ 25.4	78.6 (52.4–94.4)	96.3 (81.7–99.3)	0.749

WR, washout ratio.

4. DISCUSSION

In this chapter, we evaluated the differences in CEUS parameters among dogs with various hepatic disorders. As a result, we found that the WR was significantly lower in the hepatitis group than in the other groups, and may be a useful marker to distinguish between inflammatory and noninflammatory hepatic diseases. To the best of our knowledge, WR of the HV has not been assessed previously either in human or veterinary medicine.

The disposition of perflubutane in rats after IV injection of Sonazoid[®] has been reported.⁵⁸ They found that the total amount of perflubutane recovered in the analyzed tissues at 5 minutes after injection was 69.2% of the injected dose and 50.7% of the injected dose was recovered in the liver.⁵⁸ This result indicates that metabolism by the liver largely contributes to the decrease in blood concentrations of perflubutane during the early phase. Because Sonazoid[®] is phagocytized effectively by Kupffer cells when it passes through the sinusoids,⁴ we considered that decreased Kupffer cell phagocytosis in the hepatitis group was the most likely reason for the lower WR results in this group.

Decreased uptake of microbubbles by Kupffer cells may be due to : (1) decreased number of Kupffer cells, (2) disrupted hepatic microcirculation, and (3) impaired phagocytic function of the Kupffer cells. The number of Kupffer cells may be decreased in patients with microhepatia or in patients with chronic hepatitis if the inflammation is severe enough to induce hepatocellular necrosis or fibrosis.⁵⁹ The hepatic microcirculation of the contrast agent may be interrupted because of narrowed sinusoids or portal branches. Moreover, intrahepatic shunts may be established in response to increased portal resistance. Intrahepatic shunts originated at zone I and

diverted up to 70% of the portal venous blood from zone III regions in the rat liver after intraportal microsphere injections.⁴⁴ Therefore, intrahepatic shunts may cause some of the microbubbles to bypass the hepatocytes and Kupffer cells, and bypassed Sonazoid[®] could be removed by exhalation or uptake in other tissues, such as the spleen, kidney, and lung.⁵⁸ However, the distribution proportion of Sonazoid[®] in the liver is more than half, and bypassed Sonazoid[®] recirculated into the liver may result in a prolonged contrast effect in the HV. Impaired phagocytic function of Kupffer cells may occur in various hepatic disorders. The accumulation of the hepatic parenchyma-specific contrast agent, Levovist[®], was decreased remarkably in nonalcoholic steatohepatitis patients compared with nonalcoholic fatty liver disease patients and healthy volunteers.⁶⁰ Recent reports indicated that this low accumulation of contrast agent is caused mainly by decreased phagocytic capacity, and not number of Kupffer cells in animal disease models.^{31,32} Kupffer cell dysfunction has been studied mainly in relation to nonalcoholic steatohepatitis in humans, but similar imaging findings have been reported in patients with cirrhosis resulting from chronic viral hepatitis.^{61,62} Although canine Kupffer cell dysfunction in relation to hepatic disorders has never been reported, impaired phagocytic function of Kupffer cells may have contributed to lower WR in the hepatitis group in the current study.

The aforementioned factors are not specific to hepatitis cases. For example, disturbed hepatic microcirculation followed by the establishment of intrahepatic shunts is generally present in PHPV, and an extrahepatic shunt in cPSS can cause some of the microbubbles to bypass the liver, similar to intrahepatic shunts. In addition, microhepatia can be present in both PHPV and cPSS. Moreover, extrahepatic factors that can decrease intrahepatic circulation, such as hypotension, congestion of the HV, and blood hyperviscosity, might impair the uptake of microbubbles by

Kupffer cells. Thus, although several factors can lead to reduced WR values, the significantly low WR in the hepatitis group in the present study suggest that hepatitis is most likely to involve these intrahepatic and extrahepatic factors, followed by PHPV, cPSS, and other hepatopathy. Because approximately half of the hepatitis dogs in this study had likely portal hypertension or hepatic fibrosis, the presence of acquired shunts or fibrosis might have substantially contributed to decreased WR in this group.

The reason WR has not been assessed previously might be related to the background of the CEUS study. HVAT was the first and most investigated CEUS parameter for assessing the severity of liver fibrosis.^{18,19} Some studies have measured additional parameters to improve diagnostic accuracy, including transit time between the hepatic artery and vein and the slope gradient of the hepatic artery, PV, and HV.^{17,25,26} However, most studies have focused on the initial upslope of the TIC, not on the attenuation of its intensity. Moreover, the difference in contrast agents could be another reason. It was reported that 99% of Sonazoid[®] and 47% of Levovist[®] were phagocytosed by Kupffer cells in vitro, whereas only 7.3% of SonoVue[®] was phagocytosed.⁴ Current study was based on the speculation that differences in Kupffer cell phagocytosis among the various hepatic disorders would result in different WR values, and this analysis using one of the abovementioned contrast agents would not have provided the same results.

ROC analysis showed that WR has good diagnostic accuracy for the diagnosis of hepatitis (Table 8). We speculate that not only the differences in WR values among the groups but also the favorable repeatability of WR itself, which was demonstrated in chapter 1,⁵⁴ might have contributed to this finding. When the cutoff value of WR based on the ROC analysis was set at 37.1% (Table 8), 4 dogs (including 1 in the PHPV group, 2 in the cPSS group, and 1 in the other

hepatopathy group) would have had false-positive diagnoses of inflammatory liver disorders. Among them, the PHPV dog showed a considerably lower WR (11.5%) than that of the other PHPV dogs. This dog was clinically ill with hyperbilirubinemia and portal hypertension, and died 36 days after the CEUS examination. The owner refused a post mortem examination. Considering that the prognosis of this dog was apparently worse than that of the other PHPV dogs and that the dog exhibited clinical evidence of hepatic dysfunction and portal hypertension, its hepatic function and microcirculation might have been severely impaired, which could explain the low WR value. Alternatively, coexistence of another hepatic disease could not be excluded in this dog because one of the major limitations of hepatic biopsy procedures is sampling error in unevenly distributed lesions⁵¹ and a post mortem examination could not be performed. The dog in the other hepatopathy group also showed a lower WR value (26.6%) than did the other dogs. This dog was clinically ill with remarkably high hepatic enzyme levels (ALT, >1000 IU/L). Before the first admission, the dog had been treated with prednisolone by the referring veterinarian, but the clinical signs associated with the administration of prednisolone included only polyuria and polydipsia. The histopathological diagnosis was glycogen accumulation. As the dose of prednisolone was tapered, the dog gradually recovered and its hepatic enzyme levels also decreased. The relationship between the hepatic histopathology and clinical illness could not be determined. These findings suggest that glycogen accumulation can result in decreased WR.

Time-dependent CEUS parameters including HVAT, TTP, and TTPP were also evaluated in the present study. Recent research indicated shortening of the HVAT with the development of liver fibrosis in a CCl₄-induced canine liver fibrosis model.³¹ The HVAT, not only in the hepatitis group, but also in the cPSS and other hepatopathy groups, was significantly shorter than

that in normal dogs. This finding suggests that hemodynamic changes associated with decreased portal supply might occur in various hepatic disorders in dogs. In chapter 2, we found that TTP and TTPP were shortened significantly in experimentally induced presinusoidal portal hypertension in dogs and that TTPP had significant negative correlation with the portal pressure.⁵⁵ Although PHPV can also induce presinusoidal portal hypertension, no statistical difference was detected between the PHPV and the normal dogs. A possible reason for this finding is that not all dogs in the PHPV group were considered to have portal hypertension. Therefore, time-dependent parameters should be used to monitor the severity of disease, not for differential diagnosis.

There are some limitations in the present study. First, the number of dogs used was relatively small. Second, because liver biopsy samples were not obtained from the dogs with hyperadrenocorticism, the coexistence of other hepatic diseases in these dogs could not be ruled out. Third, the operators were not blinded to each dog's clinical findings. Further blinded study by other institutions is warranted.

In conclusion, this study showed that CEUS of the HV using Sonazoid[®] can provide useful information in differentiating non-neoplastic hepatic diseases in dogs. WR can distinguish hepatitis from noninflammatory disorders with high accuracy. Although hepatic biopsy remains the gold standard for definitive diagnosis, this method may be a useful alternative to investigate the presence or absence of hepatitis.

5. SUMMARY

In this chapter, we have investigated whether the WR in the HV measured using CEUS can distinguish between inflammatory and noninflammatory hepatic disorders in dogs. Forty-one client-owned dogs with hepatic disorders including 14 with hepatitis, 7 with PHPV, 9 with cPSS, and 11 with other hepatopathy, were prospectively enrolled. Six dogs without having any hepatic disease were also evaluated as healthy controls. WR in the hepatitis group (median, 18.0%; range, 2.0–37.0%) was significantly lower than that of the PHPV (median, 52.2%; range, 11.5–86.3%), cPSS (median, 60.0%; range, 28.6–77.4%), other hepatopathy (median, 70.5%; range, 26.6–88.4%), and normal (median, 78.0%; range, 60.7–91.7%) groups. The AUROC for hepatitis was 0.960, with a 95% confidence interval of 0.853–0.990. $WR \leq 37.1\%$ resulted in a sensitivity of 100% (95% confidence interval, 78.5–100%) and specificity of 85.2% (95% confidence interval, 67.5–94.1%) for the prediction of hepatitis. WR can distinguish hepatitis from the other noninflammatory disorders with high accuracy. This result might reflect the impaired Kupffer cell phagocytosis in dogs with hepatitis.

GENERAL CONCLUSION

The goal of this study was to determine the feasibility of CEUS in the diagnosis of canine diffuse liver disease. The findings of the present study suggest that the CEUS of the HV can be used to predict inflammatory hepatic disorders, such as chronic hepatitis and cirrhosis. Furthermore, it can provide complementary information for predicting portal hypertension.

In chapter 1, we have characterized CEUS findings of the HV in normal dogs and assessed the repeatability of this method both in a conscious group and a sedated group. The contrast effect of the HV developed gradually to reach PI, followed by gradual loss of enhancement. The intensity dropped to almost 20% of PI at the end of the examination. In regard to the perfusion parameters, there were no statistically significant differences between the 2 groups, but CVs for HVAT, TTP and TTPP in the conscious group were higher than sedated group with the exception of WR.

In chapter 2, we have assessed the use of CEUS of the HV for the detection of hemodynamic changes associated with experimentally induced portal hypertension in dogs. Briefly, the implantable port device was surgically inserted in the PV in 6 dogs, and portal hypertension was induced by intraportal injection of microspheres at 5-day intervals via the catheter. As a result, the contrast enhancement of the HV changed dynamically after induction of portal hypertension, which was characterized by a rapid increase in the intensity. TTP and TTPP were significantly shortened. Furthermore, TTPP was negatively correlated with PVP. Thus, the TTPP, a quantitative parameter measured from the TIC, can provide useful complementary information for predicting portal hypertension.

In chapter 3, we have investigated the diagnostic value of CEUS for the differentiation of canine diffuse liver disease. Forty-one client-owned dogs that were presented to Hokkaido University Veterinary Teaching Hospital between November 2012 and May 2016 were prospectively enrolled. These dogs included 14 with hepatitis, 7 with PHPV, 9 with cPSS, and 11 with other hepatopathy. The reference value established in chapter 1 was used as healthy control. As a result, WR in the hepatitis group was significantly lower than that of the PHPV, cPSS, other hepatopathy, and normal groups. The AUROC for hepatitis was 0.960. $WR \leq 37.1\%$ resulted in a sensitivity of 100% and specificity of 85.2% for the prediction of hepatitis. These results indicated that WR can distinguish hepatitis from the other noninflammatory disorders with high accuracy in clinical settings.

There were several limitations about this examination. First, this method requires clear visualization of the HV. Thus, this factor could be a major limitation in dogs with microhepatia, excessively obese dogs, and in uncooperative dogs. In case of failure to obtain adequate images of the HV, analysis of the liver parenchyma may have an advantage over the method used in the present study. Second, although this method has the potential to detect the inflammatory hepatic disorders, it cannot provide further information such as that yielded by the histologic examination of hepatic biopsy samples. For example, the dog with hepatic copper accumulation might have required specific therapy, and this condition could only have been identified after examination of hepatic biopsy samples and copper analysis. However, CEUS is a less invasive method compared with hepatic biopsy, and may be useful in combination with blood tests and conventional B-mode ultrasonography in providing additional information regarding the cause of hepatic disorders in cases in which the owner does not consent to liver biopsy.

In conclusion, through this study we are able to characterize the CEUS findings of the HV in dogs. WR, a quantitative parameter measured from the TIC, can distinguish hepatitis from noninflammatory disorders with high accuracy. Furthermore, CEUS may also be potentially useful in monitoring the portal pressure. Future study plans should include a bigger population, with multiple institution involvement for validation of this method.

JAPANESE SUMMARY (要旨)

Application of contrast-enhanced ultrasonography of the hepatic vein for the differentiation of canine diffuse liver disease

(犬のびまん性肝疾患の鑑別における肝静脈造影超音波検査の応用)

犬は、急性肝炎に比べ慢性肝炎の罹患率が高い。慢性肝炎のほとんどはその原因が明らかではなくいずれも進行性であり、最終的に肝線維症、肝硬変へと進行する。病態が進み、腹水貯留、肝性脳症、黄疸など肝不全徴候が認められた時点で治療介入をしても、すでに大部分の肝組織は不可逆的な障害を受けているため予後改善は困難である。よって、早期の診断、治療が必要不可欠であるが、初期の臨床徴候は非特異的、またはほとんど症状を呈さないため、オーナー自身が気付く事は難しい。また健康診断のために血液検査を実施したとしても、他の肝疾患との鑑別には有用ではないため、確定診断には肝生検が必要不可欠である。しかしながら、侵襲的な検査であるため全症例に実施するのは難しい。そこで本研究では、超音波造影剤ソナゾイドを使用した肝静脈造影超音波検査（CUES）に着目した。本検査は、肝炎や肝硬変に起因する肝臓内の血行動態の変化（動脈化）を非侵襲的に検出することが可能であり、肝生検や観血的門脈圧測定の代替法として近年医学領域で注目されている。本研究の目的は、ソナゾイドを用いた犬の

肝静脈 CEUS の手法を確立し、犬のびまん性肝炎、特に慢性肝炎や肝硬変の診断に寄与することである。

本研究は、①正常犬を用いた基準値の確立と検査の再現性評価、②実験的に作出した犬の前類洞性門脈高血圧モデルにおける CEUS 測定値の変動解析、③臨床例 41 頭を対象にした慢性肝炎の検出における CEUS の有用性の検討、の 3 段階で実施した。

肝静脈 CEUS は、ソナゾイド 0.01 mL/kg を静脈内投与後から 2 分まで行い、画像解析ソフト ImageJ を用いて肝静脈内のエコー輝度の経時的変化を解析した。Time-intensity curve (TIC) を作成し、TIC 上に肝静脈到達時間 (HVAT)、最高点到達時間 (TTP)、最高相到達時間 (TTPP)、減衰率 (WR) の 4 つの測定項目を設定した。

実験 1 では、健康なビーグル犬 12 頭に対し各 3 回 CEUS を行った。プロポフォール の持続点滴によって不動化を実施した鎮静群 (n=6) と、用手保定のみで CEUS を実施した覚醒群 (n=6) の 2 群についてそれぞれ測定項目の基準値を確立し、さらに検査の再現性を評価するため変動係数 (CV) を算出した。ソナゾイド投与後、肝内血管は肝動脈、門脈、肝静脈の順に造影増強効果を受け、肝静脈のエコー輝度は他の血管に比べ緩徐に上昇し、造影効果が最大値に達するまで約 10 秒を要した。造影効果はその後徐々に減衰していき、検査終了時のエコー輝度は最大値の約 20%であった。両群の測定項目に有意差は認められなかった。鎮静群の測定項目の CV は 11.8–14.8%であり良好な再現性を示したが、覚醒群の CV は WR (7.6%) 以外は 25.3–29.7%であり鎮静群と比較し高い傾向であった。

実験 2 では、ビーグル犬 6 頭に門脈高血圧を誘導し、その前後で CEUS の測定項目がどのように変化するかを検討した。開腹手術下で脾十二指腸静脈から挿入したカテーテ

ルの先端を肝門部の門脈本幹で固定し、対側のポート部を右上腹部の皮下に縫合した。直径 105–310 μm のマイクロビーズ 10–15 mg/kg を 5 日間隔でポート部より投与し、肝内門脈を徐々に塞栓させることで門脈圧を上昇させた。全ての犬で門脈高血圧を誘導することが可能であり、必要なビーズ量の中央値は 170 mg/kg（範囲：105–285 mg/kg）であった。肝静脈は門脈高血圧を誘導する前と比較し急速に造影増強され、TIC の上昇率が増加していた。4 つの測定項目のうち、TTP、TTPP の有意な短縮が認められた。単回帰分析の結果、TTPP と門脈圧との間に負の相関が認められた（ $R^2 = 0.548$; $P = 0.014$ ）。以上の結果から、門脈高血圧によって TTPP が短縮することが明らかとなり、これは門脈高血圧に伴う肝臓の動脈化を反映していると考えられた。

実験 3 では、2012 年 11 月から 2016 年 5 月に北海道大学大学院獣医学研究科附属動物病院に来院し、びまん性肝疾患と診断された犬 41 頭を対象に肝静脈 CEUS を行った。肝生検や臨床病理検査結果をもとに、対象犬を肝炎群、原発性門脈低形成群、先天性門脈体循環シャント群、その他の肝疾患群に分類し、実験 1 で確立した正常犬のデータを合わせて各群の測定項目の差異を検討した。その結果、肝炎群における WR（中央値 18.0%、範囲 2.0–37.0%、 $n=14$ ）は、原発性門脈低形成群（中央値 52.2%、範囲 11.5–86.3%、 $n=7$ ）、先天性門脈体循環シャント群（中央値 60.0%、範囲 28.6–77.4%、 $n=9$ ）、その他の肝疾患群（中央値 70.5%、範囲 26.6–88.4%、 $n=11$ ）、および正常犬（中央値 78.0%、範囲 60.7–91.7%、 $n=6$ ）に比べ有意に低値であった。ROC 解析の結果、WR を $\leq 37.1\%$ とした場合の慢性肝炎の診断精度は、AUROC 0.960、感度 100%、特異度 85.2% であった。以上の結果から、WR は実際の臨床例において慢性肝炎とその他の肝疾患を鑑別できる可能性が示唆された。

本研究によって、ソナゾイドを用いた犬の肝静脈 CEUS の手法が確立され、TIC 上に設定した測定項目のうち、WR は犬の慢性肝炎の診断に有用である可能性が示唆された。超音波造影剤ソナゾイドは肝臓の Kupffer 細胞によって貪食される性質を有する。従って WR が低下する要因として、炎症による Kupffer 細胞の貪食能の低下、組織構造の破壊や小肝症による Kupffer 細胞数の減少が挙げられた。さらに類洞の狭小化によって有効類洞血流量が減少し、貪食される造影剤の量が減少した可能性も考えられた。WR は他の測定項目と比較し良好な再現性を有することから、今後の臨床応用も期待できる。

一方、実験 2 の結果から、門脈圧の上昇に伴い TTPP が短縮することが示された。よって同一個体内の TTPP の経時的変化を追うことによって、門脈圧の上昇を予測できる可能性が示唆された。

REFERENCES

1. Watson PJ. Hepatobiliary and exocrine pancreatic disorders. In: Nelson RW, Couto CG, eds. Small animal internal medicine. 5th ed. St Lois: Elsevier Mosby, 2014;501–628.
2. Hess RS, Saunders HM, Van Winkle TJ, et al. Clinical, clinicopathologic, radiographic, and ultrasonographic abnormalities in dogs with fatal acute pancreatitis: 70 cases (1986-1995). J Am Vet Med Assoc 1998;213:665–670.
3. Sontum PC. Physicochemical characteristics of Sonazoid, a new contrast agent for ultrasound imaging. Ultrasound Med Biol 2008;34:824–833.
4. Yanagisawa K, Moriyasu F, Miyahara T, et al. Phagocytosis of ultrasound contrast agent microbubbles by Kupffer cells. Ultrasound Med Biol 2007;33:318–325.
5. Watanabe R, Matsumura M, Munemasa T, et al. Mechanism of hepatic parenchyma-specific contrast of microbubble-based contrast agent for ultrasonography: Microscopic studies in rat liver. Invest Radiol 2007;42:643–651.
6. Watanabe R, Matsumura M, Chen CJ, et al. Gray-scale liver enhancement with Sonazoid (NC100100), a novel ultrasound contrast agent; detection of hepatic tumors in a rabbit model. Biol Pharm Bull 2003;26:1272–1277.
7. Hatanaka K, Kudo M, Minami Y, et al. Sonazoid-enhanced ultrasonography for diagnosis of hepatic malignancies: comparison with contrast-enhanced CT. Oncology 2008;75:42–47.

8. Kanemoto H, Ohno K, Nakashima K, et al. Characterization of canine focal liver lesions with contrast-enhanced ultrasound using a novel contrast agent-sonazoid. *Vet Radiol Ultrasound* 2009;50:188–194.
9. Nakamura K, Takagi S, Sasaki N, et al. Contrast-enhanced ultrasonography for characterization of canine focal liver lesions. *Vet Radiol Ultrasound* 2010;51:79–85.
10. Feeney DA, Anderson KL, Ziegler LE, et al. Statistical relevance of ultrasonographic criteria in the assessment of diffuse liver disease in dogs and cats. *Am J Vet Res* 2008;69:212–221.
11. Desmet VJ, Gerber M, Hoofnagle JH, et al. Classification of chronic hepatitis: diagnosis, grading and staging. *Hepatology*;1994;19:1513–1520.
12. Poynard T, Ratziu V, Benmanov Y, et al. Fibrosis in patients with chronic hepatitis C: detection and significance. *Semin Liver Dis* 2000;20:47–55.
13. Bravo AA, Sheth SG, Chopra S. Liver biopsy. *N Engl J Med* 2001;344:495–500.
14. Regev A, Berho M, Jeffers LJ, et al. Sampling error and intraobserver variation in liver biopsy in patients with chronic HCV infection. *Am J Gastroenterol* 2002;97:2614–2618.
15. Bedossa P, Dargere D, Paradis V. Sampling variability of liver fibrosis in chronic hepatitis C. *Hepatology* 2003;38:1449–1457.
16. Sarvazyan A, Hall TJ, Urban MW, et al. An overview of elastography –An emerging branch of medical imaging. *Curr Med Imaging Rev* 2011;7:255–282.

17. Albrecht T, Blomley MJ, Cosgrove DO, et al. Non-invasive diagnosis of hepatic cirrhosis by transit-time analysis of an ultrasound contrast agent. *Lancet* 1999;353:1579–1583.
18. Blomley MJ, Lim AK, Harvey CJ, et al. Liver microbubble transit time compared with histology and Child-Pugh score in diffuse liver disease: a cross sectional study. *Gut* 2003;52:1188–1193.
19. Lim AK, Taylor-Robinson SD, Patel N, et al. Hepatic vein transit times using a microbubble agent can predict disease severity non-invasively in patients with hepatitis C. *Gut* 2005;54:128–133.
20. Kim MY, Suk KT, Baik SK, et al. Hepatic vein arrival time as assessed by contrast enhanced ultrasonography is useful for the assessment of portal hypertension in compensated cirrhosis. *Hepatology* 2012;56:1053–1062.
21. Kleber G, Steudel N, Behrmann C, et al. Hepatic arterial flow volume and reserve in patients with cirrhosis: use of intra-arterial Doppler and adenosine infusion. *Gastroenterology* 1999;116:906–914.
22. Rocheleau B, Ethier C, Houle R, et al. Hepatic artery buffer response following left portal vein ligation: its role in liver tissue homeostasis. *Am J Physiol* 1999;277:G1000–G1007.
23. Leen E, Goldberg JA, Anderson J, et al. Hepatic perfusion changes in patients with liver metastases: comparison with those patients with cirrhosis. *Gut* 1993;34:554–557.
24. Lautt WW. Mechanism and role of intrinsic regulation of hepatic arterial blood flow: hepatic arterial buffer response. *Am J Physiol* 1985;249:G549–G556.

25. Sugimoto H, Kaneko T, Hirota M, et al. Earlier hepatic vein transit-time measured by contrast ultrasonography reflects intrahepatic hemodynamic changes accompanying cirrhosis. *J Hepatol* 2002;37:578–583.
26. Goto Y, Okuda K, Akasu G, et al. Noninvasive diagnosis of compensated cirrhosis using an analysis of the time intensity curve portal vein slope gradient on contrast-enhanced ultrasonography. *Surg Today* 2014;44:1496–1505.
27. Nakamura K, Sasaki N, Murakami M, et al. Contrast-enhanced ultrasonography for characterization of focal splenic lesions in dogs. *J Vet Intern Med* 2010;24:1290–1297.
28. Lim SY, Nakamura K, Morishita K, et al. Quantitative contrast-enhanced ultrasonographic assessment of naturally occurring pancreatitis in dogs. *J Vet Intern Med* 2015;29:71–78.
29. Choi SY, Jeong WC, Lee YW, et al. Contrast enhanced ultrasonography of kidney in conscious and anesthetized Beagle dogs. *J Vet Med Sci* 2016;78:239–244.
30. Zhai L, Qiu LY, Zu Y, et al. Contrast-enhanced ultrasound for quantitative assessment of portal pressure in canine liver fibrosis. *World J Gastroenterol* 2015;21:4509–4516.
31. Liu H, Liu J, Zhang Y, et al. Contrast-enhanced ultrasound and computerized tomography perfusion imaging of a liver fibrosis-early cirrhosis in dogs. *J Gastroenterol Hepatol* 2016;31:1604-1610.
32. Watanabe R, Matsumura M, Chen CJ, et al. Characterization of tumor imaging with microbubble-based ultrasound contrast agent, sonazoid, in rabbit liver. *Biol Pharm Bull* 2005;28:972–977.

33. Ilkiw JE. Other potentially useful new injectable anesthetic agents. *Vet Clin North Am Small Anim Pract* 1992;22:281–289.
34. Lim SY, Nakamura K, Morishita K, et al. Qualitative and quantitative contrast enhanced ultrasonography of the pancreas using bolus injection and continuous infusion methods in normal dogs. *J Vet Med Sci* 2013;75:1601–1607.
35. Nyman HT, Kristensen AT, Kjelgaard-Hansen M, et al. Contrast-enhanced ultrasonography in normal canine liver. Evaluation of imaging and safety parameters. *Vet Radiol Ultrasound* 2005;46:243–250.
36. Wouters PF, Van de Velde MA, Marcus MA, et al. Hemodynamic changes during induction of anesthesia with eltanolone and propofol in dogs. *Anesth Analg* 1995;81:125–131.
37. Buob S, Johnston AN, Webster CR. Portal hypertension: pathophysiology, diagnosis, and treatment. *J Vet Intern Med* 2011;25:169–186.
38. Zoli M, Magalotti D, Bianchi G, et al. Functional hepatic flow and Doppler-assessed total hepatic flow in control subjects and in patients with cirrhosis. *J Hepatol* 1995;23:129–134.
39. Ohnishi K, Chin N, Saito M, et al. Portographic opacification of hepatic veins and anomalous anastomoses between the portal and hepatic veins in cirrhosis—indication of extensive intrahepatic shunts. *Am J Gastroenterol* 1986;81:975–978.
40. Agusti AGN, Rosa J, Bosch J, et al. The lung in patients with cirrhosis. *J Hepatol* 1990;10:251–257.
41. Kontos HA, Shapiro W, Mauck HP, et al. General and regional circulatory alterations in cirrhosis of the liver. *Am J Med* 1964;37:526–535.

42. Jin W, Deng L, Zhang Q, et al. A canine portal hypertension model induced by intra-portal administration of Sephadex microsphere. *J Gastroenterol Hepatol* 2010;25:778–785.
43. Jaffe V, Alexander B, Mathie RT. Intrahepatic portal occlusion by microspheres: a new model of portal hypertension in the rat. *Gut* 1994;35:815–818.
44. Li X, Benjamin IS, Naftalin R, et al. Location and function of intrahepatic shunts in anaesthetised rats. *Gut* 2003;52:1339–1346.
45. Ridolfi F, Abbattista T, Busilacchi P, et al. Contrast-enhanced ultrasound evaluation of hepatic microvascular changes in liver diseases. *World J Gastroenterol* 2012;18:5225–5230.
46. Stockham SL, Scott MA. Liver function. In: Stockham SL, Scott MA eds. *Fundamentals of veterinary clinical pathology*. 2nd ed. Ames, Iowa: Blackwell Publishing, 2008;675–706.
47. Ishibashi H, Maruyama H, Takahashi M, et al. Assessment of hepatic fibrosis by analysis of the dynamic behaviour of microbubbles during contrast ultrasonography. *Liver Int* 2010;30:1355–1363.
48. Tang A, Kim TK, Heathcote J, et al. Does hepatic vein transit time performed with contrast-enhanced ultrasound predict the severity of hepatic fibrosis? *Ultrasound Med Biol* 2011;37:1963–1969.
49. Blomley MJK, Albrecht T, Cosgrove DO, et al. Liver vascular transit time analysed with dynamic hepatic venography with bolus injections of an US contrast agent: early experience in seven patients with metastases. *Radiology* 1998;209:862–866.

50. Tsuneyama K, Ohba K, Zen Y, et al. A comparative histological and morphometric study of vascular changes in idiopathic portal hypertension and alcohol fibrosis/cirrhosis. *Histopathology* 2003;43:55–61.
51. Webster CRL. Clinical signs, and physical findings in hepatobiliary disease. In: Ettinger SJ, Feldman EC, eds. *Textbook of veterinary internal medicine*. 7th ed. St Louis: Saunders Elsevier, 2010;1612–1625.
52. Adeva MM, Souto G, Blanco N, et al. Ammonium metabolism in humans. *Metabolism* 2012;209:1495–1511.
53. Council for International Organizations of Medical Sciences/ International Council for Laboratory Animal Science (CIOMS/ ICLAS) website. International guiding principles for biomedical research involving animals. Available at: www.cioms.ch/index.php/12-newsflash/326-cioms-and-iclas-release-the-new-international-guiding-principles-for-biomedical-research-involving-animals. Accessed Mar 3, 2015.
54. Morishita K, Hiramoto A, Osuga T, et al. Contrast-enhanced ultrasonography of the hepatic vein in normal dogs. *J Vet Med Sci* 2016;78:1753–1758.
55. Morishita K, Hiramoto A, Osuga T, et al. Preliminary assessment of contrast-enhanced ultrasonography of the hepatic vein for detection of hemodynamic changes associated with experimentally induced portal hypertension in dogs. *Am J Vet Res* (in press).
56. Kraun MB, Nelson LL, Hauptman JG, et al. Analysis of the relationship of extrahepatic portosystemic shunt morphology with clinical variables in dogs: 53 cases (2009-2012). *J Am Vet Med Assoc* 2014;245:540–549.

57. Bertolini G. Acquired portal collateral circulation in the dog and cat. *Vet Radiol Ultrasound* 2010;51:25–33.
58. Toft KG, Hustvedt SO, Hals PA, et al. Disposition of perfluorobutane in rats after intravenous injection of Sonazoid. *Ultrasound Med Biol* 2006;32:107–114.
59. Liu GJ, Ji Q, Moriyasu F, et al. Value of contrast-enhanced ultrasound using perflubutane microbubbles for diagnosing liver fibrosis and cirrhosis in rats. *Ultrasound Med Biol* 2013;39:2158–2165.
60. Iijima H, Moriyasu F, Tsuchiya K, et al. Decrease in accumulation of ultrasound contrast microbubbles in non-alcoholic steatohepatitis. *Hepatol Res* 2007;37:722–730.
61. Yoshikawa S, Iijima H, Saito M, et al. Crucial role of impaired Kupffer cell phagocytosis on the decreased Sonazoid-enhanced echogenicity in a liver of a nonalcoholic steatohepatitis rat model. *Hepatol Res* 2010;40:823–831.
62. Tsujimoto T, Kawaratani H, Kitazawa T, et al. Decreased phagocytic activity of Kupffer cells in a rat nonalcoholic steatohepatitis model. *World J Gastroenterol* 2008;14:6036–6043.

ACKNOWLEDGEMENTS

The PhD study is not one that can be achieved alone. Along the way, countless people have supported and encouraged me.

First, I would like to show my greatest appreciation to my supervisor, Dr. Mitsuyoshi Takiguchi (Graduate School of Veterinary Medicine, Hokkaido University) for giving me the opportunities to achieve my goals and aspirations, and for his constant encouragement, support, and guidance.

I wish to also thank Drs. Mutsumi Inaba (Graduate School of Veterinary Medicine, Hokkaido University), Satoshi Takagi (Graduate School of Veterinary Medicine, Hokkaido University), and Hiroshi Ohta (Graduate School of Veterinary Medicine, Hokkaido University) for their time and effort to provide priceless advice and critical comments into making this thesis a better one.

I am also greatly indebted to my senior, Dr. Kensuke Nakamura (Graduate School of Veterinary Medicine, Hokkaido University) for his insightful comments and supports. Without his guidance and persistent help, this thesis would not have been possible.

I also wish to thank Drs. Masahiro Yamasaki (Faculty of Agriculture, Iwate University), Yuki Hoshino (Graduate School of Veterinary Medicine, Hokkaido University), Takaharu Itami (Graduate School of Veterinary Medicine, Hokkaido University), Kiwamu Hanazono (Graduate School of Veterinary Medicine, Hokkaido University), and Noboru Sasaki (Graduate School of Veterinary Medicine, Hokkaido University) for their constant support and assistance. My gratitude

also extends to my students and interns, especially Akira Hiramoto, Asuka Michishita, Tastuyuki Osuga, and Lim Sue Yee for their great help.

I would like to express my gratitude to all sweet dogs; Gabu, Pero, Yuzu, Kosho, Iyo, Natsu, Uzura, Mayuge, and Vera for their contributions to my PhD study.

My utmost gratitude goes to my family and to my steady who always pray for my success.

Last but not least, to Tetsuya Shimoda (Sanyo Animal Medical Center), who always believe in my potential.