



HOKKAIDO UNIVERSITY

Title	Mycobacterium orygis-Associated Tuberculosis in Free-Ranging Rhinoceros, Nepal, 2015
Author(s)	Thapa, Jeewan; Paudel, Sarad; Sadaula, Amir et al.
Citation	Emerging Infectious Diseases, 22(3), 570-572 https://doi.org/10.3201/eid2203.151929
Issue Date	2016-03
Doc URL	https://hdl.handle.net/2115/68540
Type	journal article
File Information	15-1929-techapp1.pdf, Technical Appendix



Tuberculosis Caused by *Mycobacterium orygis* in Free-Ranging Rhinoceros, Nepal, 2015

Technical Appendix



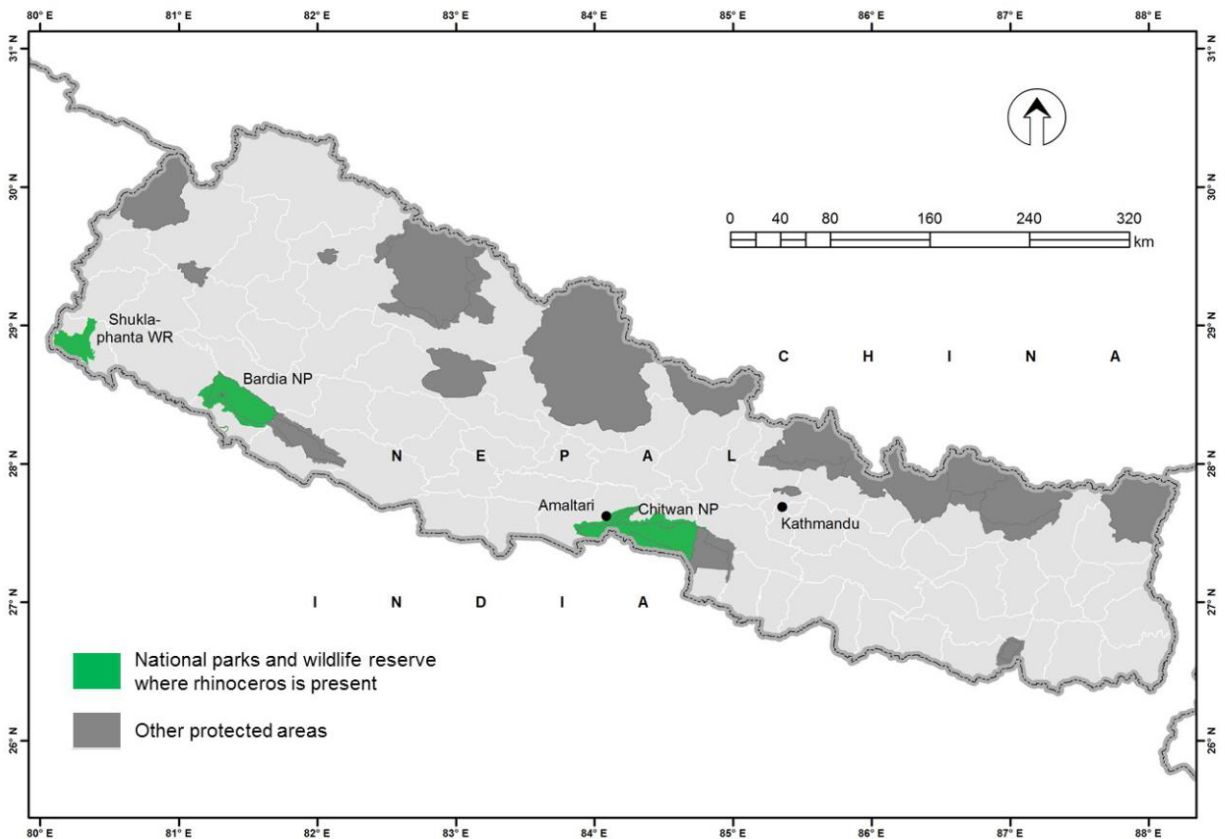

Technical Appendix Figure 1. Location of Amaltari in Chitwan National Park from where rhinoceros was found dead. Kathmandu is place of captive facility from where *Mycobacterium orygis* was reported from wild animals.



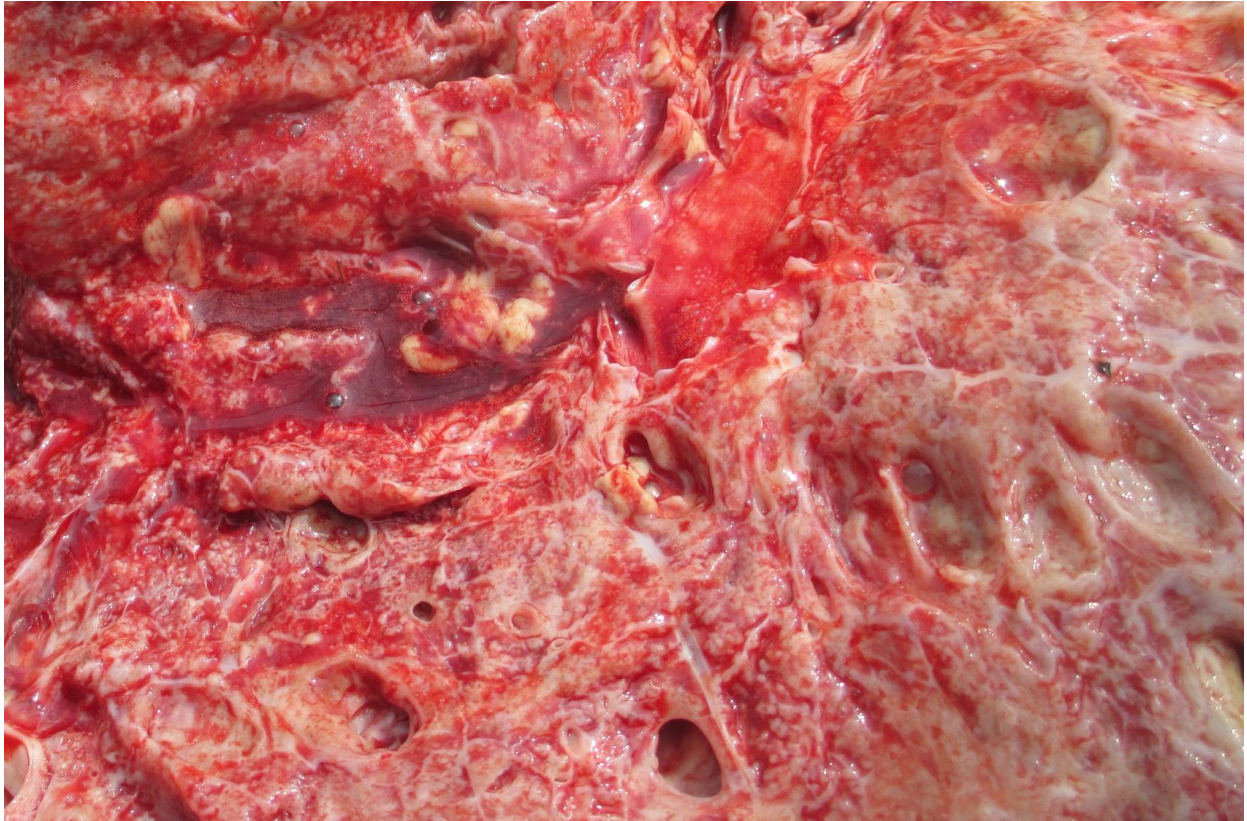

Technical Appendix Figure 2. Granulomatous tuberculosis lesion with caseous mass in lungs.