HOKKAIDO UNIVERSITY

Title	Visceral lymphomas due to co-infection of Marek's disease virus- avian leukosis virus A-E in Japanese silkie fowl
Author(s)	Haridy, Mohie; Goryo, Masanobu; El-Neweshy, Mahmoud et al.
Citation	Japanese Journal of Veterinary Research, 67(1), 41-50
Issue Date	2019-02
DOI	https://doi.org/10.14943/jjvr.67.1.41
Doc URL	https://hdl.handle.net/2115/72732
Type	departmental bulletin paper
File Information	041-050 Tokuma Yanai.pdf

Hokkaido University Collection of Scholarly and Academic Papers : HUSCAP

Japanese Journal of Veterinary Research 67(1): 41–50, 2019

JJVR

REGULAR PAPER Clinical Case Report

Visceral lymphomas due to co-infection of Marek's disease virus- avian leukosis virus A–E in Japanese silkie fowl

Mohie Haridy[1,*], Masanobu Goryo[2], Mahmoud El-Neweshy[3] and Tokuma Yanai[4,*]

[1] Department of Pathology and Clinical Pathology, Faculty of Veterinary Medicine, South Valley University, Qena 83523, Egypt
[2] Department of Veterinary Medicine, Faculty of Agriculture, Iwate University, 3–18–8 Ueda, Iwate 020–8550, Japan
[3] Department of Pathology, Faculty of Veterinary Medicine, Alexandria University, Egypt
[4] Department of Pathogenetic Veterinary Sciences, United Graduate School of Veterinary Sciences, Gifu University, 1–1 Yanagido, Gifu 501–1193, Japan

Received for publication, March 23, 2018; accepted, July 9, 2018

Abstract

Increased mortality was noticed in an 8-month-old farm of white silkie fowl (*Gallus gallus domesticus*) during March 2013. Three birds were necropsied and investigated to determine the etiology. Splenomegaly, hepatomegaly, and enlarged kidneys, testes, and pancreas were observed. Surface mottling or white-tan nodules (5–10 mm) were observed on parenchymatous organs. Peritoneal thickening was noticed in two cases. Lymphomatous lesions comprising diffusely proliferating small-to-medium lymphocytes and large lymophoblasts in some areas and multicentric foci of large lymphoblastic cells almost of the same size were observed in most of the visceral organs in all three birds including spleen, liver, kidneys, heart, lungs, testes, and ovaries. Immunolabeling with Marek's disease virus (MDV) pp38 antibody identified the pp38 antigen in lymphocytes within splenic lymphomatous foci. The lymphomatous foci in spleen, liver, lungs, kidneys, and intestine were positive for CD3 (T-cell marker), and negative for CD20 (B-cell marker) and Pax5 (B-cell transcription factor). PCR amplification of the 132 base pair tandem repeat (BamH1-H, D fragments) of MDV and gp85-env gene of avian leucosis virus subgroups A–E (ALV A–E) in formalin-fixed paraffin-embedded tissues of lymphomas in all three birds yielded 434 and 300 bp amplicons, respectively. Visceral lymphomas due to MDV-ALV A–E co-infection are reported for the first time in Japanese silkie fowl.

Key Words: Marek's disease, MDV, ALV, Japanese silkie, Lymphoma, IHC, pp38, CD3, BamH1-H, gp85-env.

*Corresponding author:
Tokuma Yanai, Department of Pathogenetic Veterinary Sciences, United Graduate School of Veterinary Sciences, Gifu University, 1–1 Yanagido, Gifu 501–1193, Japan
Phone & Fax: 81–58–293–2959. E-mail: yanai@gifu-u.ac.jp
Mohie Haridy, Department of Pathology and Clinical Pathology, Faculty of Veterinary Medicine, South Valley University, Qena 83523, Egypt
Phone & Fax: 81–58–293–2959. E-mail: mohieharidy@svu.edu.eg
doi: 10.14943/jjvr.67.1.41

Introduction

Marek's disease (MD) is a lymphoproliferative disease of chickens caused by the Marek's disease virus (MDV), or Gallid Alphaherpesvirus 2 (GaHV2); this cell-associated oncogenic serotype 1 is a member of genus *Mardivirus* within the family Herpesviridae, subfamily Alphaherpesvirinae[32]. There are three MDV serotypes, GaHV-2 or MDV serotype 1 (MDV-1), GaHV-3 or MDV-2, and *Meleagrid herpesvirus 1* or MDV-3 (herpesvirus of turkeys)[32]. Administration of live vaccines currently protect against MD, but MDV-1 become more virulent[38], as several MD cases have been reported in vaccinated farms[13,15]. MDV-1 infection has been reported in several *Galliformes* genera; domestic chickens are the most important natural host[7]. All chicken breeds and species, including game fowl, native breeds, and jungle fowl, are susceptible to MDV infection and tumor development. Quail, turkey, and pheasant are also susceptible to viral infection and disease[32]. Ducks, geese, sparrows, partridge, pigeons, and peafowl[2,7,18] are likely resistant to infection, but notably, ducks inoculated with MDV developed antibodies[2]. Recently, MD was reported in a white-fronted goose (*Anser albifrons*) that migrated from Russia to Hokkaido, Japan[23]. The MDV-1 genome was later found in goose and duck feather tips throughout Hokkaido, but it was not detected in other wild waterfowl[24]. MDV (JS-1, JS-2 and JS-3) has been isolated from black and red face Japanese silkies (*Gallus gallus*). Gross MD lesions was not developed when the virus was inoculated into WSU-VS chickens; a highly MD-susceptible experimental line of White Leghorn, but minimal lymphocytic infiltration of C-type MD lesions; characterized by light infiltration by plasma cells and small lymphocytes, was observed in nerves[7].

Avian leukosis viruses (ALVs) are a group of oncogenetic retroviruses that cause leukosis / sarcoma neoplasia and production problems in chickens[25]. ALVs are the most common avian retroviruses in the field. ALV was classified into six subgroups (A–E and J) in chickens according to their host range, antibody neutralization and receptor interference[25]. Subgroups A and B viruses induce lymphoid leukosis. Subgroups C and D have rarely been reported in the field[31]. Subgroup E is an endogenous leukosis virus with no pathogenicity[8]. Subgroup J (ALV-J) was first reported in the UK[28] and recently a link between ALV-J and myeloid leukosis and other tumors in meat-type and layer-type chickens has been illustrated[6,39]. In the present case series, an outbreak of MD lymphoma was detected in the visceral organs of Japanese silkie fowl, and the pathological, immunohistochemical, and molecular findings are described.

Materials and methods

Case history: At an 8-month-old farm comprising 800 white silkie fowl (*Gallus gallus domesticus*), mortality increased during March 2013. Three dead birds were sent to the laboratory of Veterinary Pathology, Gifu University for necropsy and further etiologic investigation. No vaccination protocol against MDV was applied to the farm before the incidence of mortalities.

Histopathological Examinations: Sections of lung, intestine, liver, heart, spleen, kidney, proventriculus, and gizzard from the 3 birds were fixed in 10% formalin solution, processed routinely, and embedded in paraffin wax. Sections 2–4 μm thick were cut and stained with either hematoxylin and eosin (HE) stain or immunohistochemistry.

Immunohistochemistry: Paraffin-embedded sections of spleen, liver, and kidney from the birds were submitted to Iwate University for MDV-1 immunohistochemical staining. The avidin-biotin peroxidase complex (ABC) method for immunoperoxidase staining was performed to detect pp38 antigen. Antigen was retrieved using ImmuneActive Retrieval Solution at 121°C for

Table 1. Primers used for detection of MDV, REV and ALV

	Primers	Size	
MDV	F:5'TACTTCCTATATAGATTG AGA CGT 3' R: 5'GAGATCCTCGTAAGGTGTAATATA 3'	434 bp/BamH1-H2 gene	(Bradley *et al.*, 1989)
REV (SNV-LTR)	F: AATGGTTGTAAAGGGCAGAT R: CTCCTCTCACTGCCAATCT	200 bp/REV-LTR	(Kim *et al.*, 2011)
ALV-A-E	H5(F): GGATGAGGTGACTAAGAAAG AD1(R): GGGAGGTGGCTGACTGTGT	295–326 bp	(Smith *et al.*, 1998)
ALV-J	H5-GGATGAGGTGACTAAGAAAG R11-TGGGGGTGGGAAGGGAGGGT	445/upstream of the pol region to gp85	(Silva *et al.*, 2000)

15 minutes. An MDV-1-specific mouse monoclonal antibody H19 (pp38) (kindly provided by Dr. Lucy Lee, ADOL, East Lansing, MI) was applied at a 1 : 1,000 concentration for 10 minutes. Sections were counterstained with hematoxylin. Paraffin sections of known MDV-1 positive tissues (skin) were included as a positive control; to generate a negative control, the primary antibody was replaced with buffer. Separate paraffin-embedded spleen, liver, lung, small intestine, and heart sections were immunostained separately using rabbit whole antiserum with reactivity to human T cell CD3 peptide (Sigma-Aldrich, USA) diluted 1 : 200 using Dako Real™ Antibody Diluent Buffer (Dakocytomation, Dako, Glostrup, Denmark), CD20 (rabbit polyclonal, prediluted; Acris Antibodies, Inc., San Diego, CA, USA) and Pax5 (rabbit polyclonal, prediluted; Abcam, Cambridge, MA, USA)[4,37]. The anti-human antibodies have tested cross-reactivity to chicken molecules. Other specific anti-chicken antibodies required frozen tissues that were not available in the present cases. Antigen was retrieved by steaming the specimens in antigen retrieval solution (Dako, Glostrup, Denmark) for 15 minutes at 121°C. The specimens were then immunolabeled using the Dako REAL Envision Detection System Peroxidase/DAB+, Rabbit detection system (Dako, Glostrup, Denmark) according to the manufacturer's instructions.

DNA extraction: DNA was extracted from the formalin-fixed paraffin embedded (FFPE) lymphoma specimens isolated obtained from various organs including spleen, liver, kidney, and ovary using a QIAamp DNA FFPE Tissue Kit (Qiagen, Hilden, Germany) according to the manufacturer's protocol. The paraffin was removed from the 5 tissue sections (5-μm thick) using xylene, and the resulting tissue pellets were washed with 1 mL of 100% ethanol. The micro-centrifuge tubes were left open at room temperature for 30 minutes, which allowed the residual ethanol to evaporate. The specimens were re-suspended in animal tissue lysis buffer (180 μL) and proteinase K (20 μL), mixed by vortexing, and incubated overnight at 56°C to allow complete tissue digestion. The digested mixture was loaded into the elution column, washed twice with buffer, and the DNA was isolated using elution buffer. The eluted DNA was stored at −20°C until use.

PCR detection of MDV, reticuloendotheliosis virus (REV) and ALV Subgroups A to E: The PCR was based on a primer flanking 132 bp repeat sequence located within the BamH1-H fragment in MDV-1 DNA[10], REV-LTR[19], H5/R11[33] amplifying the *env* gene of ALV-J and H5/AD1 for detection of ALV subgroups A–E[34] (Table 1). PCR was performed at a 50 μL final reaction volume in thin-walled capped PCR tubes containing 2 μL of template DNA, 5 μL of PCR buffer (TaKaRa Ex Taq™ Polymerase kit), 25 mM MgCl2, 4 μL of dNTPs, 1 μL of each primer (Sigma-Aldrich, USA), and 1 U Taq DNA polymerase (TaKaRa Ex Taq™ Polymerase kit, Tokyo, Japan). PCR was performed in a thermal cycler (Takara Bio Inc., Shiga,

Table 2. PCR conditions used for amplification of MDV, REV and ALV

Step	MDV-(BamH1-H2)			REV-(SNV-LTR)			ALV-J-(H5/R11)			ALV-A-E (H5-AD1)		
	°C	Time	No. of cycles	°C	Time	No. of cycles	°C	Time	No. of cycles	°C	Time	No. of cycles
Initial denaturation	94°C	1 min	1	95°C	3 min	1	95°C	3 min	1	94°C	4 min	1
Denaturation	91°C	1 min	31	95°C	40 sec	36	95°C	1 min	29	94°C	1 min	30
Anneling	55°C	10 sec		57°C	40 sec		57°C	1 min		58°C	1 min	
Extension	72°C	1 min		72°C	30 sec		72°C	30 sec		72°C	150 sec	
Post-PCR extension	72°C	10 min	1	72°C	8 min	1	72°C	5 min	1	72°C	10 min	1
Post-run	4°C			4°C			4°C			4°C		

Japan) and PCR conditions are demonstrated in Table 2. After the amplification, 5 μL of the reaction mixture was electrophoresed in a 2% agarose gel, stained with ethidium bromide, and visualized using a Gel documentation system (SynGene, Gene Genius Bio Imaging System, UK).

Results

Cases history and clinical signs

An 8-month-old farm of 800 white silkie fowls (*Gallus gallus domesticus*) showed increased mortality during March 2013. The deceased birds were emaciated with soft droppings. The morbidity and mortality rates were 32% and 31%, respectively.

Gross pathology

In case No. 1, the pancreas and testis were enlarged (Fig. 1a), and the peritoneum was thickened, dark, and contained minute foci. In case No. 2, the liver was enlarged, had rounded borders, and appeared mottled (Fig. 1b). White-tan nodules were present on the hepatic parietal surface. Splenomegaly with surface mottling was observed (Fig. 1c), as well as renal and testicular enlargement. Misshapen ova, ovarian distortion, and oviduct atrophy were observed in Case No. 3. Moreover, splenomegaly and hepatomegaly with variably sized (5 mm–10 mm) multiple raised gray-white surface nodules were present (Fig. 1d). The peritoneum was thickened in 2 cases.

Histopathology

Lymphomatous lesions were observed in most of the visceral organs of all three cases including the spleen, liver, kidneys, heart, lungs, testes, and ovaries. The cellular infiltrates comprised diffusely proliferating small-to-medium lymphocytes and large lymphoblasts (Fig. 2a). The tumor cellular composition was similar in different organs and tissues. The visceral neoplastic lesions were categorized microscopically into three grades by two pathologists independently as follows: Mild: normal organ architecture mostly intact, with two to three small lymphoid foci per section primarily comprising lymphocytes; Moderate: neoplastic lymphoid cell proliferation and a higher number and size of lymphoid foci with two or more foci potentially coalescing into large areas of destruction; and Severe: massive cellular infiltration, numerous mitotic figures, cellular pleomorphism, and nuclear hyperchromasia, along with grossly visibly white neoplastic foci of varying sizes from minute to massive. The distribution of these lesion categories in the three cases is summarized in Table 3.

The spleen contained extensive lymphomatous infiltration in the periarterial, periellipsoidal lymphoid sheathes, and perivenular tissue, leaving a compressed red pulp (Fig. 2b). In the liver, lymphomatous infiltration was present

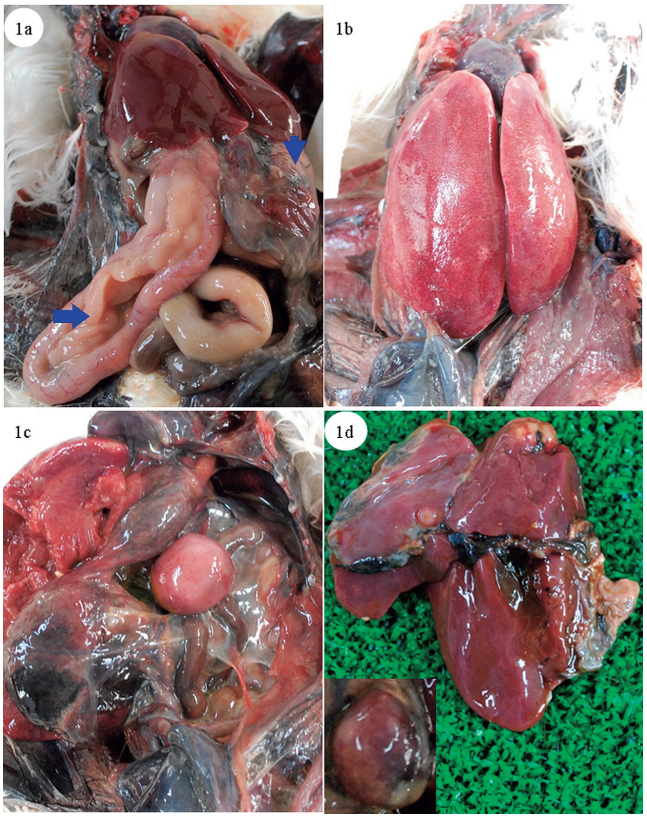

Fig. 1. Gross lesions of spontaneous visceral lymphomas in Japanese silkie fowls; 1a: Enlargement of pancreas (thick arrow) and thickening of the peritoneum (thin arrow) was observed in case No. 1. 1b: Hepatomegaly and (1c) splenomegaly with mottled surfaces were observed in case No. 2. 1d: Hepatomegaly and splenomegaly (inset) with grayish white nodules of varied sizes (5 mm–10 mm) was observed in case No. 3.

within the portal triads and greatly coalesced with neighboring nodules to form extensive lymphoma lesions (Fig. 2c). Although most of neoplastic foci composed of varied size lymphoid cells, there was clonal proliferation of almost equal-sized lymphoblasts similar to ALV lymphoma in some foci. Lymphomatous foci consisted of aggregates of large lymphoid cells (lymphoblasts) that are similar in size and early developmental stage with poorly defined basophilic cytoplasmic and vesicular nuclei with marginated chromatin and conspicuous acidophilic nucleoli (Fig. 2d). Significant lymphomatous tissue was present in the pancreas of case No. 1. The acini were dispersed by the massive lymphoblastic infiltration (Fig. 2d). Minute lymphocytic foci were observed in the pericardium. The tertiary respiratory bronchioles were thickened, and extensive lymphomatous infiltration obliterated the airway in 2 birds. Multifocal lymphomatous renal infiltration was observed in all three birds. In the gastrointestinal tract, extensive lymphomatous tissue was observed throughout the entire intestinal wall, proventricular glands, and the muscular and glandular stomach serosa. The ovary and testis were infiltrated by lymphomatous tissue in one bird each. The bursa of Fabricius contained interfollicular lymphocytic infiltration in one bird, while the structure was normal in the other 2 birds.

Immunohistochemistry

Phosphoprotein 38 (pp38) antigen of MDV-1 was present within the lymphocytes of splenic lymphomatous foci (Fig. 3a) and in a few cells within the hepatic lymphoid foci. Feather follicles from chickens inoculated with Md/5 strain of MDV-1 were positively stained with pp38

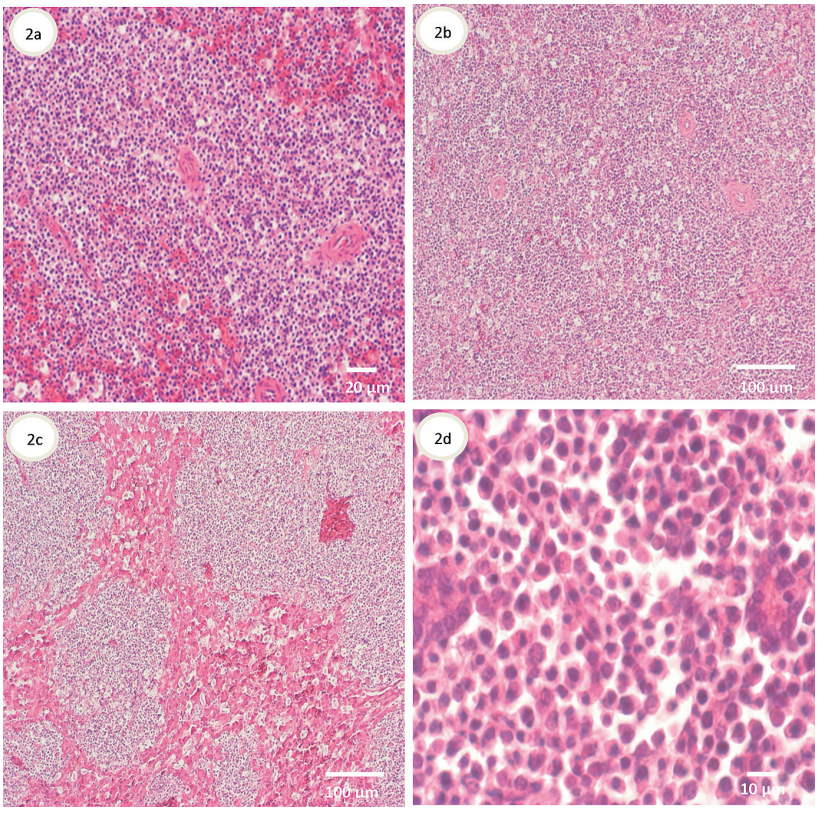

Fig. 2. Histopathological lesions of spontaneous visceral lymphomas in Japanese silkie fowls; 2a: Lymphomatous lesions composed of diffusely proliferating small-to- medium lymphocytes and large lymphoblast in spleen (case 2), HE. 2b: Extensive lymphomatous infiltrations in the periarterial and periellipsoidal lymphoid sheathes and perivenular tissue leaving a compressed narrow red pulp (case 3), HE. 2c: Multifocal lymphomatous infiltration in hepatic tissue and portal triad that coalesced with neighboring nodule forming extensive area of lymphomas (case 2), HE. 2d: Severe lymphomatous infiltration in pancreas dispersing pancreatic acini (case 1), HE.

Table 3. The distribution of lymphomatous lesions in the cases of Japanese silkie fowls

Case No. (sex)	Liver	Spleen	Heart	lungs	kidneys	Proventriculus	Gizzard	Intestine/ serosa	pancreas	Ovaries/ testis	Brain
1 (♂)	++	++	+	+++	+++	+++	++	+++	+++	+++	−
2 (♂)	+++	+++	+	++	+++	++	++	+++	−	−	nd
3 (♀)	+++	++	+	+	++	+	++	+++	++	++	nd

+, mild; ++, moderate; +++, severe; nd, not done.

antibodies and served as control positive (Fig. 3b). The lymphocytes contained in lymphomatous foci within the spleen, liver, lungs, kidneys, and intestine were positively stained with CD3 antibody in all affected fowls (Fig. 3c). In contrast, the staining with B-cell markers, CD20 and Pax5, were negative in the lymphomatous tissues (Fig. 3d).

Polymerase chain reaction

The PCR amplification of the 132 base pair tandem repeat (BamH1-H, D fragments) of MDV-1 produced amplicons of the expected size (434 bp), which were isolated from lymphoma-containing FFPE splenic, hepatic and renal tissues in all three birds (Fig. 4a). Amplification of the gp85-env gene of ALV A–E in FFPE splenic, hepatic and renal lymphomas in all three birds yielded ~ 300 bp amplicons (Fig. 4b). Ovaries of

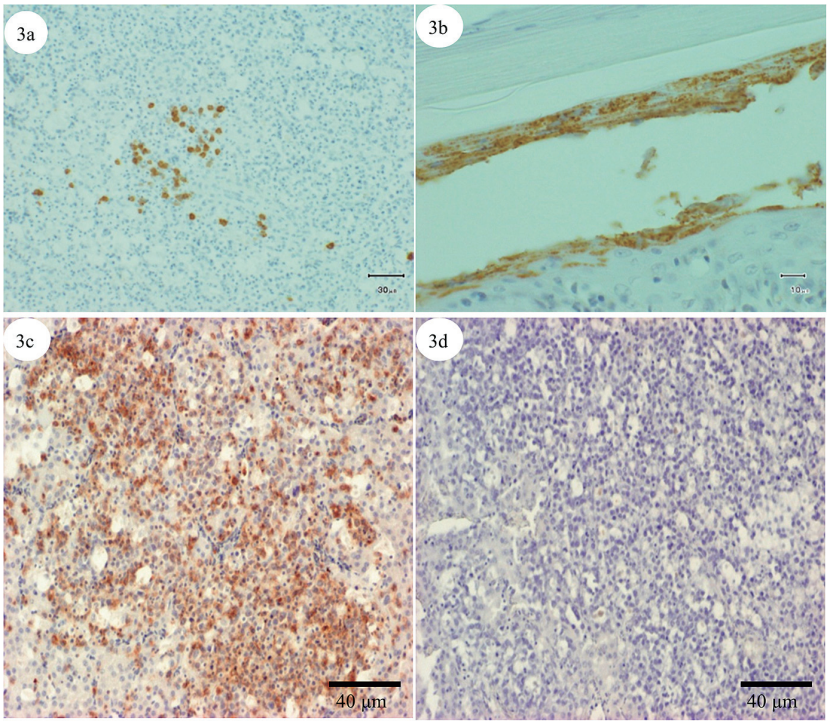

Fig. 3. 3a. Immunolabeling with an antibody for the pp38 protein of MDV-1 detected pp38 antigen in lymphocytes of lymphomatous foci in spleen. ABC immunoperoxidase technique, counterstain Mayer's hematoxylin. **3b: Positive control of feather follicle from chickens inoculated with Md/5 strain of MDV-1.** ABC immunoperoxidase technique, counterstain Mayer's hematoxylin. **3c: Lymphomatous foci of liver were CD3 positive. 3d: Lymphomatous foci of liver were CD20 negative.** LSABC immunoperoxidase technique, counterstain Mayer's hematoxylin.

chicken 3 were also positive for MDV-1 and ALV A–E. Amplification of REV-LTR gene for detection of REV and H5/R11 for detection of the env gene of ALV-J failed to yield any bands specific for these viruses.

Discussion

The gross lesions and histological features in the present cases were consistent with lymphoma. The positive immunostaining of the neoplastic cells by anti-human CD3 T-cell antibodies and MDV pp38 positivity supported the diagnosis of MD. Moreover, amplification of the 434 bp region within the MDV BamH/H gene confirmed the MD diagnosis. Although a negative immunostaining of B-lymphocytes with B-cell human markers, the histopathological findings of clonal foci (homogenous population) of lymphoblast and amplification of gp85-env gene specific for exogenous ALV subgroups A–E in lymphoma confirmed the co-infection of birds with MDV-1 and ALV A–E. The Japanese Silkie (Ukokkei) was introduced from China or India early in the 17th century; the modern Silkie breeds are thought to have been established in China and Japan[29]. MDV-1 has not been isolated from the Japanese silkie, however apathogenic MDV-2 isolates resembling the HN strain were isolated from captive Japanese silkies, red jungle fowl, and Ceylon jungle fowl[7]. Lymphomas involving mainly the skin have been reported in farms of Chinese silkies due to MDV-1[20]. In the present report, no vaccination protocol against MDV-1 was applied to the farm before the incidence of MDV-1-ALV A–E coinfection. The yard of the farm is completely isolated from surrounding environment; therefore the source of infection could not be confirmed. Previous reports

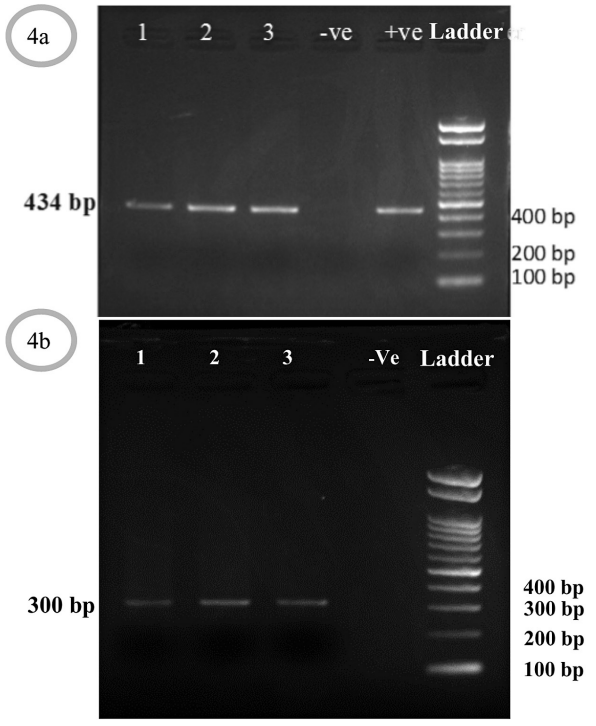

Fig. 4. 4a. Amplification of the 132 base pair tandem repeat (BamH1-H, D fragments) in FFPE tissues containing lymphomas in the 3 birds yield amplicons of 434 bp. 4b. Amplification of the gp85-env gene in FFPE lymphomas in all three birds yielded ~ 300 bp amplicons.

of ALV and REV contamination to MDV[1,40], fowl pox[11], yellow fever[16], measles, mumps and rubella[17] vaccines have been existed. In the current cases no protocol for MDV vaccination was applied.

Visceral lymphoid tumors in birds 16 weeks or older lacking neoplastic involvement of the bursa of Fabricius indicates MDV-1 and/or REV infection. Moreover, a mixed population of small to large lymphocytes, lymphoblasts, plasma cells, and macrophages are typically found in MD tumors and affected nerves[32]. MD tumor lesions comprise pleomorphic lymphoid cells that predominately express CD4/CD8 markers and minimally express IgM or B-cell markers, if at all[14,32]. Other nodular lesions were observed on liver and it consisted of aggregates of large lymphoid cells (lymphoblasts) that are similar in size and early developmental stage with poorly defined basophilic cytoplasmic and vesicular nuclei with marginated chromatin and conspicuous acidophilic nucleoli. These lymphoblastic lesions are similar to findings of lymphoid leukosis[25]. In the present study, frozen tissues were not available to perform CD4/CD8, CD79a immunostaining. Therefore, immunohistochemistry was performed on the FFPE tissues using an anti-human CD3 antibody and anti-CD20 and anti-Pax5 rabbit polyclonal antibodies which were previously used to immunostain T and B cells in wild birds, respectively[4,27,37]. Most of lymphomatous cells were T-lymphocytes with no or minimal B-lymphocytes. The antibodies used for CD20 and Pax5 may not cross react with avian molecules[37]. In the present study, anti-pp38 MDV-1 was positively immunostained in some neoplastic cells within splenic lymphoma lesions[26]. Molecular detection of MDV-1 DNA in tumors, especially neoplastic nodules consistent with gross and histopathological characteristics, is sufficient for MD diagnosis[10]. Amplification of the MDV-1 132 base pair tandem repeat (BamH1-H, D fragments) produced the expected amplicons (434bp) in FFPE tissues containing lymphomas. This gene has been amplified from whole virus culture or feather tips for MDV-1 diagnosis, but it has not yet been amplified from FFPE tissue[9,10]. The association of MDV-1 with tumor cells is confirmatory. Similarly, the histopathological findings of lymphoid foci with large lymphoblast with marginated chromatin nuclei and amplification of gp85-env gene of ALV A–E at ~ 300 bp amplicon in lymphoma confirmed the co-infection of birds with MDV-1 and ALV- A–E[41].

Formaldehyde tissue fixation leads to tissue cross-linking, which causes the DNA and RNA to fragment and decrease in quality[22]. The DNA and RNA extraction methods from FFPE tissues requires several modification to optimize nucleic acid yield and size; despite this, PCR amplification of products above 300–400 bp remains limited[12,22]. In the present study, PCR efficiently amplified the 434 bp product, possibly due to the short storage duration of the specimens, as our laboratory regularly processes samples within

nearly one week following necropsy. Recently, MDV-1 and REV were diagnosed molecularly from FFPE tissues by targeting the pp38 and LTR genes, respectively, producing amplicons smaller than 250 bp[5]. Avian and human viral detection from FFPE tissues has been increasingly implemented[21,30,35,36]. PCR of FFPE tissues in addition to conventional methods such as necropsy, histopathology, and immunohistochemistry is appropriate for diagnosis of avian viral infections.

References

1) Barbosa T, Zavala G, Cheng S. Molecular characterization of three recombinant isolates of avian leukosis virus obtained from contaminated Marek's disease vaccines. Avian Dis 52, 245–252, 2008
2) Baxendale W. Preliminary observations on Marek's disease in ducks and other avian species. Vet Rec 85, 341–342, 1969
3) Bradley G, Hayashi M, Lancz G, Tanaka A, Nonoyama M. Structure of the Marek's disease virus BamHI-H gene family: genes of putative importance for tumor induction. J Virol 63, 2534–2542, 1989
4) Brojer C, Agren EO, Uhlhorn H, Bernodt K, Jansson DS, Gavier-Widen D. Characterization of encephalitis in wild birds naturally infected by highly pathogenic avian influenza H5N1. Avian Dis 56, 144–152, 2012
5) Cao W, Mays J, Dunn J, Fulton R, Silva R, Fadly A. Use of polymerase chain reaction in detection of Marek's disease and reticuloendotheliosis viruses in formalin-fixed, paraffin-embedded tumorous tissues. Avian Dis 57, 785–789, 2013
6) Cheng Z, Liu J, Cui Z, Zhang L. Tumors associated with avian leukosis virus subgroup J in layer hens during 2007 to 2009 in China. J Vet Med Sci 72, 1027–1033, 2010
7) Cho BR, Kenzy SG. Virologic and serologic studies of zoo birds for Marek's disease virus infection. Infect Immun 11, 809–814, 1975
8) Crittenden L. Retroviral elements in the genome of the chicken: implications for poultry genetics and breeding. Crit Rev Poult Biol 3, 73–109, 1991
9) Davidson I, Borenshtain R. The feather tips of commercial chickens are a favorable source of DNA for the amplification of Marek's disease virus and avian leukosis virus, subgroup J. Avian Pathol 31, 237–240, 2002
10) Davidson I, Borovskaya A, Perl S, Malkinson M. Use of the polymerase chain reaction for the diagnosis of natural infection of chickens and turkeys with Marek's disease virus and reticuloendotheliosis virus. Avian Pathol 24, 69–94, 1995
11) Fadly A, Witter R, Smith E, Silva R, Reed W, Hoerr F, Putnam M. An outbreak of lymphomas in commercial broiler breeder chickens vaccinated with a fowlpox vaccine contaminated with reticuloendotheliosis virus. Avian Pathol 25, 35–47, 1996
12) Godfrey TE, Kim SH, Chavira M, Ruff DW, Warren RS, Gray JW, Jensen RH. Quantitative mRNA expression analysis from formalin-fixed, paraffin-embedded tissues using 5' nuclease quantitative reverse transcription-polymerase chain reaction. J Mol Diagn 2, 84–91, 2000
13) Gong Z, Zhang L, Wang J, Chen L, Shan H, Wang Z, Ma H. Isolation and analysis of a very virulent Marek's disease virus strain in China. Virol J 10, 155, 2013
14) Haridy M, Goryo M, Sasaki J, Okada K. Pathological and immunohistochemical study of chickens with co-infection of Marek's disease virus and chicken anaemia virus. Avian Pathol 38, 469–483, 2009
15) Hassanin O, Abdallah F, El-Araby IE. Molecular characterization and phylogenetic analysis of Marek's disease virus from clinical cases of Marek's disease in Egypt. Avian Dis 57, 555–561, 2013
16) Hussain AI, Johnson JA, da Silva Freire M, Heneine W. Identification and characterization of avian retroviruses in chicken embryo-derived yellow fever vaccines: investigation of transmission to vaccine recipients. J Virol 77, 1105–1111, 2003
17) Johnson JA, Heneine W. Characterization of endogenous avian leukosis viruses in chicken embryonic fibroblast substrates used in production of measles and mumps vaccines. J Virol 75, 3605–3612, 2001
18) Kenzy SG, Cho BR. Transmission of classical Marek's disease by affected and carrier birds. Avian Dis 13, 211–214, 1969
19) Kim T, Mays J, Fadly A, Silva RF. Artificially inserting a reticuloendotheliosis virus long terminal repeat into a bacterial artificial chromosome clone of Marek's disease virus (MDV) alters expression of nearby MDV genes. Virus Genes 42, 369–376, 2011

20) Liu L, Qu Y, Wang T, Wang G, Wang F, Liu S. Skin involvement in lymphomas caused by Marek's disease virus infection in Silkie chickens. J Vet Diagn Invest, 2014
21) McKinney MD, Moon SJ, Kulesh DA, Larsen T, Schoepp RJ. Detection of viral RNA from paraffin-embedded tissues after prolonged formalin fixation. J Clin Virol 44, 39–42, 2009
22) Moelans CB, Oostenrijk D, Moons MJ, van Diest PJ. Formaldehyde substitute fixatives: effects on nucleic acid preservation. J Clin Pathol 64, 960–967, 2011
23) Murata S, Chang KS, Yamamoto Y, Okada T, Lee SI, Konnai S, Onuma M, Osa Y, Asakawa M, Ohashi K. Detection of the virulent Marek's disease virus genome from feather tips of wild geese in Japan and the Far East region of Russia. Arch Virol 152, 1523–1526, 2007
24) Murata S, Hayashi Y, Kato A, Isezaki M, Takasaki S, Onuma M, Osa Y, Asakawa M, Konnai S, Ohashi K. Surveillance of Marek's disease virus in migratory and sedentary birds in Hokkaido, Japan. Vet J 192, 538–540, 2012
25) Nair V, Fadly A: Leukosis/ Sarcoma group In: Diseases of Poultry, 13th ed. Swayne DE, Glisson JR, McDougald LR, Nolan LK, Suarez DL, Nair V, eds. American Association of Avian Pathologists: Wiley-Blackwell, pp.553–592 2013
26) Naito M, Nakajima K, Iwa N, Ono K, Yoshida I, Konobe T, Ikuta K, Ueda S, Kato S, Hirai K. Demonstration of a Marek's disease virus-specific antigen in tumour lesions of chickens with Marek's disease using monoclonal antibody against a virus phosphorylated protein. Avian Pathol 15, 503–510, 1986
27) Neagari Y, Nagamine T, Nakaya Y, Onuma M, Murata K, Kuwana T. T-cell lymphoma in a wild Okinawa rail (Gallirallus okinawae). J Vet Med Sci 73, 413–417, 2011
28) Payne L, Brown S, Bumstead N, Howes K, Frazier JA, Thouless ME. A novel subgroup of exogenous avian leukosis virus in chickens. J Gen Virol 72, 801–807, 1991
29) Roberts V. British Poultry Standards, 5th ed. Blackwell Publishing Ltd, Malden. 1997.
30) Roy P, Dhillon AS, Lauerman L, Shivaprasad HL. Detection of avian polyomavirus infection by polymerase chain reaction using formalin-fixed, paraffin-embedded tissues. Avian Dis 48, 400–404, 2004
31) Sandelini K, Estola T. Occurrence of different subgroups of avian leukosis virus in Finnish poultry. Avian Pathol 3, 159–168, 1974
32) Schat KA, Nair V. Marek's Disease. In: Diseases of Poultry, 13th ed. Swayne DE, Glisson JR, McDougald LR, Nolan LK, Suarez DL, Nair V, eds. Wiley-Blackwell Publishing, pp.515–552, 2013
33) Silva RF, Fadly AM, Hunt HD. Hypervariability in the envelope genes of subgroup J avian leukosis viruses obtained from different farms in the United States. Virology 272, 106–111, 2000
34) Smith LM, Brown SR, Howes K, McLeod S, Arshad SS, Barron GS, Venugopal K, McKay JC, Payne LN. Development and application of polymerase chain reaction (PCR) tests for the detection of subgroup J avian leukosis virus. Virus Res 54, 87–98, 1998
35) Tewari D, Kim H, Feria W, Russo B, Acland H. Detection of West Nile virus using formalin fixed paraffin embedded tissues in crows and horses: quantification of viral transcripts by real-time RT-PCR. J Clin Virol 30, 320–325, 2004
36) Wakamatsu N, King DJ, Seal BS, Brown CC. Detection of Newcastle disease virus RNA by reverse transcription-polymerase chain reaction using formalin-fixed, paraffin-embedded tissue and comparison with immunohistochemistry and in situ hybridization. J Vet Diagn Invest 19, 396–400, 2007
37) Williams SM, Williams RJ, Gogal Jr RM. Acute Lameness in a Roller Pigeon (Columba livia) with Multicentric Lymphosarcoma. Avian Dis 61, 267–270, 2017
38) Witter RL. Increased virulence of Marek's disease virus field isolates. Avian Dis 41, 149–163, 1997
39) Xu B, Dong W, Yu C, He Z, Lv Y, Sun Y, Feng X, Li N, F. Lee L, Li M. Occurrence of avian leukosis virus subgroup J in commercial layer flocks in China. Avian Pathol 33, 13–17, 2004
40) Zavala G, Cheng S. Detection and characterization of avian leukosis virus in Marek's disease vaccines. Avian Dis 50, 209–215, 2006
41) Zhao P, Dong X, Cui Z. Isolation, identification, and gp85 characterization of a subgroup A avian leukosis virus from a contaminated live Newcastle Disease virus vaccine, first report in China. Poult Sci 93, 2168–2174, 2014