



HOKKAIDO UNIVERSITY

Title	Sudden cardiac death prevention in an Emery-Dreifuss muscular dystrophy patient
Author(s)	Yamazawa, Hirokuni; Takeda, Atsuhito; Izumi, Gaku et al.
Citation	Pediatrics international, 64(1), e15204 https://doi.org/10.1111/ped.15204
Issue Date	2022-05-06
Doc URL	https://hdl.handle.net/2115/89276
Rights	This is the peer reviewed version of the following article:Yamazawa, H., Takeda, A., Izumi, G., Komaki, H. and Nishino, I. (2022), Sudden cardiac death prevention in an Emery-Dreifuss muscular dystrophy patient. Pediatrics International, 64: e15204, which has been published in final form at https://doi.org/10.1111/ped.15204 . This article may be used for non-commercial purposes in accordance with Wiley Terms and Conditions for Use of Self-Archived Versions. This article may not be enhanced, enriched or otherwise transformed into a derivative work, without express permission from Wiley or by statutory rights under applicable legislation. Copyright notices must not be removed, obscured or modified. The article must be linked to Wiley's version of record on Wiley Online Library and any embedding, framing or otherwise making available the article or pages thereof by third parties from platforms, services and websites other than Wiley Online Library must be prohibited.
Type	journal article
File Information	Pediatr Int 64 e15204.pdf



Manuscript category: Clinical Note

Sudden cardiac death prevention in an Emery–Dreifuss muscular dystrophy patient

Running title: ICD implantation in a patient with EDMD

Hirokuni Yamazawa, M.D., Ph.D.^a, Atsuhito Takeda, M.D., Ph.D.^a, Gaku Izumi, M.D., Ph.D.^a,

Hirofumi Komaki, M.D., Ph.D.^b, Ichizo Nishino, M.D., Ph.D.^c

Affiliations:

a Department of Pediatrics, Faculty of Medicine and Graduate School of Medicine, Hokkaido University, Hokkaido, Japan

b Translational Medical Center, National Center of Neurology and Psychiatry, Tokyo, Japan

c Department of Neuromuscular Research, National Institute of Neuroscience, National Center of Neurology and Psychiatry, Tokyo, Japan

Address all correspondence to:

Hirokuni Yamazawa, Department of Pediatrics, Faculty of Medicine and Graduate School of

Medicine, Hokkaido University, North 15 West 7, Kitaku Sapporo, 060-8638 Japan,

Phone: 81 11 706 5954, Fax: 81 11 706 7898.

E-mail address: yamazawa@med.hokudai.ac.jp

ORCID: 0000-0002-9257-5623

Number of text pages: 3

Number of words: 699

Number of reference pages: 1

Number of figures and legends to figures: 1

Disclosure: The authors declare no conflicts of interest.

Keywords: Emery–Dreifuss muscular dystrophy, implantable cardioverter defibrillator, primary prevention, sudden cardiac death

Main text

There are clinical challenges for young patients with Emery–Dreifuss muscular dystrophy (EDMD), mainly involving optimal timing and lead position for implantable cardioverter-defibrillator (ICD) insertion for the primary prevention of sudden cardiac death (SCD).

Our patient was a 17-year-old girl with gait disturbance and ankle joint contracture since age one.

By two years of age, a muscle biopsy performed revealed dystrophic change with mild mononuclear cell infiltration (Fig. 1a)¹. Genetic analysis revealed a c.94_96 del mutation in exon 1 of the lamin A/C gene. Her first cardiac involvement was prolongation of PR interval on electrocardiography, which progressed over time and first-degree atrioventricular block (AVB) was recognized at the age of 11. In addition, late gadolinium enhancement (LGE) on magnetic resonance imaging (MRI), which was not recognized initially, was detected. We attributed this to myocardial damage progression and decided that it was preferable to prepare for not only conduction impairment but also lethal arrhythmias. By the age of 13, couplet (premature ventricular contractions) was recognized. However, there was no consensus on when ICD should be implanted until non-sustained ventricular tachycardia (NSVT) occurred at the age of 15 (Fig. 1b). The combination of NSVT and non-missense mutations indicated ICD insertion according to the conventional risk stratification method but was not applicable to patients under 16 years of age². Therefore, we decided to insert ICD with an expanded interpretation. The patient achieved

maximum growth in height, 155 cm (Fig. 1c), and underwent transvenous insertion of a dual-chamber ICD. Although LGE presence in the right ventricular wall could not be evaluated due to limitations of image quality, most of the right atrium and ventricle had low endocardial voltage during ICD insertion. Thus, ICD lead had to be placed in a relatively high voltage area and could not be placed in the right ventricular apex. The device was programmed with two zones; a ventricular fibrillation zone with the lower detection rate of ≥ 200 bpm and a ventricular tachycardia zone with a rate ≥ 170 bpm. In the ventricular fibrillation zone, anti-tachycardia pacing during charging and subsequent shocks were included. At the age of 17, she developed ventricular fibrillation while talking with a friend at school. She had an atrial sensed–ventricular paced rhythm of 70 bpm due to advanced AVB before that episode. Initially, sporadic premature ventricular contraction occurred, and subsequently ventricular fibrillation lasted for about 27 seconds at a rate of about 230 bpm. 35.5 J shock was then delivered, terminating the episode. The interval from the episode to echocardiography evaluation was short, but echocardiography showed no decline in cardiac function with ejection fraction of 56% (Fig. 1b).

PR interval prolongation was recognized long before NSVT occurred in our patient. The latest risk prediction model for life-threatening ventricular tachyarrhythmias incorporated PR interval as a risk factor³. Applying this model to our patient showed that the risk at the age of 11, when first-degree AVB was recognized, was 14.3% per 5 years, beyond the indication line for ICD insertion,

but this model was also not applicable to those under the age of 16. In addition, it was reported that, in adult patients with PR interval prolongation, LGE was detected in 80% of patients with ventricular arrhythmia and 0% without ventricular arrhythmia⁴. Our patient indicated that presence of LGE with PR interval prolongation may be a risk factor for development of fatal arrhythmias even in children. However, it was reported that right ventricular pacing in patients with LGE presence tended to reduce cardiac function⁵. Therefore, it was necessary to monitor cardiac function transition after ICD insertion in patients with EDMD, who were prone to AVB progression. In addition, ICD insertion in endocardial low-voltage areas, which can cause pacing failure, should be avoided. It is presumed that the area of LGE is low-voltage one as in non-ischemic cardiomyopathy, but if presence of LGE in the right ventricle cannot be identified as in our patient, a voltage mapping study in advance may help determine the optimal pacing site.

Until risk prediction models for children have been established, if NSVT is observed in patients under the age of 16, LGE on MRI concomitant with PR interval prolongation may be an indication for ICD implantation for primary prevention of SCD.

Acknowledgments: This study was supported partly by Intramural Research Grant [grant number 2-5] for Neurological and Psychiatric Disorders of NCNP (National Center of Neurology and Psychiatry).

Disclosure: The authors declare no conflicts of interest.

Ethics approval: This is a clinical note, and our Institutional Review Board confirmed that no ethical approval was required.

Consent to participate: The study participant provided informed consent.

Author contributions: All authors contributed to the study conception and design. Material preparation, data collection, and analysis were performed by HY, GI, HK, and IN. The first draft of the manuscript was written by HY, and all authors commented on previous versions of the manuscript. All authors approved the final manuscript as submitted and agree to be accountable for all aspects of the work.

References

- 1 Komaki H, Hayashi YK, Tsuburaya R, *et al*. Inflammatory changes in infantile-onset LMNA-associated myopathy. *Neuromuscul Disord*. 2011; **21**: 563-8.
- 2 van Rijsingen IA, Arbustini E, Elliott PM, *et al*. Risk factors for malignant ventricular arrhythmias in lamin a/c mutation carriers a European cohort study. *J Am Coll Cardiol*. 2012; **59**: 493-500.
- 3 Wahbi K, Ben Yaou R, Gandjbakhch E, *et al*. Development and Validation of a New Risk Prediction Score for Life-Threatening Ventricular Tachyarrhythmias in Laminopathies. *Circulation*. 2019; **140**: 293-302.
- 4 Hasselberg NE, Edvardsen T, Petri H, *et al*. Risk prediction of ventricular arrhythmias and myocardial function in Lamin A/C mutation positive subjects. *Europace*. 2014; **16**: 563-71.
- 5 Saunderson CED, Paton MF, Brown LAE, *et al*. Detrimental Immediate- and Medium-Term Clinical Effects of Right Ventricular Pacing in Patients With Myocardial Fibrosis. *Circ Cardiovasc Imaging*. 2021; **14**: e012256.

Figure Legends

Fig 1a

Mild inflammatory cellular infiltration observed with hematoxylin and eosin staining.

Fig 1b

Timeline of events leading to appropriate discharge of the cardioverter-defibrillator

Abbreviations: ECG, electrocardiogram; EF, ejection fraction; ICD, implantable cardioverter-defibrillator; LGE-MRI, late gadolinium enhancement-magnetic resonance imaging; UCG, Ultrasonic echocardiography

Fig 1c

Growth curve showed that the patient achieved almost maximum growth in height at 14 years of age.

Fig. 1a

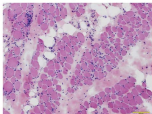

Fig. 1c

Fig. 1b

