Title	Genital organ-associated lymphoid tissues arranged in a ring in the mucosa of cow vaginal vestibules
Author(s)	Chuluunbaatar, Tsolmon; Ichii, Osamu; Masum, Md Abdul et al.
Citation	Research in veterinary science, 145, 147-158 <a href="https://doi.org/10.1016/j.rvsc.2022.02.011">https://doi.org/10.1016/j.rvsc.2022.02.011</a>
Issue Date	2022-07
Doc URL	<a href="https://hdl.handle.net/2115/90205">https://hdl.handle.net/2115/90205</a>
Rights	© 2022. This manuscript version is made available under the CC-BY-NC-ND 4.0 license <a href="https://creativecommons.org/licenses/by-nc-nd/4.0/">https://creativecommons.org/licenses/by-nc-nd/4.0/</a>
Rights(URL)	<a href="https://creativecommons.org/licenses/by-nc-nd/4.0/">https://creativecommons.org/licenses/by-nc-nd/4.0/</a>
Type	journal article
File Information	Supplementary file.pdf, Supplementary material



## Cow reproductive organ



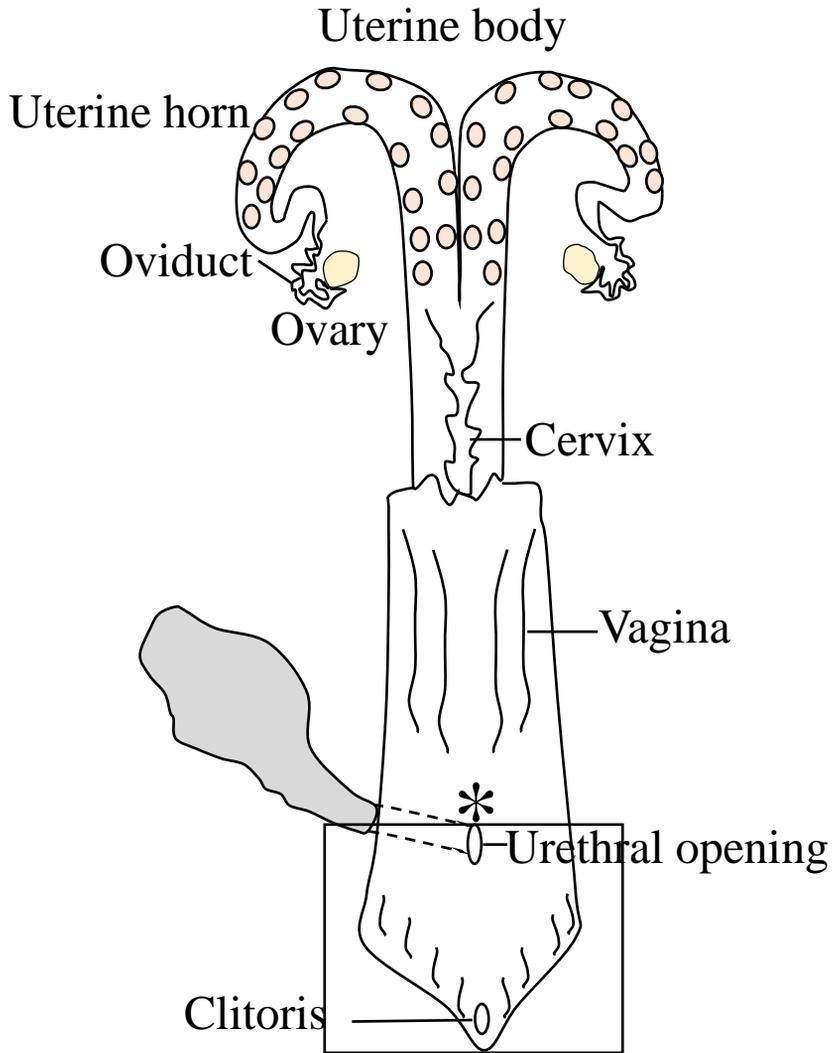

### **Additional file 1. Illustration of reproductive organs in a cow.**

Vagina and vaginal vestibule (VV) are cut open. The square indicates VV, and external part of genital organ area, examined in this study.