HOKKAIDO UNIVERSITY

Title	Iatrogenic third-degree burn caused by off-label use of an infrared radiant heat lamp in a patient with accidental hypothermia
Author(s)	Ishikawa, Kosuke; Maeda, Taku; Hayashi, Toshihiko et al.
Citation	Burns Open, 5(1), 21-24 https://doi.org/10.1016/j.burnso.2020.09.001
Issue Date	2020-12-06
Doc URL	https://hdl.handle.net/2115/92867
Rights(URL)	https://creativecommons.org/licenses/by-nc-nd/4.0/
Type	journal article
File Information	1-s2.0-S2468912220300547-main.pdf

Hokkaido University Collection of Scholarly and Academic Papers : HUSCAP

Burns Open 5 (2021) 21–24

Contents lists available at ScienceDirect

Burns Open

journal homepage: www.burnsopen.com

Case Report

Iatrogenic third-degree burn caused by off-label use of an infrared radiant heat lamp in a patient with accidental hypothermia

Kosuke Ishikawa, Taku Maeda, Toshihiko Hayashi, Ryuji Shichinohe, Naoki Murao, Masahiro Hojo, Riri Ito, Masayuki Osawa, Yuhei Yamamoto, Emi Funayama *

Department of Plastic and Reconstructive Surgery, Faculty of Medicine and Graduate School of Medicine, Hokkaido University, Kita 15, Nishi 7, Kita-ku, Sapporo, Hokkaido 060-8638, Japan

ARTICLE INFO

Article history:
Received 15 June 2020
Received in revised form 28 August 2020
Accepted 13 September 2020
Available online 06 December 2020

Keywords:
Burns
Hypothermia
Iatrogenic disease
Rewarming

ABSTRACT

We report a case of third-degree burn involving 5% of the total body surface area caused by off-label use of Hanautherm®, an infrared radiant heat lamp for bed-warming, in a patient with severe accidental hypothermia. This iatrogenic burn required repeated surgical interventions and long-term hospitalization and caused subsequent cosmetic disfigurement and functional disability. To our knowledge, this is the first reported adult case of iatrogenic burn occurring during treatment for hypothermia. Radiant heat lamps should never be used for rewarming of patients with hypothermia without careful observation.

© 2020 The Author(s). Published by Elsevier Ltd. This is an open access article under the CC BY-NC-ND license (http://creativecommons.org/licenses/by-nc-nd/4.0/).

1. Introduction

Accidental hypothermia is defined as an unintended drop in core temperature below 35 °C [1]. Severe hypothermia (<28 °C) has high mortality and is associated with cardiac arrest [2]. Standard treatment strategies for severe hypothermia have not been established. Here we report a case of iatrogenic burn from the use of a radiant heat lamp for the treatment of hypothermia in order to highlight the potential risk.

2. Case report

A 74-year-old man was found lying unconscious on the floor in his house at 6p.m. in March on a day when the high and low temperatures were 2 °C and 0 °C, respectively. He was transported by ambulance to the emergency department of our hospital. On arrival, his temperature was 27.3 °C, heart rate was 46 beats/min, and blood pressure was 73/26 mmHg. He was rewarmed by intravenous administration of warmed fluids, half-body immersion in warm water, and use of an infrared radiant heat lamp (Hanautherm®; Heraeus MED GmbH, Hanau, Germany) set more than 1 m above the body surface. After the lamp had been used for about 1 h, third-degree burn involving 5% of the total body surface area was seen on the surface of the chest and abdomen, and the use of the lamp was stopped. Within 2 h of arrival at hospital, he had been rewarmed to 34 °C, and computed tomography revealed acute peritonitis secondary to perforated appendicitis. Emergency surgery was then performed for intra-abdominal drainage by general surgeons. He was referred to us the next day (Fig. 1A).

On post-burn day (PBD) 11, we performed debridement of the burn wound eschar including part of the anterior sheath of the rectus abdominis (Fig. 1B, C). On PBD 18, debridement of the necrotic anterior sheath of the rectus abdominis and an abscess on the abdominal wall of the left flank was performed (Fig. 2A). On PBD 53, after debridement of necrotic tissue, a meshed split-thickness skin graft was applied to the wound (Fig. 2B, C), with negative-pressure wound therapy for graft fixation. On PBD 111, we performed local flap and meshed split-thickness skin grafting to cover the exposed left rib and the remaining wound area (Fig. 3A, B). On PBD 180, he was transferred to another hospital for rehabilitation. On PBD 295, he was discharged from the hospital.

At 1 year after the burn incident, a cutaneous fistula was seen on the left hypochondriac region, suggestive of osteomyelitis of the underlying rib with an abdominal hernia seen in the region where the anterior rectus abdominis sheath had been resected (Fig. 3C). By the 3-year follow-up, the cutaneous fistula had healed with conservative treatment provided through home nursing care once a week.

* Corresponding author.
E-mail address: emi-f@bc.iij4u.or.jp (E. Funayama).

https://doi.org/10.1016/j.burnso.2020.09.001
2468-9122/© 2020 The Author(s). Published by Elsevier Ltd.
This is an open access article under the CC BY-NC-ND license (http://creativecommons.org/licenses/by-nc-nd/4.0/).

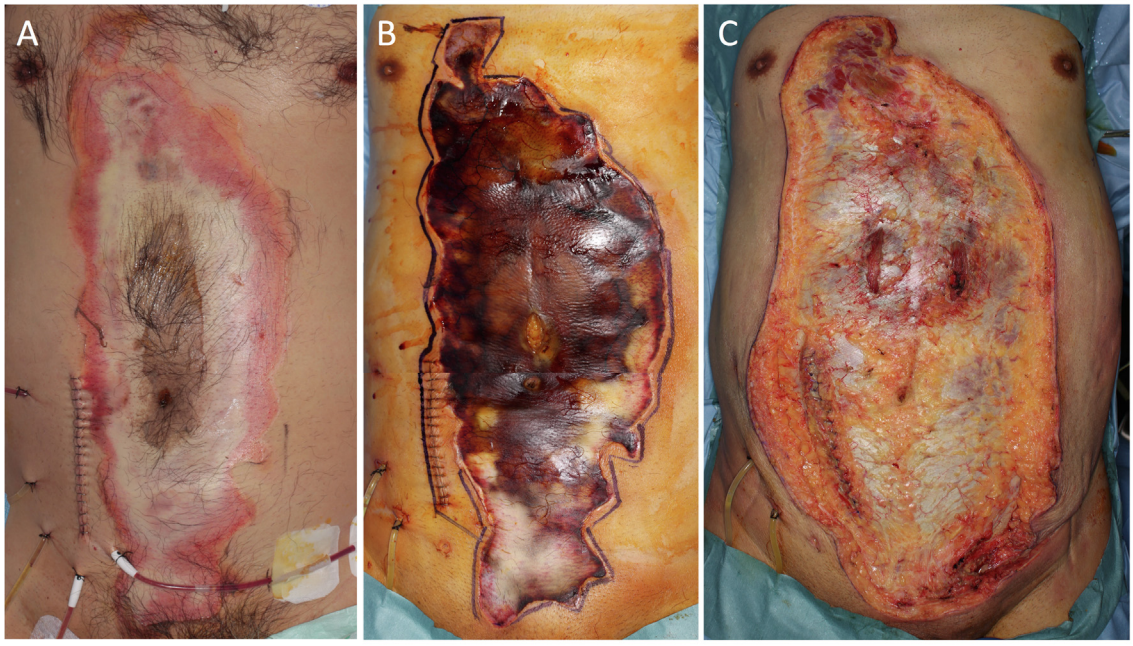


Fig. 1. (A) Third-degree burn on the anterior chest and abdominal wall on post-burn day (PBD) 1. Burn eschar (B) before debridement and (C) after debridement including part of the anterior sheath of the rectus abdominis on PBD 11.

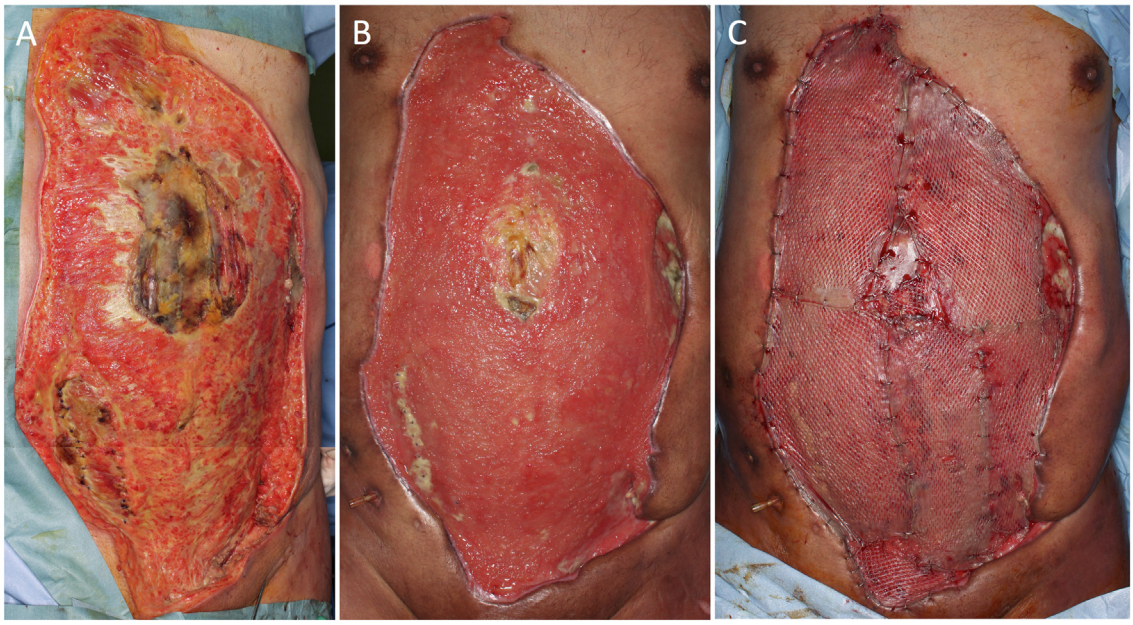


Fig. 2. (A) Necrosis of the remaining anterior sheath of the rectus abdominis and abdominal wall abscess on the left flank on post-burn day (PBD) 18. Wound (B) before debridement and (C) after meshed split-thickness skin grafting on PBD 53.

3. Discussion

Iatrogenic burns have rarely been reported in the literature. Such burns have been attributed to the use of several operative instruments [3,4], a transilluminator [5], a defibrillator [6], an external cardiac pacing device [7], a catheter during MRI [8], a heated dental instrument [9], accidental breakage of an alcohol lamp [10], operating microscopes [11,12], a topical hemostatic agent [13], warm water immersion [14], hot water bottles [15,16], and a radiant warmer for neonates [17,18]. To our knowledge, this is the first reported adult case on iatrogenic burn resulting from treatment for hypothermia and is the most severe case of iatrogenic burn in the literature to date.

Hypothermia can be staged clinically based on vital signs using the Swiss staging model for hypothermia. The proposed core temperature range is 35–32 °C for stage I, 32–28 °C for stage II, 28–24 °C for stage III, and below 24 °C for stage IV [19]. In patients with mild hypothermia (stage I), passive external rewarming with provision of basic or advanced life support is indicated, including provision of a warm environment, warm clothing, and warm sweet

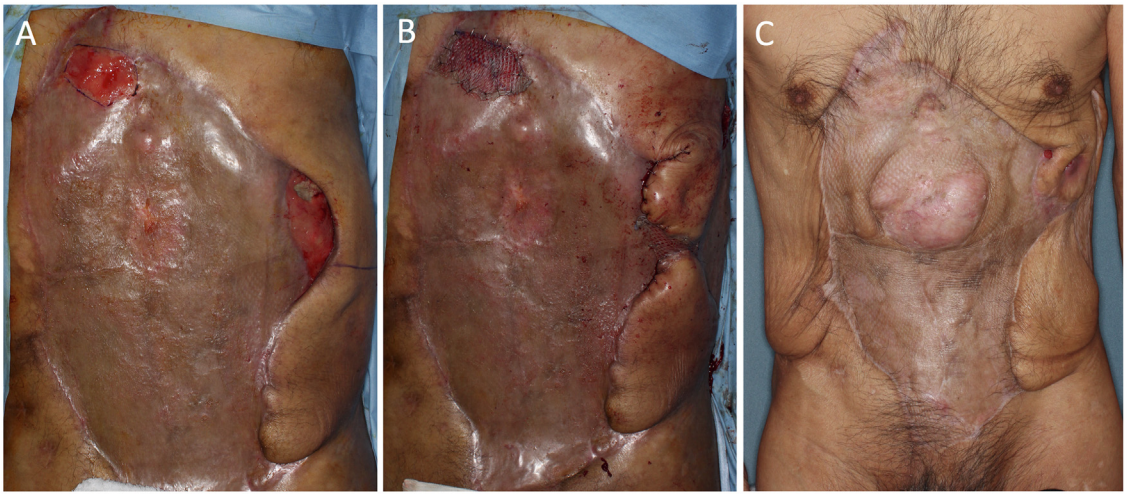


Fig. 3. Wound with (A) the exposed left rib and (B) after local flap and meshed split-thickness skin graft on post-burn day (PBD) 111. (C) Cutaneous fistula in the left hypochondriac region and abdominal hernia in the region where the anterior rectus abdominis sheath was resected on PBD 355.

drinks; and, if possible, active movement. In patients with moderate to severe hypothermia (stage II or III) and stable circulation, active external and minimally invasive rewarming is indicated, including provision of a warm environment; use of chemical, electrical, or forced-air warming packs or blankets; and administration of warm parenteral fluids. Patients with severe hypothermia (stage III or IV) and cardiac instability require rewarming with extracorporeal membrane oxygenation or cardiopulmonary bypass [2].

However, rewarming methods for patients with severe hypothermia remain controversial. Active external rewarming involves the direct exposure of the patient's skin to an exogenous heat source, which has the potential for thermal injury [1]. Forced-air rewarming blankets (Bair Hugger™) have been shown to be effective for the treatment of accidental hypothermia without causing thermal injury [20–22] and for maintenance of core temperature during surgery [23]. Whole-body immersion in hot water, which causes massive vasodilatation and hypotension, is contraindicated as a rewarming method in hypothermic patients [24].

The use of radiant heat lamps had been recommended for active external rewarming since the 1990s [1,25,26], though it has not been advocated for the treatment of severe hypothermia [2,24]. The use of radiant heat lamps for the care of sick neonates has become widespread, but the potential risk of iatrogenic burns has been reported [17,18]. Radiant energy causes thermal injury when the skin temperature exceeds 44 °C [27]. Factors increasing the risk of thermal injuries by radiant heat lamps are poor blood circulation, dark skin color, high room temperature, and lack of air movement [27].

The Hanautherm® bed-warming unit is designed for postoperative use and is contraindicated for use in warming humans according to the instruction manual. However, the off-label use of Hanautherm® to warm the body surface was reported to show efficacy for the prevention of hypothermia during skin grafting for patients with severe burn [28]. Our patient had severe hypothermia and acute peritonitis, and off-label use of Hanautherm® resulted in third-degree burn on the anterior abdominal wall. This required repeated surgical interventions and long-term hospitalization and caused subsequent cosmetic disfigurement and functional disability. Our case suggests that radiant heat lamps should never be used for rewarming in patients with hypothermia without careful observation.

Funding

This research did not receive any specific grant from funding agencies in the public, commercial, or not-for-profit sectors.

Consent statement

The authors confirm that consent for publication was obtained from the patient.

Declaration of Competing Interest

The authors declare that they have no known competing financial interests or personal relationships that could have appeared to influence the work reported in this paper.

References

[1] Danzl DF, Pozos RS. Accidental hypothermia. N Engl J Med 1994;331 (26):1756–60. https://doi.org/10.1056/NEJM199412293312607.
[2] Brown DJA, Brugger H, Boyd J, Paal P. Accidental hypothermia. N Engl J Med 2012;367(20):1930–8. https://doi.org/10.1056/NEJMra1114208.
[3] Pearlman CK. Reconstruction following iatrogenic burn of the penis. J Pediatr Surg 1976;11(1):121–2. https://doi.org/10.1016/0022-3468(76)90190-1.
[4] Veljkovic A, Le Vu, Escudero M, Salat P, Wing K, Penner M, Younger A. Successful fifth metatarsal bulk autograft reconstruction of thermal necrosis post intramedullary fixation. Knee Surg Sports Traumatol Arthrosc 2020;28 (5):1595–9. https://doi.org/10.1007/s00167-018-4903-9.
[5] McArtor RD, Saunders BS. Iatrogenic second-degree burn caused by a transilluminator. Pediatrics 1979;63(3):422–4.
[6] Reisin L, Baruchin AM. Iatrogenic defibrillator burns. Burns 1990;16(2):128. https://doi.org/10.1016/0305-4179(90)90171-R.
[7] Chipp E, Duncan H, Papini R. Management of iatrogenic full thickness electrical burn in a preterm neonate using W-plasty technique combined with a median sternotomy incision. annals 2012;94(8):e1–3. https://doi.org/10.1308/003588412X13373405387212.
[8] Masaki F, Shuhei Y, Riko K, Yohjiro M. Iatrogenic second-degree burn caused by a catheter encased tubular braid of stainless steel during MRI. Burns 2007;33 (8):1077–9. https://doi.org/10.1016/j.burns.2007.04.004.
[9] Nahlieli O, Shapira Y, Yoffe B, Baruchin AM. An unusual iatrogenic burn from a heated dental instrument. Burns 2000;26(7):676–8. https://doi.org/10.1016/S0305-4179(00)00036-X.

[10] Ho WS, Ying SY. Iatrogenic burn caused by an alcohol lamp. Burns 2000;26 (8):757–9. https://doi.org/10.1016/S0305-4179(00)00043-7.
[11] Choudhry IK, Kyriakedes J, Foad MB. Iatrogenic burn caused by an operating microscope: case report. J Hand Surgery 2013;38(3):545–7. https://doi.org/10.1016/j.jhsa.2012.11.027.
[12] Lopez J, Soni A, Calva D, Susarla SM, Jallo GI, Redett R. Iatrogenic surgical microscope skin burns: a systematic review of the literature and case report. Burns 2016;42(4):e74–80. https://doi.org/10.1016/j.burns.2015.08.014.
[13] Khan MAA, Jose R, Taylor C, Malick H, Jaffe W. An iatrogenic burn from the use of a topical haemostatic agent. Emergency Med J 2010;27(12):950–1. https://doi.org/10.1136/emj.2010.093914.
[14] Mirowski GW, Frieden IJ, Miller C. Iatrogenic scald burn: a consequence of institutional infection control measures. Pediatrics 1996;98(5):963–5.
[15] Zhang Y, Zeng Y, Xin G, Zou L. Iatrogenic burn: a retrospective study of 5 years. J Burn Care Res 2009;30(6):1051. https://doi.org/10.1097/BCR.0b013e3181bfb8f7.
[16] Abboud L, Ghanimeh G. Thermal burn in a 30-minute-old newborn: report on the youngest patient with iatrogenic burn injury. Ann Burns Fire Disasters 2017;30(1):62–4.
[17] Fleischman AR. Another potential hazard of radiant warmers. J Pediatrics 1977;91(6):984. https://doi.org/10.1016/S0022-3476(77)80911-6.
[18] Simonsen K, Græm N, Rothman LP, Degn H. Iatrogenic radiant heat burns in severely asphyxic newborns. Acta Paediatr 1995;84(12):1438–40. https://doi.org/10.1111/j.1651-2227.1995.tb13586.x.
[19] Durrer B, Brugger H, Syme D. The medical on-site treatment of hypothermia: ICAR-MEDCOM recommendation. High Altitude Med Biol 2003;4(1):99–103. https://doi.org/10.1089/152702903321489031.
[20] Steele MT, Nelson MJ, Sessler DI, Fraker L, Bunney B, Watson WA, Robinson WA. Forced air speeds rewarming in accidental hypothermia. Ann Emerg Med 1996;27(4):479–84. https://doi.org/10.1016/S0196-0644(96)70237-8.
[21] Kornberger E, Schwarz B, Lindner KH, Mair P. Forced air surface rewarming in patients with severe accidental hypothermia. Resuscitation 1999;41 (2):105–11. https://doi.org/10.1016/S0300-9572(99)00069-6.
[22] Sequeira HR, Mohamed HE, Hakimi N, Wakefield DB, Fine J. A guideline-based policy to decrease intensive care unit admission rates for accidental hypothermia. J Intensive Care Med 2020;35(1):91–4. https://doi.org/10.1177/0885066617731337.
[23] Borms SE, Engelen SLE, Himpe DGA, Suy MRR, Theunissen WJH. Bair hugger forced-air warming maintains normothermia more effectively than thermolite insulation. J Clin Anesth 1994;6(4):303–7. https://doi.org/10.1016/0952-8180(94)90077-9.
[24] Davis P, Byers M. Accidental hypothermia. J R Army Med Corps 2005;151 (4):223–33. https://doi.org/10.1136/jramc-151-04-03.
[25] Corneli HM. Accidental hypothermia. J Pediatrics 1992;120(5):671–9. https://doi.org/10.1016/S0022-3476(05)80226-4.
[26] Weinberg AD. Hypothermia. Ann Emerg Med 1993;22(2):370–7. https://doi.org/10.1016/S0196-0644(05)80467-6.
[27] Fraser R. Radiant heat burns and operating theatre lamps: a study of the heat required to cause tissue necrosis. Med J Aust 1967;1(24):1199–202. https://doi.org/10.5694/j.1326-5377.1967.tb20368.x.
[28] Omori Y, Fujimoto M, Oka T, Matsuoka T, Yokota J. [The efficacy of an infrared radiant warmer (Hanautherm) in the prevention of hypothermia during skin grafting for burned patients]. Nessho (Japanese Journal of Burn Injuries) 2001;27(5):278-83. (Japanese)